DRESS syndrome and acute tubulointerstitial nephritis after treatment with vancomycin and betalactams. Case report and literature review Nefrologia 2012;32(5):685-7

doi:10.3265/Nefrologia.pre2012.Jun.11455

To the Editor:

Drug hypersensitivity syndrome or DRESS syndrome is a rare but potentially severe condition characterised by ailing skin, eosinophilia and systemic involvement.

We present the case of a 74-year-old female, with a medical history of hypertension, atrial fibrillation, right eye glaucoma and basal cell carcinoma of the nose removed. The patient is admitted in the Cardiology department two months prior to moving to our department for the study of syncope. During the hospital stay, the patient reports intense cervical pain accompanied by fever and, in the clinical analysis, elevated acute phase reactants. Magnetic resonance imaging of the cervical spine is carried out. Phlegmons are observed at the inter-vertebral disk C5-C6 with a collection at that level and cervical spondylodiscitis is diagnosed. In the blood cultures we find growing Staphylococcus epidermidis resistant to methicillin. Treatment with intravenous vancomycin and cefepime antibiotics is started. Transoesophageal echocardiography is performed, ruling out the presence of endocarditis and embolic aetiology of spondylodiscitis. Patient evolution is favourable during the first few weeks. Suddenly, towards the end of treatment a erythematous pruritic rash emerges with a 38 °C fever and a decrease in diuresis until the patient experiences anuria and is moved to our department. Upon her arrival, the patient is conscious, haemodynamically stable and afebrile. She presents generalised maculopapular morbilliform rash as well as data suggestive of fluid

overload with bibasilar crackles and lower extremity oedema.

On the clinical analysis leukocytosis is observed with important eosinophilia and acute renal failure with creatinine: 6.1mg/dl, urea: 156mg/dl and vancomycin levels at 36.19µg/ml (normal levels: 5-10µg/ml). Vancomycin is immediately suspended and a catheter is placed the right femoral artery. Haemodialysis session begins. In the immunological study antinuclear antibodies, antineutrophil cytoplasmic antibodies, anti-GBM antibodies and protein electrophoresis were all within the normal range. Sterile blood and urine cultures are collected. Serology is extracted and tested for hepatitis B and C, human immunodeficiency virus, herpes virus, herpes 6, Epstein-Barr virus, Chlamydia and Mycoplasma, all with negative results. Suspecting immunoallergic acute renal failure, corticosteroids treatment is implemented on 3 daily doses of 250mg of methylprednisolone, followed by an intravenous dose of prednisone 1mg/kg. Later on, when the general state of the patient allows it, it is decided to carry out a renal biopsy. The biopsy includes 18 glomeruli, 6 of them with global sclerosis of the glomerular capillary. On the 12 preserved glomeruli, there are no significant intra-capillary lesions. A diffuse moderate tubulointerstitial lesion is detected, with inflammatory infiltrates made up of polymorphs formed by small lymphocytes, plasma cells and abundant eosinophils (Figure 1), and numerous images of tubulitis with lymphocyte infiltrates at the level of the tubular epithelium. On small arteries and small intralobular arteries there were no lesions. All the findings are compatible with the diagnosis of acute tubulointerstitial nephritis with eosinophils suggesting immunoallergic nephritis.

During patient evolution, we implement treatment with clavulanic-amoxicillin due to thrombophlebitis at the peripheral level, a new rash appears, along with increased leukocytosis with intense eosinophilia on the blood test and sudden dyspnea with whee-

zing related to eosinophilic pneumonitis. An internal consultation with the allergy Department takes place; they discourage the use of both vancomycin and beta-lactams. From the pulmonary point of view, we detect symptomatic improvement on the following 48 hours with some care. During evolution, we also found an increase in glutamic oxaloacetic transaminase (GOT), glutamic pyruvic transaminase (GPT) and γ-glutamyl transferase (GGT). The patient is diagnosed with DRESS syndrome affecting her skin, lung, liver and kidney. Corticosteroids therapy remains in place and a progressive improvement in renal function is evident without the need for a new haemodialysis session. The patient remains in the hospital for 15 days. By the time the patient is dismissed, there is evident improvement of the rash and renal failure is receding. Three months after hospitalization the patient presents 1.34 mg/dl of creatinine and proteinuria comes back negative.

The diagnosis of DRESS syndrome is established by the appearance, after being exposed to a drug, of skin eruptions, haematological alterations as eosinophilia or atypical lymphocytosis and systemic involvement in the form of adenopathies, hepatitis, interstitial neumonitis, carditis or interstitial nephritis. The incidence of the syndrome is

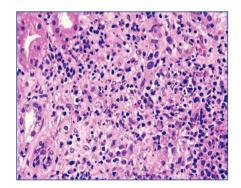

Figure 1. Haematoxylin and Eosin staining

Tubulointerstitial infiltrate is composed of small lymphocytes, plasma cells and eosinophils.

letter to the editor

estimated as 1 out of every 10 000 individuals exposed to the implicated drugs. The drugs more frequently associated with the syndrome are anticonvulsants but there have been cases involving anti-inflammatory drugs, allopurinol and antibiotics.2 The symptoms appear with a latency period that may vary between 1 and 8 weeks after exposure to drugs. As it has been suggested as an action mechanism, the presence of an allergic hyper sensibility reaction, in which medications act directly as antigens or indirectly as haptens.3 We have also found an association between the reactivation of infection by human herpes 6 virus⁴ or Epstein-Barr virus and DRESS syndrome. Treatment includes withdrawal from the suspected medication and corticosteroid treatment.⁵ Mortality varies, depending on the series, between 10% and 30%, and it comes with lung and/or hepatic affectations and sometimes with bacterial ulcer lesions.⁶

To our knowledge, this is the first case of DRESS syndrome by vancomicyn and beta-lactams, with systemic involvement and a renal biopsy confirming the existence of allergic tubulointerstitial nephritis, with good results after corticosteroids treatment. Table 1 displays cases diagnosed with DRESS syndrome due to vancomycin described in the literature.

Conflict of interest

The authors declare that there is no conflict of interest associated with this manuscript.

 Walsh SA, Creamer D. Drug reaction with eosinophilia and systemic symptoms (DRESS): a clinical update and review of current thinking. Clin Exp Dermatol 2011;36(1):6-11.

Table 1. DRESS syndrome as an effect of Vancomycin

Authors	Year	Case Age (years)	Antecedents	Clinical Analysis	Treatment	Evolution	
Schnetzke et al. ⁷	2011	Male	Endocarditis	Fever, eosinophilia,	Withdrawn from drug	Survival	
		30	Strep. dysgalactiae	•	Corticosteroids		
			, , ,	lymphadenopathy			
				and renal complications	5		
O'Meara et al.8	2011	Male	Hip Fracture	Fever, eosinophilia,			
		66	MRSA	skin rash, haematologica	al, Withdrawn from drug	Survival	
				nervous, hepatic and	Corticosteroids		
				renal complications			
Vauthey et al. ⁹	2008	Female	Stump Infection	Fever, eosinophilia,	Withdrawn from drug	Survival	
		60	MRSA	skin rash, and	Corticosteroids		
			hepatic complications				
Tamagawa-	2007	Female	Tympanoplasty	Fever, eosinophilia,	Withdrawn from drug	Survival	
Mineoka et al. ¹⁰		52	MRSA	skin rash,	Corticosteroids		
			lymphadenopathy, and hepatic				
		complications					
Kwon et al. ¹¹	2006	Male	Osteomyelitis	Fever, eosinophilia,	Withdrawn from drug	Survival	
		50	sterile	skin rash,	Corticosteroids		
			pulmonary, hepatic and				
			renal complications				
Yazganoglu et al. ¹²	2005	Female	Bacteraemia	Fever, eosinophilia,	Withdrawn from drug	Survival	
		56	MRSA	skin rash,	Corticosteroids		
		hepatic complications					
Zuliani et al. ¹³	2005	Female	Endocarditis	Fever, eosinophilia,	Withdrawn from drug	Survival	
		45	Staph. spp	skin rash,	Corticosteroids		
				hepatic and	Cyclosporine		
				renal complications			

MRSA: Methicillin resistant Staphylococcus aureus.

- Tas S, Simonart T. Management of drug rash with eosinophilia and systemic symptoms (DRESS syndrome): an update. Dermatology 2003;206:353-6.
- Arellano F, Sacristán JA. Allopurinol hypersensitivity syndrome: a review. Ann Pharmacother 1993;27:337-43.
- Descamps V, Valance A, Edlinger C, Fillet AM, Grossin M, Lebrun-Vignes B, et al. Association of human herpesvirus 6 infection with drug reaction with eosinophilia and systemic symptoms. Arch Dermatol 2001;137(3):301-4.
- Chopra S, Levell NJ, Cowley G, Gilkes JJ. Systemic corticosteroids in the phenytoin hypersensitivity syndrome. Br J Dermatol 1996;134(6):1109-12.
- Michel F, Navellou JC, Ferraud D, Toussirot E, Wendling D. DRESS syndrome in a patient on sulfasalazine for rheumatoid arthritis. Joint Bone Spine 2005;72:82-85.
- Schnetzke U, Bossert T, Scholl S, Freesmeyer M, Hochhaus A, La Rosée P. Drug-induced lymphadenopathy with eosinophilia and renal failure mimicking lymphoma disease: dramatic onset of DRESS syndrome associated with antibiotic treatment. Ann Hematol 2011;90(11):1353-5.
- 8. O'Meara P, Borici-Mazi R, Morton AR, Ellis AK. DRESS with delayed onset acute interstitial nephritis and profound refractory eosinophilia secondary to Vancomycin. Allergy Asthma Clin Immunol 2011;7:16.
- Vauthey L, Uçkay I, Abrassart S, Bernard L, Assal M, Ferry T, et al. Vancomycin-induced DRESS syndrome in a female patient. Pharmacology 2008;82(2):138-41.
- Tamagawa-Mineoka R, Katoh N, Nara T, Nishimura Y, Yamamoto S, Kishimoto S. DRESS syndrome caused by teicoplanin and vancomycin, associated with reactivation of human herpesvirus-6. Int J Dermatol 2007;46(6):654-5.
- Kwon HS, Chang YS, Jeong YY, Lee SM, Song WJ, Kim HB, et al. A case of hypersensitivity syndrome to both vancomycin and teicoplanin. J Korean Med Sci 2006;21:1108-10.
- Yazganoglu KD, Özkaya E, Ergin-Özcan P, Çakar N. Vancomycin-induced drug hypersensitivity syndrome. J Eur Acad Dermatol Venereol 2005;19:638-59.
- Zuliani E, Zwahlen H, Gilliet F, Marone C.
 Vancomycin-induced hypersensitivity reaction with acute renal failure: resolution

following cyclosporine treatment. Clin Nephrol 2005;64(2):155-8.

Olga Costero-Fernández¹,
Cristina Vega-Cabrera¹, Teresa Olea-Tejero¹,
Laura Yébenes², M. Luz Picazo²,
Rafael Selgas-Gutiérrez¹
¹ Servicio de Nefrología.
Hospital Universitario La Paz. Madrid. (Spain)
² Servicio de Anatomía Patológica.
Hospital Universitario La Paz. Madrid. (Spain).
Correspondence: Raquel Díaz Mancebo
Servicio de Nefrología.
Hospital Universitario La Paz.
Paseo de la Castellana 261.
28046 Madrid. (Spain).

Raquel Díaz-Mancebo1,

Endovascular rescue of a prosthetic arteriovenous fistula with multiple pseudoaneurysms in a patient with no other vascular access options

rdiazm.hulp@salud.madrid.org

Nefrologia 2012;32(5):687-9

doi:10.3265/Nefrologia.pre2012.Jul.11624

To the Editor:

The formation of pseudoaneurysms in prosthetic vascular accesses is a common event that is associated with fatigue of the prosthetic material secondary to repeated punctures and stenosis-occlusive damage in the venous drainage.¹

Treatment is indicated when the pseudoaneurysm undergoes rapid growth, exceeds 2 times the diameter of the prosthesis, produces pain or a threat to cutaneous viability, or in cases of rupture.¹

Traditionally, the treatment of this complication has been surgical; however, in recent years, several working groups have incorporated endovascular treatment using the placement of covered stents to exclude this type of lesion.^{2,3} Thrombin is not widely used as an embolising agent

during the treatment of these lesions, with only a few reports of cases in which this type of treatment has been associated with a stent graft.^{4,5}

CASE REPORT

Here we present the case of a 46-year-old patient with chronic renal failure, on trimestral haemodialysis for 23 years secondary to obstructive uropathy, with a left femoral loop (21 months of use) with occluded iliac venous drainage that produced oedema in the leg and three pseudoaneurysms in the therapeutic range. One of these was actively bleeding. The three pseudoaneurysms and occlusion of the left primitive iliac vein were treated using endovascular methods under local anaesthesia. The actively bleeding pseudoaneurysm was excluded with a covered stent, and the other two were percutaneously embolised using balloonassisted thrombin injections in order to avoid thrombosis in the prosthesis. The iliac venous axis was recanalised and treated with angioplasty balloons; in the final angiographic controls, we observed no pseudoaneurysms, with patency of the prosthesis, iliac venous drainage, no signs of collateral circulation, and without having produced any complications.

DISCUSSION

Deterioration of the prosthetic material secondary to repeated punctures and stenosis-occlusive lesions in drainage veins represents one of the most common causes of pseudoaneurysms. In our case, the prosthetic material was worn down, in addition to a stenosis/occlusive lesion of the venous drainage and bleeding of one of the pseudoaneurysms, with oedema in the leg.

Traditionally, pseudoaneurysms were treated with open surgery; this procedure consisted of replacing the damaged segment of the graft, and if this were impossible, the vascular access was abandoned and another was created. Our patient had exhausted all