

REFERENCES

1. Rabkin R, Ryan MP, Duckworth WC. The renal metabolism of insulin. *Diabetologia*. 1984;27:351–7.
2. Eidemak I, Feldt-Rasmussen B, Kanstrup IL, Nielsen SL, Schmitz O, Strandgaard S. Insulin resistance and hyperinsulinaemia in mild to moderate progressive chronic renal failure and its association with aerobic work capacity. *Diabetologia*. 1995;38:565–72.
3. Haer AJ. Management of hyperinsulinemia with diazoxide in an elderly hemodialysis patient. *Nephron*. 2001;89:337–9.
4. Nadkarni M, Berns J, Rudnick M, Cohen RM. Hypoglycemia with hyperinsulinemia in a chronic hemodialysis patient. *Nephron*. 1992;60:100–3.
5. Nikalji R, Bargman JM. Severe hypoglycemia with endogenous hyperinsulinemia in a nondiabetic hemodialysis patient following parathyroidectomy. *Nephrol Dial Transpl*. 2011;26:2050–3.
6. Moreno-Moreno P, Alhambra-Expósito MR, Herrera-Martínez AD, Palomares-Ortega R, Zurera-Tendero L, Espejo Herrero JJ, et al. Arterial calcium stimulation with hepatic venous sampling in the localization diagnosis of endogenous hyperinsulinism. *Int J Endocrinol*. 2016, <http://dx.doi.org/10.1155/2016/4581094>. Article ID 4581094.
7. Hsiao RJ, Mezger MS, O'Connor DT. Chromogranin A in uremia: progressive retention of immunoreactive fragments. *Kidney Int*. 1990;37:955–64.
8. Doherty CC, Buchanan KD, Ardill J, McGeown MG. Elevations of gastrointestinal hormones in chronic renal failure. *Proc Eur Dial Transpl Assoc*. 1978;15:456–65.
9. Stehouwer CD, Lems WF, Fischer HR, Hackeng WH, Naafs MA. Aggravation of hypoglycemia in insulinoma by the long-acting somatostatin analogue octreotide (Sandostatin). *Acta Endocrinol*. 1989;121:34–40.
10. Pruitt AW, Faraj BA, Daytin PG. Metabolism of diazoxide in man and experimental animals. *J Pharmacol Exp Ther*. 1974;188:248–56.

Maria Dolores Arenas Jiménez^{a,*}, Pino Navarro Tellez^b

^a Servicio de Nefrología, Vithas Hospital Perpetuo Internacional, Alicante, Spain

^b Servicio de Endocrinología, Hospital Virgen de los Lirios, Alcoy, Alicante, Spain

*Corresponding author.

E-mail address: lola@olemiswebs.net (M.D. Arenas Jiménez).

2013-2514/© 2017 Sociedad Española de Nefrología. Published by Elsevier España, S.L.U. This is an open access article under the CC BY-NC-ND license (<http://creativecommons.org/licenses/by-nc-nd/4.0/>). <https://doi.org/10.1016/j.nefro.2017.10.005>

Bile cast nephropathy associated with severe liver dysfunction caused by anabolic steroids[☆]

Nefropatía por cilindros biliares asociada a disfunción hepática severa causada por esteroides anabolizantes

Dear Editor,

Acute kidney injury (AKI) is a common and significant complication in patients with liver failure (LF).¹ AKI related to increased bilirubin levels has been well known since the beginning of the 20th century. This condition has received different names: cholestatic nephropathy, jaundice-related nephropathy, bile cast nephropathy and bile nephropathy.^{1–4}

We present an unusual case of AKI due to severe hyperbilirubinaemia caused by anabolic steroids (AS) used for bodybuilding. This is a 40-year-old man, with no previous medical history of interest, who came to the clinics for symptoms of jaundice, hypocholia, choluria, itching and asthenia. The patient presented with no substance abuse and reported that he had been taking Animal-Pak[®] and EA Havoc[®] vitamin supplements the previous month.

On physical examination, the only thing of note was a marked mucocutaneous jaundice. The tests on admission showed bilirubin: 30 mg/dl, GPT: 226 U/l, GOT: 89 U/l and alkaline phosphatase and gamma-GT within normal range. He did not show coagulopathy and renal function was normal. Viral serologies, alpha-1-antitrypsin, ceruloplasmin, copper, antibodies, immunoglobulins and complement were normal, as was the abdominal ultrasound.

His clinical course showed a progressive increase in bilirubin to a peak of 39.9 mg/dl. A liver biopsy was performed, showing areas of periportal hepatitis, canalicular and parenchymal cholestasis and perisinusoidal fibrosis; findings consistent with drug-induced hepatitis. Bilirubin levels gradually improved, reaching a bilirubin concentration of 30 mg/dl at the time of discharge.

DOI of original article:

<http://dx.doi.org/10.1016/j.nefro.2017.03.017>.

[☆] Please cite this article as: Milla Castellanos M, Gutiérrez Martínez E, Sevillano Prieto A, Rodríguez Ramos P, Praga Terente M. Nefropatía por cilindros biliares asociada a disfunción hepática severa causada por esteroides anabolizantes. *Nefrología*. 2018;38:221–223.

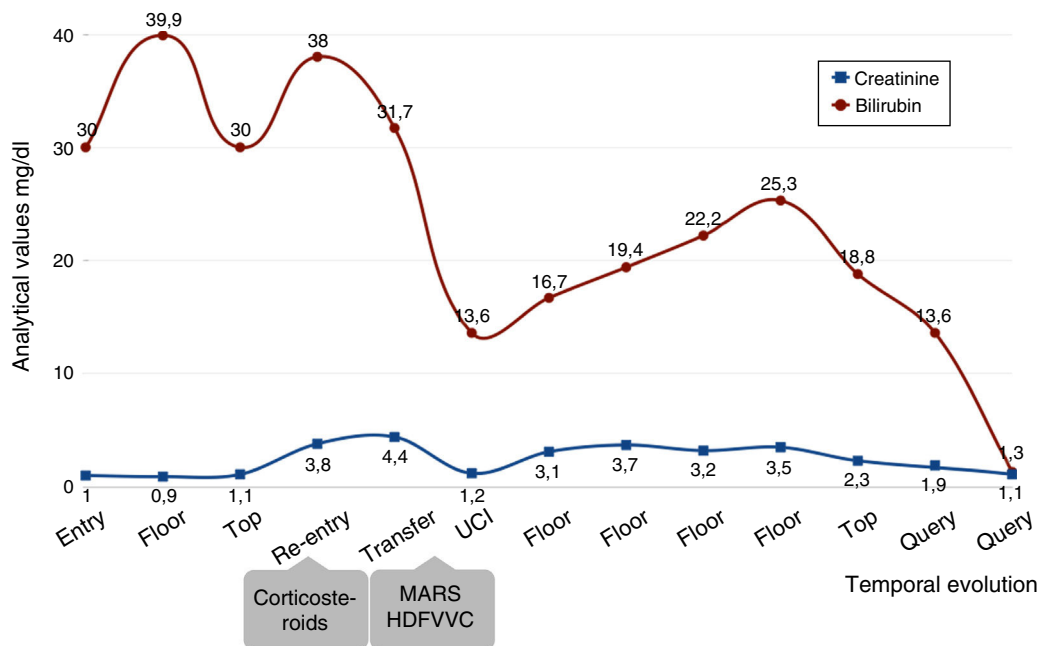

Fig. 1 – Analytical evolution of bilirubin and creatinine.

A week after being discharged the patient was admitted for AKI with serum creatinine (SCr) of 4.5 mg/dl and bilirubin levels, which had increased, to 38 mg/dl (Fig. 1). In light of these findings, treatment started with fluid replacement therapy, ursodeoxycholic acid, cholestyramine resin and corticosteroids (1 mg/kg), the bilirubin levels decreased to 30 mg/dl, but with AKI persisted, so haemodialysis was started followed by Molecular Adsorbents Recirculation System (MARS) therapy and continuous venovenous haemodiafiltration (CVVHD).

A complete renal evaluation was performed showing only the presence of abundant bilirubin casts in the sediment (Fig. 2). Subsequently, bilirubin levels gradually improved to 18.8 mg/dl in parallel with the treatment, and corticosteroids were gradually decreased and MARS and CVVHD were withdrawn. Kidney function improved to a SCr of 2.4 mg/dl at the time of discharge, so it was decided not to perform a renal biopsy. Four months after the onset of symptoms, the patient reached a SCr of 1.1 mg/dl with a bilirubin level of 1.3 mg/dl, with steroids being suspended two months after their introduction.

AS are synthetic derivatives of testosterone and can cause liver toxicity (cholestasis, nodular regenerative hyperplasia, neoplasms, etc.) as they alter the canalicular excretion of conjugated bilirubin and its sinusoidal uptake, causing it to accumulate.^{2,5} The patient had been taking Havoc[®], which contains methylepitostanol, a pro-hormone that is metabolised to produce the compound desoxymethyltestosterone. This compound can cause liver cholestasis, which is one of the reasons its sale has been banned.⁶

From a renal perspective, proteinuria associated with focal segmental glomerulosclerosis and AKI has been reported.^{2,5} Robles-Díaz et al. reported a series of 25 patients with hepatotoxicity due to AS, 31% of which developed AKI with full recovery of kidney function after the liver damage had been resolved without the need for renal biopsy.⁷

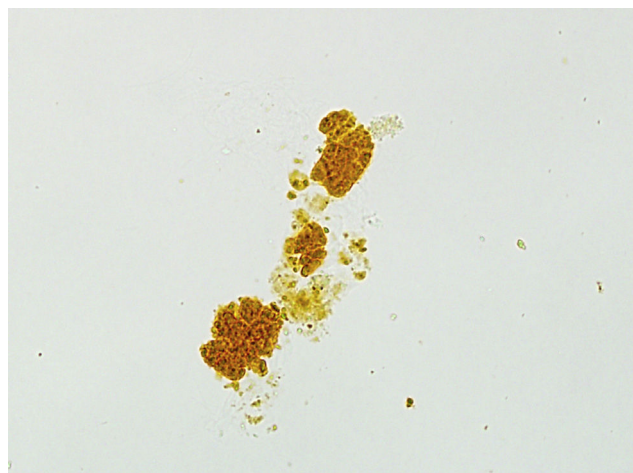

Fig. 2 – Urine sediment in which a bilirubin cast can be seen using an optical microscope (x40).

Bilirubin increases in the sinusoid in LF which can cause direct tubular damage, and therefore AKI. It is known that the risk of tubular injury increases when the bilirubin levels are higher than 20 mg/dl.^{1,2,5,8,9} Bilirubin is transported in the proximal tubule; when it is saturated it leads to the formation of casts which cause tubular damage, either from the direct toxicity of the bilirubin or from the intratubular obstruction of the casts.^{1,8} The mechanisms responsible for the tubular damage are the uncoupling of the mitochondrial phosphorylation, thereby decreasing ATPase activity, oxidative damage of the tubular cell membrane, and the inhibition of $\text{Na}^+ - \text{H}^+$, $\text{Na}^+ - \text{Cl}^-$ and $\text{Na}^+ - \text{K}^+$ ^{2,10} pumps.

Diagnosis requires clinical suspicion and a urinary sediment test needs to be carried out, which typically shows bilirubin casts and epithelial cells containing bilirubin.⁹ Tubules full of degenerated epithelial cells and bile pigment

casts together with dilation of the lumen and cytoplasmic vacuolisation with glomerular integrity are usually found in the kidney biopsy.^{3,4} In the electron microscope study it is typical to find dilated mitochondrial cristae and an accumulation of bile acids within the lysosomes.⁸

Treatment is not specific and is fundamentally supportive. Renal replacement therapy has no specific role except for the treatment of AKI, while plasmapheresis may have a use in reducing pro-inflammatory substances.⁹ Other options aimed at reducing inflammatory cytokines and bilirubin are MARS, *Coupled Plasma Filtration Adsorption* (CPFA) and plasma filtration adsorption dialysis. Steroids, cholestyramine, ursodeoxycholic acid and lactulose have demonstrated minimal benefit.⁸ AS can cause these symptoms, so amateur athletes should be informed about their side-effects.

REFERENCES

1. Van Slambrouck CM, Salem F, Meehan SM, Chang A. Bile cast nephropathy is a common pathologic finding for kidney injury associated with severe liver dysfunction. *Kidney Int.* 2013;84:192–7.
2. Alkhunaizi AM, ElTigani MA, Rabah RS, Nasr SH. Acute bile nephropathy secondary to anabolic steroids. *Clin Nephrol.* 2016;85:121–6.
3. Kronen E, Wagner M, Eller K, Rosenkranz AR, Trauner M, Fickert P. Bile acid-induced cholemic nephropathy. *Dig Dis.* 2015;33:367–75.
4. Luciano RL, Castano E, Moeckel G, Perazella MA. Bile acid nephropathy in a bodybuilder abusing an anabolic androgenic steroid. *Am J Kidney Dis.* 2014;64:473–6.
5. Tabatabaee SM, Elahi R, Savaj S. Bile cast nephropathy due to cholestatic jaundice after using stanozolol in 2 amateur bodybuilders. *Iran J Kidney Dis.* 2015;9:331–4.

6. Agencia Española de Protección de la Salud en el Deporte (AEPSAD). Madrid: Agencia Española de Protección de la Salud en el Deporte. c2014. Available from: <http://www.mecd.gob.es/aepsad/dms/microsites/aepsad/informed-sport/alertas/Retirada-del-producto-Havoc/Retirada%20del%20producto%20Havoc.pdf> [accessed 30.10.14].
7. Robles-Diaz M, Gonzalez-Jimenez A, Medina-Caliz I, Stephens C, García-Cortes M, García-Muñoz B, et al. Distinct phenotype of hepatotoxicity associated with illicit use of anabolic androgenic steroids. *Aliment Pharmacol Ther.* 2015;41:116–25.
8. Patel J, Walayat S, Kalva N, Palmer-Hill S, Dhillon S. Bile cast nephropathy: a case report and review of the literature. *World J Gastroenterol.* 2016;22:6328–34.
9. Jain K, Gupta A, Singh HK, Nickleit V, Kshirsagar AV. Bile cast nephropathy. *Kidney Int.* 2015;87:484.
10. Sequeira A, Gu X. Bile cast nephropathy: an often forgotten diagnosis. *Hemodial Int.* 2015;19:132–5.

Mónica Milla Castellanos*, Eduardo Gutiérrez Martínez, Ángel Sevillano Prieto, Paola Rodríguez Ramos, Manuel Praga Terente

Servicio de Nefrología, Hospital Universitario 12 de Octubre, Madrid, Spain

*Corresponding author.

E-mail address: monica.milla15@gmail.com (M. Milla Castellanos).

2013-2514/© 2017 Sociedad Española de Nefrología. Published by Elsevier España, S.L.U. This is an open access article under the CC BY-NC-ND license (<http://creativecommons.org/licenses/by-nc-nd/4.0/>). <https://doi.org/10.1016/j.nefro.2018.01.004>

Unnoticed iron overload leading to irreversible pancreatic damage[☆]

Sobrecarga férrica inadvertida hasta daño pancreático irreversible

Dear Director,

Hemochromatosis in patients with renal failure is a diagnostic challenge since there is no correlation between serum markers (ferritin, transferrin saturation [ST]) and iron deposits in this population.

Inherited hemochromatosis is a genetic disease with abnormalities in the proteins responsible for the transport of iron, resulting in iron deposition in different organs.¹ The most frequent cause of hereditary hemochromatosis is the C282Y mutation of the HFE gene. Homozygous H63D or the

heterozygosis (one copy of the HFE gene mutated with C282Y and the other copy with H63D) can also produce hemochromatosis.²

The frequency of carriers of these mutations in Europe goes from 1 to 31%, and only 0.3% of the population is homozygous for C282Y, which is the genotype with highest risk.^{3,4} Penetrance is variable, with a clinical expression manifested in up to 44% of women and in 50% of men homozygous for HFE mutations.⁵

Usually the diagnosis is suspected by elevation of ferritin and ST, and by quantification of iron in the liver using nuclear

DOI of original article:

<http://dx.doi.org/10.1016/j.nefro.2017.05.001>.

[☆] Please cite this article as: Santos García A, Cruzado Vega L, Macías Carmona N, Linares Grávalos T, Rodríguez Ferrero M. Sobrecarga férrica inadvertida hasta daño pancreático irreversible. *Nefrología.* 2018;38:223–224.