

Chemical pleurodesis with povidone-iodine for the management of pleuroperitoneal leak in peritoneal dialysis: a case report[☆]

Pleurodesis química con povidona yodada para el manejo de la fuga peritoneo-pleural en diálisis peritoneal: a propósito de un caso

Dear Editor,

The incidence of pleuroperitoneal leak in peritoneal dialysis (PD) is 1.6%, and it occurs in up to 20% of patients who have been using the technique for over a year.^{1,2} The presence of a communication (congenital or acquired) between the peritoneum and the pleura, associated with an increase in intra-abdominal pressure, can lead to a secondary hydrothorax with dyspnoea and ultrafiltration failure. The first line of treatment consists of peritoneal rest, but chemical pleurodesis can be used in cases of recurrence and depending on the patient's need or desire to remain on PD. We present the case of a 77-year-old woman with a history of hypertension, type 2 diabetes mellitus, obesity and chronic kidney disease secondary to diabetic nephropathy, on continuous ambulatory PD (CAPD) programme, with three daily exchanges per day of 2,000 ml each.

One year after starting on PD, the patient had an episode involving problems with peritoneal drainage and right pleural effusion. Cancer and inflammatory or infectious causes were ruled out by diagnostic thoracentesis, but her pleural fluid was found to have high glucose levels. A likely pleuroperitoneal leak was diagnosed, which resolved spontaneously with peritoneal rest, and the patient remained on PD.

One month later, the patient consulted once again with similar problems, and chest X-ray showed a right pleural effusion (Fig. 1A). Peritoneal scintigraphy showed uptake of the radiotracer in the right hemithorax (Fig. 2), confirming the suspected pleuroperitoneal communication. Given the high risk of recurrence, the patient was offered the option of being transferred to haemodialysis, but she wanted to continue on the PD programme, elective admission was arranged to stop the leak by chemical pleurodesis.

Once in the hospital, a chest tube was inserted and 60 ml of 10% povidone-iodine diluted in 60 ml of 0.9% saline was administered into the patient's pleural cavity. Twenty-four hours after the procedure, she developed a low-grade fever, pleuritic chest pain, increased leucocyte count (to 40,000/ μ l), neutrophilia (80-90%) and increased C-reactive protein and procalcitonin (to 2.59 ng/ml) in the context of a secondary chemical pleurisy. Consequently, despite the negative results of blood and pleural fluid cultures, the chest tube was removed and the patient was started on treatment with levofloxacin. Over the next few days, the patient began haemodialysis and it was observed a gradual decrease in inflammatory markers and remission of low-grade fever.

Eleven days after the procedure, due to persistence of the right pleural effusion, a second chest tube was inserted, and the same procedure was repeated, as before. This time, the patient did not develop any significant inflammation. However, she did have a self-limiting episode with an atrioventricular junctional rhythm of 50 bpm, without any electrolyte imbalance detected, which remitted spontaneously. She also developed symptoms of pneumatosis intestinalis, which were effectively treated with empirical antibiotic therapy.

Four weeks after admission, having verified resolution of the pleural effusion (Fig. 1B), the chest tube was removed and the patient was discharged from hospital, restarting a CAPD regimen, initially with low volumes per exchange, but later progressing to three exchanges of 2,000 ml in 24 h with glucose and icodextrin. After one year of follow-up, the patient remains on CAPD with no recurrences of the pleuroperitoneal leak, no thyroid dysfunction and no evidence of pleural effusion.

A high success rate has been described with the use of talc as a chemical agent in the pleurodesis of malignant pleural effusion. However, there is growing concern about its safety,³ and there is no robust evidence to recommend its use over other strategies.⁴ Other methods include the use of povidone-iodine, tetracyclines, bleomycin and instillation of autologous blood.⁵

DOI of original article:

<https://doi.org/10.1016/j.nefro.2020.09.003>

[☆] Please cite this article as: Guerra-Torres XE, Rodríguez Doyáguez P, Ovejero Merino E, Chávez Guillen AV, Bouarich H, Moreno Barrio F. Pleurodesis química con povidona yodada para el manejo de la fuga peritoneo-pleural en diálisis peritoneal: a propósito de un caso. *Nefrologia*. 2022;42:213–215.

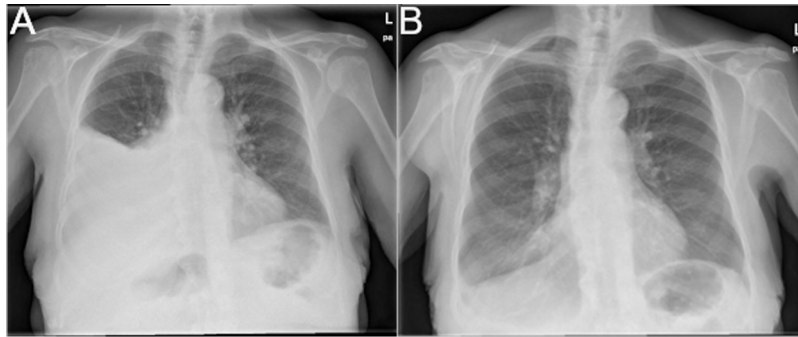

Figure 1 – A) Posterior-anterior chest X-ray showing a right pleural effusion. B) Post-chemical pleurodesis posterior-anterior chest X-ray showing resolution of the pleural effusion.

Figure 2 – Peritoneal scintigraphy with infusion of ^{99m}Tc -DTPA into the pleural fluid. After 18 h in situ (late phase), it shows a pattern of diffuse increased uptake of the radiotracer in the right hemithorax.

Povidone-iodine is a low-cost option, with few side effects and 90% efficacy, which induces a powerful inflammatory response with pleural sclerosis.⁶⁻⁹ However, there is still limited evidence on the management of this complication in PD.⁵ Gulcan et al.¹⁰ are the only authors to report the use of povidone-iodine in PD for chemical pleurodesis in a 67-year-old man, achieving resolution of the hydrothorax three days after the procedure and restarting his CAPD regimen without incident.

In conclusion, pleurodesis with povidone-iodine is a useful technique for the treatment of pleuroperitoneal leak in patients on PD, which limits recurrences and helps patients to continue using PD. In our case, the inflammatory reaction and other adverse effects seen after intrapleural povidone-

iodine instillation were self-limiting. It is possible that this patient's many comorbidities contributed to her developing these complications.

Funding

This study has received no specific funding from public, private or non-profit organisations.

REFERENCES

- Nomoto Y, Suga T, Nakajima K, Sakai H, Osawa G, Ota K, et al. Acute hydrothorax in continuous ambulatory peritoneal dialysis—a collaborative study of 161 centers. *Am J Nephrol*. 1989;9:363–7, <http://dx.doi.org/10.1159/000167997>.
- Abraham G, Shokker A, Blake P, Oreopoulos OG. Massive hydrothorax in patients on peritoneal dialysis: A literature review. *Adv Perit Dial*. 1988 [Accessed 20 August 2020]. Available from: <https://www.advancesinpd.com/adv88/pt3massive88.html/>
- Brant A, Eaton T. Serious complications with talc slurry pleurodesis. *Respirology*. 2001;6:181–5, <http://dx.doi.org/10.1046/j.1440-1843.2001.00327.x>.
- Clive AO, Jones HE, Bhatnagar R, Preston NJ, Maskell N. Interventions for the management of malignant pleural effusions: a network meta-analysis. *Cochrane Database Syst Rev*. 2016;2016:CD010529, <http://dx.doi.org/10.1002/14651858.CD010529.pub2>.
- Chow KM, Szeto CC, Li PK. Management options for hydrothorax complicating peritoneal dialysis. *Semin Dial*. 2003;16:389–94, <http://dx.doi.org/10.1046/j.1525-139x.2003.16080.x>.
- Agarwal R, Khan A, Aggarwal AN, Gupta D. Efficacy & safety of iodopovidone pleurodesis: a systematic review & meta-analysis. *Indian J Med Res*. 2012;135:297–304.
- Godazandeh G, Qasemi NH, Saghaei M, Mortazian M, Tayebi P. Pleurodesis with povidone-iodine, as an effective procedure in management of patients with malignant pleural effusion. *J Thorac Dis*. 2013;5:141–4, <http://dx.doi.org/10.3978/j.issn.2072-1439.2013.02.02>.
- Estrada Saló G, Farina Ríos C, Fibla Alfara JJ, Gómez Sebastián G, Unzueta MC, León González C. Neumotórax espontáneo: síndesis pleural con solución hidroalcohólica de povidona yodada. *Arch Bronconeumol*. 2003;39:171–4, [http://dx.doi.org/10.1016/S0300-2896\(03\)75352-6](http://dx.doi.org/10.1016/S0300-2896(03)75352-6).

9. Jabłoński S, Kordiak J, Wcisło S, Terlecki A, Misiak P, Santorek-Strumiłło E, et al. Outcome of pleurodesis using different agents in management prolonged air leakage following lung resection. *Clin Respir J*. 2018;12:183–92, <http://dx.doi.org/10.1111/crj.12509>.
10. Gulcan E, Korkmaz M, Kıdır V, Sanal B, Vural AH. Treatment with Povidone- Iodine of Pleural Effusion Due to Diaphragmatic Defect in a Patient Undergoing Peritoneal Dialysis. *Perit Dial Int*. 2016;36:233, <http://dx.doi.org/10.3747/pdi.2015.00263>.

Xavier E. Guerra-Torres^{a,*}, Pablo Rodríguez Doyáñez^a, Enrique Ovejero Merino^b, Alina Valeria Chávez Guillen^a, Hanane Bouarich^a, Fuensanta Moreno Barrio^{a,c}

^a Sección de Nefrología, Hospital Universitario Príncipe de Asturias, Alcalá de Henares, Madrid, Spain

^b Servicio de Cirugía General y del Aparato Digestivo, Hospital Universitario Príncipe de Asturias, Alcalá de Henares, Madrid, Spain

^c Facultad de Medicina y Ciencias de la Salud, Universidad de Alcalá, Alcalá de Henares, Madrid, Spain

*Corresponding author.

E-mail address: xguerrat@gmail.com (X.E. Guerra-Torres). <https://doi.org/10.1016/j.nefro.2020.09.010>

2013-2514/© 2020 Sociedad Española de Nefrología. Published by Elsevier España, S.L.U. This is an open access article under the CC BY-NC-ND license (<http://creativecommons.org/licenses/by-nc-nd/4.0/>).

SARS-CoV-2 infection on the kidney transplant waiting list: Can a patient be transplanted after COVID-19?

Infección por SARS-CoV-2 en lista de espera de trasplante renal: ¿se puede trasplantar un paciente con antecedente de COVID-19?

Dear Editor,

The SARS-CoV-2 pandemic has had a very negative impact on kidney transplant (KT) programmes in our area.¹ The high mortality rate among KT patients, particularly in the initial post-KT period, led to the suspension of activity in many centres during the first months of the pandemic. As transplant programmes have resumed, new issues have arisen. One of these is access to KT in patients with a history of SARS-CoV-2 infection. So far there are only two published cases,^{2,3} and none has been reported here in Spain. We present the case of a patient with a history of COVID-19 who subsequently had a KT.

This is a 70-year-old male, blood group A positive, with chronic kidney disease due to chronic tubulointerstitial nephritis, on regular haemodialysis. He was selected as a potential KT recipient on 09/07/2020. When he arrived at the hospital, he had a SARS-CoV-2 PCR protocol performed on nasopharyngeal exudate, obtaining a positive result with low viral load. The patient was asymptomatic and reported no contact with confirmed cases of COVID-19. Blood tests showed no abnormalities and no infiltrates were seen on chest X-ray. In view of the patient's positive PCR result, the KT was ruled out

and, in the absence of severity data, he was discharged for isolation at home.

The PCR was repeated 24 hours later, coming back negative. However, SARS-CoV-2 serology showed positive for IgG and negative for IgM. At that point, he was removed from the KT waiting list (WL) and a weekly PCR follow-up protocol was started. In order to reinstate the patient on the WL, it was decided to confirm negative PCR in 3 consecutive samples.

IgG became negative after two weeks (30/07/2020), while PCR results continued to be positive (Table 1). On 04/09/2020, he was put back on the WL, and on 13/09/2020, he was selected again as a possible KT recipient from a cadaveric donor. However, the PCR performed pre-KT was positive again, so he was ruled out and once again removed from the WL. The patient was finally reinstated on the WL on 09/10/2020 and received a KT from a cadaveric donor on 30/10/2020. He had a negative PCR on admission and in the subsequent repeat tests carried out routinely every 48 hours and then weekly during the post-KT period. At present he is doing well, with no SARS-CoV-2-related complications.

This is the first documented case in which positive PCR for SARS-CoV-2 was identified on admission of a patient as a potential KT recipient. Our patient was completely asymptomatic, which made it difficult to establish the time line of the infection. However, the viral load was low, there were no infiltrates on the chest X-ray and the serology was consistent