M. Carmen Ruiz-Fuentes, Agustina Rubert-Gómez De Quero, Carmen De Gracia-Guindo, Pilar Galindo-Sacristán, Antonio Osuna-Ortega

Unidad de Nefrología. Hospital Universitario Virgen de las Nieves. Granada.

Correspondencia: M. Carmen Ruiz Fuentes Unidad de Nefrología.

Hospital Universitario Virgen de las Nieves. Avda. Fuerzas Armadas, 2. 18012 Granada. mamenruizfuentes@telefonica.net

Renal amyloidosis due to hyper-IgD syndrome

Nefrologia 2012;32(6):865-6

doi:10.3265/Nefrologia.pre2012.Aug.11660

Dear Editor,

Amyloidoses are a group of life-threatening diseases characterized by deposition of fibrillar misfolded proteins with an antiparallel beta-sheet structure.1 Renal Amyloidosis is determined by extracellular deposition of amyloid fibrils within kidney compartments. Clinically evident renal involvement is presented as proteinuria or nephrotic syndrome.2 Systemic reactive (AA) amyloidosis, leading to renal failure, is a severe complication of most hereditary periodic fever syndromes. We report the occurrence of renal AA amyloidosis causing severe nephrotic syndrome in a young Italian man affected with Hyper-IgD Syndrome (HIDS).

CASE REPORT

A 29-year-old man of southern Italian ancestry, was admitted to the hospital. Since the first months of life he had experienced characteristic febrile attacks associated with sore throat, myalgias, vomiting and diarrhoea. Later the attacks of fever reduced their frequency but in the last year there was an increased frequency of febrile episodes with proteinuria in nephrotic range. On admission his blood pressure was 150/80mmHg and temperature 36.5°C. Heart sounds were clear with regular sinus rhythm and pulse rate was 88 beats/min. Physical ex-

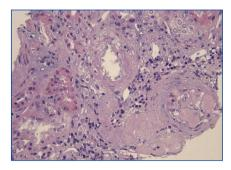

Figure 1. Kidney biopsy.

Extensive glomerular deposition of amorphous and pale acidophilic material with involvement of the capillary walls and mesangium and obliteration of some capillary lumens. There is also a deposition of this material in tubular basement membranes, in interstitium and in vessel walls (Hematoxylin and Eosin [H&E], 20x).

amination showed normal findings and no symptoms suggestive of respiratory, abdominal or urinary infection were apparent. Chest radiography and abdominal ultrasonography scan revealed no abnormalities. Laboratory investigations showed proteinuria 9.17g/day, a

raised erythrocyte sedimentation rate, a normal C-reactive protein, a total leukocyte count of 12.500/mm³, serum amvloid 3.67mg/L, serum IgD 233UI/ml (normal range 0-100), creatinine 1.09mg/dl. Immunological tests and other laboratory parameters resulted negative or within normal limits. Kidney biopsy: among 28 glomeruli, 18 showed a weakly eosinophilic amorphous material infiltrating mesangium (Figures 1 and 2). After positive Congo red staining, the deposits revealed apple-green birefringence under polarized light, consistent with the presence of amyloid. On immunochemistry, the amyloid deposits were negative for antibodies against kappa and lambda chains (Figure 3). Clinical and laboratory findings suggested diagnosis of systemic reactive amyloidosis. The research for MEFV, for Familial Mediterranean Fever (FMF) and TNFRSF1A, for Tumor Necrosis Factor Receptor-Associated Periodic Syndrome (TRAPS) mutations was negative; the research for 2 mevalonate kinase (MVK) mutations was

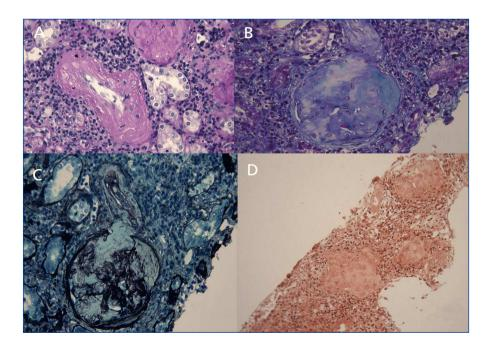

Figure 2. Kidney biopsy.

This material is only weakly positive for Periodic Acid-Schiff (PAS) (Fig. 2A, 20x), paler than collagen with Goldner Trichrome stain (Fig. 2B, 20x) and appears as negative defect (loss of argyrophilia) with Jones Methenamine Silver (JMS) stain (Fig. 2C, 20x); the glomeruli, tubules, interstitium and vessels stain with Congo red (Fig. 2 D, 10x).

positive in heterozygosis, diagnosing the HIDS. The patient started therapy with Anakinra, Interleukin -1 antagonist.

DISCUSSION

Renal amyloidosis comprise a spectrum of vascular, glomerular, and tubulointerstitial deposition. The reason for the preferential localization to one or the other compartment is not well established. It seems very likely that the varying chemicophysical properties of the amyloid fibrils determine the tropism. Currently, the distribution patterns do not aid in the management of the patients.3 At least 25 different precursor proteins are known and are associated with a variety of inflammatory, immune, infectious, and hereditary conditions. Most renal amyloidosis is either the result of primary fibrillar deposits of immunoglobulin light chains known as amyloid L (AL) or secondary to fibrillar deposits of serum amyloid A (AA) protein fragments. Renal involvement can be found in some monogenic diseases, the hereditary periodic

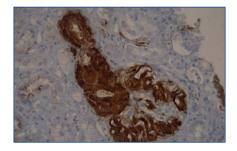

Figure 3. Kidney biopsy
The involvement of a glomerulus
and its urinary pole by amyloid
deposits intensively and specifically
stained with an anti-amyloid A
antibody (PeroxidaseAntiperoxidase/Diaminobenzidine
stained, 40x).

fever syndromes, which present with recurrent inflammation and unexplained fevers as part of their phenotype. Familial Mediterranean Fever (FMF) is the most widely known and the most prevalent of these inherited disorders.4 The most dreaded complication of untreated FMF is amyloidosis, which eventuates in renal failure in as many as 20 % of patients in some populations. HIDS, which mimics FMF, is a much rarer disease; it has been reported mainly in families of European ancestry, most of whom are clustered in The Netherlands. It is inherited in autosomal recessive manner. Mutations in the gene encoding MVK constitute the molecular defect in HIDS. The defective gene resides on chromosome 12q. MVK is a key enzyme in the biosynthesis of cholesterol and isoprenoid. HIDS is caused by a defect in the isoprenoid pathway; presumably, intermediary metabolites of the isoprenoid pathway (or a shortage of certain metabolites) influence the immune system in such a way that high levels of IgD are produced.5 HIDS is characterized by recurrent, self-limiting attacks of fever occurring since early childhood. Febrile episodes usually last 3-7 days and are variably associated with headache, arthralgias, lymphadenopathy, abdominal pain, diarrhoea, vomiting, and skin lesions. The diagnosis of HIDS is based on clinical criteria and elevated serum immunoglobulin D (IgD) levels (100IU/ml). Amyloidosis has been reported only rarely in HIDS. In 2006 Obici et al. did the first report to describe the occurrence of renal AA amyloidosis causing severe nephrotic syndrome in a young Italian man affected with HIDS.6

Conflict of interest

The authors declare that there is no conflict of interest associated with this manuscript.

- Merlini G, Bellotti V. Molecular mechanisms of amyloidosis. N Engl J Med 2003;349:583-96.
- Westermark P, Benson MD, Buxbaum JN, Cohen AS, Frangione B, Ikeda S, et al. A primer of amyloid nomenclature. Amyloid 2007;14:179-83.
- 3. Hopfer H, Wiech T, Mihatsch MJ. Renal amyloidosis revisited: amyloid distribution, dynamics and biochemical type. Nephrol Dial Transplant 2011;26:2877-84.
- 4. Dickie LJ, Savic S, Aziz A, Sprakes M, McDermott MF. Periodic fever syndrome and autoinflammatory diseases. F1000 Med Rep 2010;2:1-4.
- Klasen IS, Goertz JH, Van De Wiel, Weemaes CM, Van Der Meer JW, Drenth JP. Hyper-immunoglobulin A in the hyperimmunoglobulinemia D syndrome. Clin Diagn Lab Immunol 2001;8:58-61.
- Obici L, Manno C, Onetti Muda C, Picco P, D'Osualdo A, Merlini G. First report of systemic reactive (AA) amyloidosis in a patient with the hyperimmunoglobulinemia D with periodic fever syndrome. Arthritis Rheum 2004;50:2966-9.

Gioacchino Li Cavoli¹, Daniela Passantino², Calogera Tortorici¹, Luisa Bono¹, Angelo Ferrantelli¹, Carlo Giammarresi¹, Ugo Rotolo¹

¹ Division of Nephrology and Dialysis. Civic and Di Cristina Hospital. Palermo (Italy).

² Anatomical Pathology Services. Civic and Di Cristina Hospital. Palermo (Italy).

Correspondence: Gioacchino Li Cavoli Division of Nephrology and Dialysis, Civic and Di Cristina Hospital, via Francesco Cilea 43, 90144, Palermo, Italy. gioacchinolicavoli@libero.it

866 Nefrologia 2012;32(6):836-66