letters to the editor

preeclamptic damage (such as endotheliosis, mesangial proliferation and even interstitial fibrosis); and most of all, the course of the disease being related to childbirth.3 The final diagnosis was drug-induced p-ANCA in vasculitis conjunction with toxaemia. In this case, systemic symptoms may have been related to prior intake of hydralazine and/or methyldopa. In addition, its episodic nature fully coincides with the autoimmunity-promoting effect described in the literature for both drugs; in the case of hydralazine, this also seems to be linked to the development of some types of pulmonary-renal syndrome and ANCA-positive pauci immune glomerulonephritis.4,5

Conflicts of interest

The authors affirm that they have no conflicts of interest related to the content of this article.

- Poon LC, Kametas NA, Chelemen T, Leal A, Nicolaides KH. Maternal risk factors for hypertensive disorders in pregnancy: a multivariate approach. J Hum Hypertens 2010;24(2):104-10.
- Maynard SE, Thadhani R. Pregnancy and the kidney. JAm Soc Nephrol 2009;20(1):14-22.
- McDonald SD, Han Z, Walsh MW, Gerstein HC, Devereaux PJ. Kidney disease after preeclampsia: a systematic review and metaanalysis. Am JKidney Dis 2010;55(6):1026-39.
- Dobre M, Wish J, Negrea L. Hydralazineinduced ANCA-positive pauci-inmune glomerulonephritis: a case report and literature review. Ren Fail 2009;31(8):745-8.
- Kalra A, Yokogawa N, Raja H, Palaniswamy C, Desai P, Zanotti SC, et al. Hydralazine-Induced Pulmonary-Renal Syndrome: A Case Report. Am J Ther 2011 Sep 20. [Epub ahead of print].

Carlos Mañero-Rodríguez¹,

Limber I. Rojas-Pérez¹, José L. Rosales², Mercedes Caba³, Mercedes Gómez-Morales³, Antonio Navas-Parejo Casado¹

¹ Servicio de Nefrología.

Hospital Universitario San Cecilio. Granada. (Spain).

² Servicio de Reumatología.

Hospital Universitario San Cecilio. Granada. ³ Departamento de Anatomía Patológica. Facultad de Medicina de Granada (Spain). **Correspondence:** Carlos Mañero Rodríguez Servicio de Nefrología.

Hospital Universitario San Cecilio. Avda. Doctor Olóriz, 16. 18012 Granada (Spain).

calberto.manero.sspa@juntadeandalucia.es

Medullary aplasia in c-ANCA positive patient with end-stage lupus nephritis

Nefrologia 2012;32(2):266-8 doi:10.3265/Nefrologia.pre2011.Dec.11154

To the Editor,

Autoimmune processes affecting the kidneys are heterogeneous clinical entities and their differential diagnosis is complex. The best example is systemic lupus erythematosus (SLE), whose pleomorphisms can range from skin or joint lesions to lupus nephritis (LN). Its diagnostic criteria were revised in 1997 by the American College of Rheumatology (ACR), and by following them, the syndrome can be defined with a sensitivity and specificity of 96%.1 However, atypical clinical profiles are hard to interpret, and the symptoms in such cases are often anachronical and non-specific.

In this context, we present the case of a 40 year old patient with a history of smoking, obesity and high blood (HBP) with pressure no pharmacological treatment. The patient was admitted to the nephrology department because he had experienced fever, diarrhoea/vomiting, weight loss, and progressive decrease in diuresis for 3 weeks. Laboratory results then showed severe renal dysfunction (urea 383mg/dl; creatinine 20.3mg/dl), hypoalbuminaemia (2.3g/dl)and anaemia (haematocrit 20%: haemoglobin 6.9g/dl; mean cell volume 88 fL). Meanwhile, complementary

tests found microhaematuria, blood clotting disorders (prothrombin activity haptoglobin 89%: 298mg/dl; reticulocytes 1.5%; low schistocytosis; positive direct Coombs test) in addition to abnormalities found by ultrasound (normal-sized kidneys with cortical hyperechogenicity). In light of these results, and suspecting a glomerular with incomplete process, data suggesting haemolytic anaemia, we performed emergency haemodialysis and a blood transfusion.

Other results gathered at the same time were as follows: negative stool and blood cultures; negative serology for bacteria and parasites; viral serology for hepatitis B, C and HIV showing positive IgM and IgG for cytomegalovirus (CMV), Coxsackievirus, herpes simplex and herpes varicella zoster; and decreased C3 fraction (51mg/dl). A renal biopsy showed generalised glomerulosclerosis in 60% of the sample, with fibrous crescents (some glomeruli showing poorly defined margins), cystic tubular atrophy, fibrosis and interstitial lymphocytic infiltrate. There were also signs of proliferative arteriopathy having to do with HBP (Figure 1).

With a presumed diagnosis of rapidly extracapillary progressive glomerulonephritis (GN) against the diagnosis of SLE, we administered adjuvant immunosuppressive drugs with dialysis (prednisone 1mg/kg/day and azathioprine (AZA) 2mg/kg/day) while waiting for immunology test results. Tests found the following results: ANA (+) at a titre of 1:640; anti-dsDNA (+) 126IU/ml; anti-Sm (+) 1.54U/ml and c-ANCA (proteinase 3specific cytoplasmic antineutrophil cytoplasmic antibodies) (+) 52.8U/ml. Anticardiolipin and lupus anticoagulant antibodies were negative. This was sufficient to diagnose the syndrome as WHO class VI lupus nephritis in a systemic context (syndrome met 5 of the ACR criteria: nephritis, serositis, abnormal blood tests, ANA at high titres, anti-dsDNA and anti-Sm). Despite the positive results and

letters to the editor

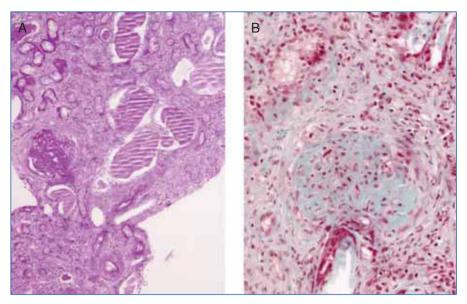

Figure 1. Renal Biopsy. Severe glomerulosclerosis and tubular lesion A) Advanced renal lesion with glomerulosclerosis, cystification and tubular atrophy (PAS stain, 4x). B) Sclerotic glomerulus with fibrous crescent. Bowman's capsule with poorly defined margins and inflammatory interstitial infiltrate (Masson's trichrome stain 10x).

proposed treatment, the patient's renal function never recovered and urine output remained below 500cc/24h.

Eight months after symptom onset (during which time the patient's anaemia could not be controlled correctly despite maintaining immunosuppressant treatment) the patient suffered from numerous complications. These included acute coronary syndrome (ACS), an episode of diarrhoea and high fever that did not respond to either astringent or antibiotic treatment, and lastly, severe pancytopoenia (2320 000 red blood cells/ μ 1, 890 leukocytes/ μ 1, 51 000 platelets/ μ l), with a low reticulocyte production index (0.2%) and negative direct and indirect Coombs test. As there was a strong suspicion of a lupus flare and/or myelotoxicity, the recommendation was to intensify immunomodulatory treatment with a methylprednisolone bolus and discontinue AZA. In addition, we also decided to administer granulocyte colony-stimulating factors (filgrastim: 480μ g/sc/day). However, there was no megakaryocyte response, and a bone marrow biopsy revealed intense hypoplasia with developmental anomalies, and glycophorin-negative

proerythroblasts which might be linked to SLE, although it was impossible to

rule out simultaneous chronic infection with parvovirus B19 (Figure 2). A new viral serology test also confirmed the presence of IgG antibodies (against the diagnosis of parvovirus) along with a blood count of 68 000 copies/ml of CMV DNA. It was then decided to start foscarnet 50mg/kg/day to prevent the myelotoxic effect of ganciclovir, and intravenous immunoglobulin (60g/day). This association did not provide anv haematological benefits and was manifestly unable to prevent a new episode of bloody diarrhoea complicated by a pulmonary haemorrhage which could not be resolved even by using combined treatment with daily dialysis and plasmapheresis. In the end, the patient died in the intensive care unit due to sepsis secondary to infection with Escherichia coli.

In conclusion, the case described is an excellent example of atypical SLE with severe LN with no classical signs of the disease such as skin and joint disorders, with wasting syndrome (fever, anaemia) and severe renal failure being

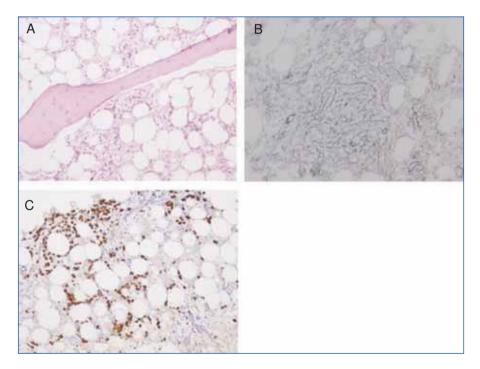

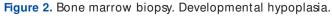

Marked medullary hypoplasia (A) with focal reticulin fibrosis (B) and decreases in all haematopoietic series. Low percentage of cells positive for myeloperoxidase in the myeloid series. (A: haematoxylin-eosin; B: stain for reticulin fibres; C: immunohistochemical stain for myeloperoxidase 10x).

letters to the editor

predominant. The main underlying conditions were generalised glomerulosclerosis/fibrous

crescents/interstitial disorders (compatible with advanced extracapillary GN) without the lesions typical of proliferative forms of LN.² In addition, obtaining a positive test for c-ANCA antibodies (antiproteinase 3) instead of p-ANCA was also uncommon; p-ANCA is more prevalent according to most authors (present in 15%-30% of cases of SLE).³⁻⁵ Complications that arose after diagnosis included ACS as an expression of systemic inflammation and atherosclerosis, and evolution of the initial haemolvtic anaemia to irreversible medullary aplasia of unknown aetiology (possibly secondary to chronic infection with parvovirus B19).67 The patient did not respond to discontinuing AZA or to intensive treatment with intravenous gammaglobulins, plasmapheresis or colony-stimulating factors. This fact, combined with the array of symptoms caused by CMV (enteritis and pulmonary haemorrhage) defined the final outcome and made us re-consider that both infections were co-existing opportunistic entities, and perhaps, the agents triggering the lupus flare.7-10

Conflicts of interest

The authors affirm that they have no conflicts of interest related to the content of this article.

- Hochberg MC. Updating the American College of Rheumatology revised criteria for the classification of SLE. Arthritis Rheum 1997;40:1275.
- Weening JJ, D'Agati VD, Schwartz MM, Seshan SV, Alpers CE, Appel GB, et al. The classification of glomerulonephritis in systemic lupus erythematosus revisited. Kidney Int 2004;65:521-30.
- Galeazzi M, Morozzi G, Sebastiani GD, Bellisai F, Marcolongo R, Cervera R, et al. Anti-neutrophil cytoplasmic antibodies in 566 European patients with systemic lupus eythematosus: prevalence, clinical associations and correlation with other autoantibodies. European Concerted Action on the Immunogenetics of SLE. Clin Exp Rheumatol 1998;16(5):541-6.
- 4. Nasr SH, D'Agati VD, Park HR, Sterman

PL, Goyzueta JD, Dressler RM, et al. Necrotizing and crescentic lupus nephritis with antineutrophil cytoplasmic antibody seropositivity. Clin J Am Soc Nephrol 2008;3(3):682-90.

- Pan HF, Fang XH, Wu GC, Li WX, Zhao XF, Li XP, et al. Anti-neutrophil cytoplasmic antibodies in new-onset systemic lupus erythematosus and lupus nephritis. Inflammation 2008;31(4):260-5.
- Wells DK, Ward MM. Nephritis and the risk of acute myocardial infarction in patients with systemic lupus erithematosus. Clin Exp Rheumatol 2010;28(2):223-9.
- Hession MT, Au SC, Gottlieb AB. Parvovirus B 19-associated systemic lupus erythematosus: clinical mimicry or autoimmune induction? J Rheumatol 2010;37(11):2430-2.
- Ramos-Casals M, Cuadrado MJ, Alba P, Sanna G, Brito-Zerón P, Bertolaccini L, et al. Acute viral infections in patients with systemic lupus erythematosus: description of 23 cases and review of the literature. Medicine 2008;87(6):311-8.
- Declerck L, Queyrel V, Morell-Dubois S, Dewilde A, Charlanne H, Launay D, et al. Cytomegalovirus and systemic lupus: severe infection and difficult diagnosis. Rev Med Interne 2009;30(9):789-93.
- González León R, Castillo Palma MJ, García Hernández FJ, Sánchez Román J. Severe infections in a cohort of patients with systemic lupus erythemathosus. Med Clin (Barc) 2010;135(8):365-7.

Carlos Mañero-Rodríguez¹,

Antonio Navas-Parejo Casado1,

Mercedes Gómez²,

Raimundo García-del Moral²,

Antonio Osuna³, Sebastián Cerezo-Morales¹ ¹ Servicio de Nefrología. Hospital Universitario

- San Cecilio. Granada (Spain).
- ² Departamento de Anatomía Patológica.
- Facultad de Medicina de Granada (Spain). ³ Servicio de Nefrología.

Hospital Universitario Virgen de las Nieves. Granada (Spain).

Correspondence: Carlos Mañero Rodríguez Servicio de Nefrología.

Hospital Universitario San Cecilio.

Avda. Doctor Oloriz, 16. 18012 Granada (Spain).

calberto.manero.sspa@juntadeandalucia.es

Pregnancy and haemodialyisis: a case study

Nefrologia 2012;32(2):268-70 doi:10.3265/Nefrologia.pre2011.Dec.11061

To the Editor,

Pregnancy among patients in periodical haemodialysis programmes is still unusual, conception rates ranging between 0.5% and 1.4%, depending on the series.^{1,2} This is due to a number of factors that decrease fertility and the difficult management of pregnancy during dialysis, owing to scarce experience. However, the most recent studies published by different work groups report encouraging pregnancy success rates of nearly 70%, thanks to improved dialysis techniques and better maternal and foetal care.³⁻⁵

We present the case of a 35 year old woman with chronic kidney disease secondary to type 1 membranoproliferative glomerulonephritis, diagnosed by renal biopsy in 1989. She started haemodialysis treatment in June 1994 and underwent cadaver-donor kidney transplantation in December 1995.

On 11 July 2008, she started periodical haemodialysis treatment again due to chronic allograft nephropathy. Comorbidities included secondary hyperparathyroidism treated with calcitriol, hyperuricaemia treated with alopurinol, anaemia treated with subcutaneous epoetin alfa and oral iron supplements, and hypertension treated with calcium channel blockers, beta blockers and diuretics.

When the patient returned to dialysis, immunosuppressant drugs were gradually discontinued (steroids, calcineurin inhibitors and mycophenolate mofetil) and the patient was transitioned to darbepoetin alfa and intravenous iron supplements Transfusion of 2 units of red blood cells was necessary during the first session due to anaemia with a haemoglobin level of 6.9g.