

9. Mohabbat W, Greenberg RK, Mastracci TM, Cury M, Morales JP, Hernández AV. Revised duplex criteria and outcomes for renal stents and stent grafts following endovascular repair of juxtarenal and thoracoabdominal aneurysms. *J Vasc Surg* 2009;49(4):827-37.
10. Davies MG, Saad WE, Bismuth JX, Naoum JJ, Peden EK, Lumsden AB. Endovascular revascularization of renal artery stenosis in the solitary functioning kidney. *J Vasc Surg* 2009;49(4):953-60.

Ángela M. Soriano-Pérez,

Yolanda Baca-Morilla, Beatriz Galindo-de Blas, M. Paz Bejar-Palma, Magdalena Martín-Ortiz, M. Pilar Bueno-Millán

Servicio de Anestesiología.

Reanimación y Terapéutica del Dolor.

Complejo Hospitalario de Jaén (Spain).

Correspondence: Ángela M. Soriano Pérez

Servicio de Anestesiología.

Reanimación y Terapéutica del Dolor.

Complejo Hospitalario de Jaén (Spain).

Manuel Caballero Venzala, 8 5C. 23009 Jaén.

bacamorilla@hotmail.com

angelasoriano_@hotmail.com.

Sub-acute renal failure in patient with fever of unknown origin

Nefrologia 2012;32(2):260-2

doi:10.3265/Nefrologia.pre2011.Dec.11264

To the Editor,

In a typical case of sarcoidosis, the patient will present with pulmonary lesions, be diagnosed, and later develop renal disorder. Nevertheless, in rare cases, renal symptoms may precede pulmonary symptoms.¹⁻³

In this article, we present the case of a male patient aged 18 years, employed as an animal caregiver. He was admitted to the emergency department of his referral hospital due to a long-term fever, and while hospitalised, he developed sub-acute renal failure. He was subsequently referred to our department for evaluation; with plasma creatinine (PCr) values of 6mg/dl.

He had experienced a high fever during 2 months, which began a week after a suspicious tick bite. Fever was present daily following no particular schedule, and he also had night sweating. The local hospital had provided him with different empirical antibiotic treatments for a suspected case of boutonneuse fever or other infectious diseases. Upon admission, antibiotic treatment had been discontinued for 20 days and fever persisted. Results from the analysis upon admission are shown in Table 1. Other relevant data: circulating immune complexes, 54.9µg/ml; 1.25(OH)2D, 8.6pg/ml; 25(OH)D, 8.1pg/ml; ACE, 23IU/l. All results were negative for a wide-range of infections. Thoracic x-ray: normal upon admission; 1 month later, signs of small bibasilar pulmonary infiltrates with halo sign. Axial computed tomography was normal. Renal ultrasound was normal. The lung scintigraphy image is shown in Figure 1.

The decrease in renal function initially suggested a pre-renal +/- post-infectious origin, possibly in association with acute tubular necrosis. During the first days, renal function improved progressively before worsening once again, with values returning to those measured upon admission (Figure 2). Proteinuria, which was initially in the non-nephrotic range (1-2g/24h), later reached the nephrotic range (Figure 2). In light of the above data, doctors decided to perform a renal biopsy (26 August 2011). After receiving the results from the biopsy and the lung scintigraphy, treatment was initiated with prednisone 1mg/kg/day; the fever

resolved, PCr improved (1.5mg/dl) and proteinuria also improved.

Our final diagnosis was stage II chronic kidney disease secondary to sarcoidosis with mild hypercalcaemia and granulomatous interstitial nephritis +/- associated with glomerular process, secondary hypoparathyroidism and distal tubular acidosis secondary to interstitial nephritis.

DISCUSSION

Hypercalcaemia is the most frequently detected abnormality in sarcoidosis, and is present in between 10% and 15% of cases. The mechanism leading to hypercalcaemia works due to activated macrophages in the lungs and lymph nodes being capable of increasing calcitriol production. In our patient, 1,25(OH) and 25(OH) vitamin D levels were low, possibly due to the long period of hospitalisation without exposure to sunlight. In addition, we detected severe suppression of parathyroid hormone (PTH) despite the fact that PTH levels should have been higher according to the patient's stage of chronic kidney disease. We concluded that the decrease in PTH levels was caused by hypercalcaemia, despite the fact that vitamin D values were not elevated.^{4,5}

Approximately 20% of patients with sarcoidosis have a granulomatous renal disease. Granulomatous interstitial nephritis is common in sarcoidosis^{6,7}; however, development of manifest clinical symptoms of renal failure is unusual. In

Table 1. Evolution of analysis results

	Admission 19/7/2011	At 6 days	At 16 days	At 29 days	Renal biopsy 29/8/2011	Start of treatment 9/9/2011	After 20 days	After 51 days
Haemoglobin (g/dl)	10	11.4	9.9	10.1	8	9.3	12	14.6
Diuresis (cc)	4000	5300	4500	3500	2200	2200	2200	4000
Urea (mg/dl)	70	44	70	54	41	58	49	47
Creatinine (mg/dl)	4.7	2.8	4.4	4	3.5	2.3	1.5	1.6
Proteinuria (g/24h)		4.5	1.9	5.4	1.8			0.7
P-type calcium (mg/dl)	10.6	10.3	10.2	10.7	9.9	10	9.5	11.1
O-type calcium (mg/dl)		8			10			11.3
Parathyroid hormone (pg/ml)			10					25

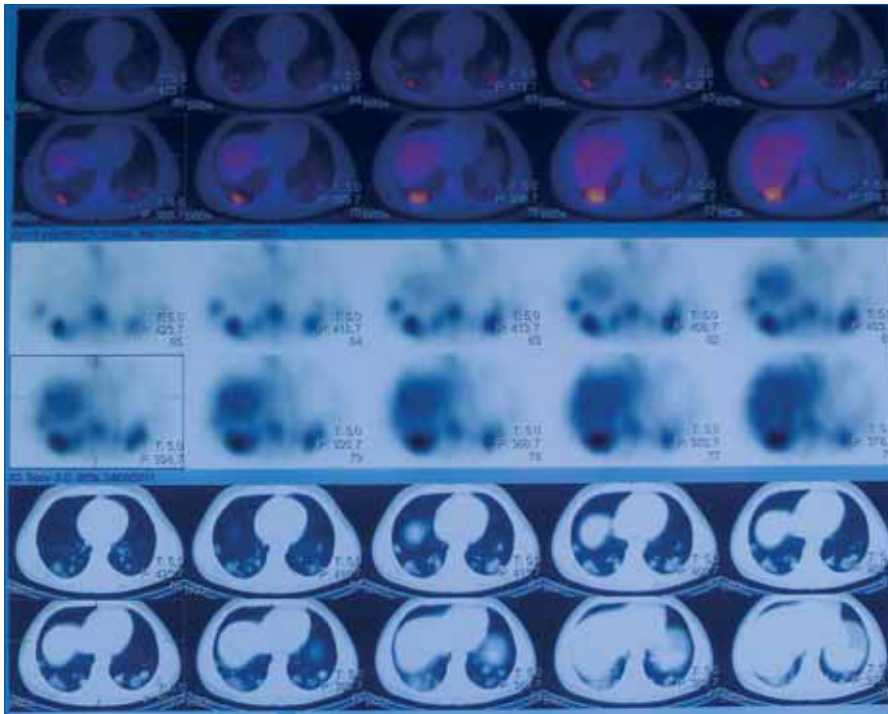

Figure 1. Lung scintigraphy of sarcoid lesions

the case in question, however, the patient did present evident kidney disease, and made good progress when treated with steroids. The decrease in renal function in such cases is mild to moderate, and on other occasions, glycosuria, renal tubular acidosis and abnormal values due to tubular damage have been observed. This

was probably also true for our patient, who suffered from metabolic acidosis throughout the hospital stay, with polyuria, no aminoaciduria, and requiring oral bicarbonate even when renal function was at its best levels. For this reason we suspected distal tubular acidosis, and the condition resolved with treatment.⁸

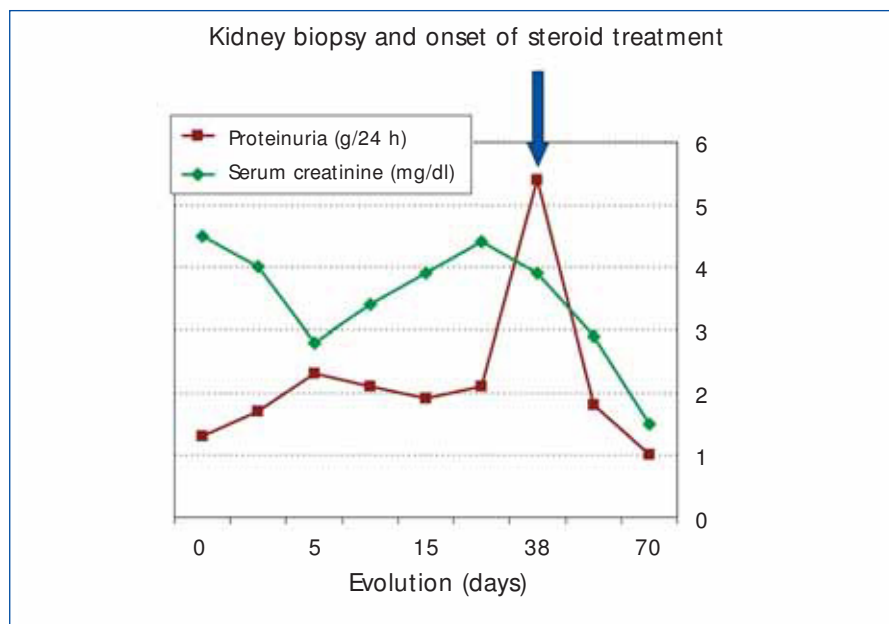

Figure 2. Table showing evolution of proteinuria and renal function.

Lastly, glomerular damage in sarcoidosis is the third and least frequent form of renal involvement. Membranous glomerulonephritis is the most widely-documented histological form, and nephropathy with minimal changes (which we suspected of in our patient) is rarely observed. It progresses clinically with varying levels of proteinuria, and it is frequently accompanied by nephrotic syndrome with active sediment. In our case we did not detect complete nephrotic syndrome, but proteinuria within the nephrotic range was found in some samples, and this cannot be attributed to the tubular disease alone. For this reason, and given the absence of glomerular disease according to the simple microscope image and the absence of immune deposits, we believe that an additional glomerular process was involved. We think that minimal lesions were present, but cannot confirm this hypothesis since no electron microscope examination was made that would confirm presence of such lesions.^{9,10}

Our case stands out because our patient presented all 3 basic kidney abnormalities that can be caused by sarcoidosis (and response to treatment was excellent). It was also interesting that he would experience hypoparathyroidism and distal tubular acidosis, both secondary to sarcoid infiltration.

Conflicts of interest

The authors affirm that they have no conflicts of interest related to the content of this article.

1. Chapelon Abric C. Severe extratoracic sarcoidosis. *Rev Med Interne* 2011;32(2):80-5.
2. Ibrik O, Samon R, Roda A, Roca R, González JC, Viladoms J, et al. Sarcoidosis: diagnosis from the renal function and hypercalcemia. *Nefrologia* 2011;31(3):371-2.
3. Gobel U, Ketritz R, Schneider W, Luft F. The protean face of renal sarcoidosis. *J Am Soc Nephrol* 2001;12:616-23.
4. Le Besnerais M, François A, Leroy F, Janvresse A, Levesque H, Marie I. Renal sarcoidosis: a series of five patients. *Rev Med Interne* 2011;32(1):3-8.
5. Falk S, Kratzsch J, Paschke R, Koch CA.

- Hypercalcaemia as result of sarcoidosis with normal concentrations of vitD. *Med Sci Monit* 2007;13(11):CS133-6.
- Cuxart M, Pcazo M, Sanz R, Muntané RJ. Granulomatous interstitial nephritis in the absence of extrarenal sarcoid. *Nefrologia* 2010;30(6):701-2.
 - Kim SJ, Hee Sung S. A case of idiopathic granulomatous interstitial nephritis with an unusually large granuloma. *Ren Fail* 2010;32(1):139-42.
 - Monge M, Miquel O, Dogurdin F, Modeliar SS, Glérant JC, Hacène S, et al. Sarcoidosis and the kidney: not only the granulomatous interstitial nephritis. *Clin Nephrol* 2009;71(2):192-5.
 - Nishimoto A, Tomiyoshi Y, Sakemi T, Kanegae F, Nakamura M, Ikeda Y, et al. Simultaneous occurrence of minimal change glomerular disease, sarcoidosis and hashimoto's thyroiditis. *Am J Nephrol* 2000;20(5):425-8.
 - Knehtl M, Debiec H, Kamgang P, Callarde P, Cadranel J, Fonco P, et al. A case of phospholipase A receptor positive membranous nephropathy precedin sarcoid-associated granulomatous tubulointerstitial nephritis. *Am J Kidney Dis* 2011;57(1):140-3.

Manuel Polaina-Rusillo¹,
Josefa Borrego-Hinojosa¹,
César Ramírez-Tortosa²,
M. del Pilar Pérez-del Barrio¹,
Enoc Merino-García¹, Antonio Liébana-Cañada¹

¹ Servicio de Nefrología. Complejo Hospitalario Ciudad de Jaén.

² Servicio de Anatomía Patológica. Complejo Hospitalario Ciudad de Jaén (Spain).

Correspondence: Manuel Polaina Rusillo
Servicio de Nefrología. Complejo Hospitalario Ciudad de Jaén (Spain).
nefropolaina@yahoo.es

Rhabdomyolysis with acute renal failure secondary to taking methadone

Nefrologia 2012;32(2):262-3

doi: 10.3265/Nefrologia.pre2011.Dec.11256

To the Editor,

Rhabdomyolysis is a disorder caused when damaged muscle releases toxic substances such as creatine kinase (CK)

and myoglobin into the bloodstream. The main associated risk factors are alcoholism, lesions caused by compression, overexertion, heat intolerance, sunstroke, low phosphate levels, convulsions and drug use or overdose. Drugs commonly involved are cocaine, amphetamines, statins and heroin.

We present the case of a male patient aged 41 years who was transported to the emergency department due to reduced consciousness after falling at home. His medical history included hepatitis C, paranoid schizophrenia and habitual use of heroin. In the 72 hours prior to admission, he began to experience muscle weakness and widespread myalgia, which coincided with starting a methadone rehabilitation programme. In the 24 hours before admission, he also experienced headache, nausea, vomiting and a fever of 39.5°C.

Physical examination showed drowsiness, lack of awareness of surroundings, hypotension (70/30mm Hg), 72% baseline oxygen saturation and signs of mucocutaneous dehydration. The examination revealed no other significant abnormalities. The blood count and biochemical test results were as follows: pH 7.10; PCO₂ 23mm Hg; HCO₃ 16mEq/l; haemoglobin 15.5mg/dl; leukocytes 23x10³/uL (88% neutrophils); C-reactive protein (CRP) 10mg/dl; creatinine 2.88mg/dl; potassium 6.6mEq/l; alanine aminotransferase 160IU/l; aspartate aminotransferase 523IU/l; phosphorus 7.0mg/dl; CPK 86 000IU/l. Neurological disorders were ruled out by a cranial CT and lumbar puncture. In subsequent hours, renal function deteriorated until serum creatinine reached 11.4mg/dl. Volume replacement therapy was initiated, which resulted in significant positive balances and urine production; renal function improved continuously over the following days. Haemodialysis was not required. Upon discharge, the patient's creatinine level was 2.1mg/dl, but he was lost to follow-up.

Acute renal failure is the most severe complication of rhabdomyolysis,

whose prognosis depends on the degree to which renal function is compromised. It often presents with high CPK levels, hypercalcaemia, hyperphosphataemia and high anion gap metabolic acidosis. Our patient experienced all of these disorders. "Hard" drugs such as heroin and cocaine are classically associated with rhabdomyolysis. It is widely demonstrated that narcotics lead to rhabdomyolysis, which causes acute renal failure due to tubular obstruction arising when myoglobin leaks into the kidney.¹

Mechanisms associated with the development of rhabdomyolysis in cases of drug abuse are decreased level of consciousness, coma or prolonged immobilisation being the main cause. Prolonged compression of muscles leads to ischaemia, which in turn triggers rhabdomyolysis. On the other hand, the direct manner in which methadone leads to rhabdomyolysis seems to arise from an increase in the muscle's demand for oxygen, which augments the state of muscle ischaemia.^{1,2}

Most of the cases described are associated with abuse of multiple substances, such as heroin, cocaine, benzodiazepines or alcohol.^{3,4} However, our case is an interesting one, since few articles describe rhabdomyolysis and acute renal failure caused by methadone abuse.^{1,5}

Conflicts of interest

The authors affirm that they have no conflicts of interest related to the content of this article.

- Hojs R, Sinkovic A. Rhabdomyolysis and acute renal failure following methadone abuse. *Nephron* 1992;62(3):362.
- Blain PG, Lane RJ, Bateman DN, Rawlins MD. Opiate-induced rhabdomyolysis. *Hum Toxicol* 1985;4(1):71-4.
- O'Connor G, McMahon G. Complications of heroin abuse. *Eur J Emerg Med* 2008;15(2):104-6.
- Fraser DM. Methadone overdose. Illicit use of pharmaceutically prepared parenteral narcotics. *JAMA* 1971;217:1387-9.