

## Renal infarction in patient with long-standing ventricular aneurysm

Borja Quiroga, Alba Santos, Úrsula Verdalles, Javier Reque, Soledad García de Vinuesa, Marian Goicoechea, Ana Pérez de José, Nicolás Macías, José Luño

Servicio de Nefrología. Hospital General Universitario Gregorio Marañón. Madrid (Spain)

Nefrologia 2012;32(2):233-4

doi:10.3265/Nefrologia.pre2012.Feb.11377

Renal infarction is an uncommon event that often goes undetected due to its symptoms and analytical data being non-specific. The most frequent causes of renal infarction are embolic events (due to atrial fibrillation, thromboembolism after a myocardial infarction or release of atheromatous plaque), although it may also be secondary to thrombosis or renal artery dissection. Typical clinical manifestations include nausea, vomiting and intractable abdominal pain, although renal infarction may also be asymptomatic. Ventricular aneurysms are a complication in 30% of anterior myocardial infarctions and they are accompanied by several additional complications, such as sustained ventricular tachycardia, arterial embolism or heart failure.

We present the case of a patient with a renal infarction secondary to a ventricular aneurysm caused by a prior myocardial infarction.

The 61 year old patient came to the Emergency Department due to intense pain in the right renal fossa lasting 5 hours. Medical history included primary arterial hypertension, dyslipidaemia and an acute myocardial infarction in 1997 that was treated by placing a stent in the right coronary artery. The patient was undergoing treatment with acetylsalicylic acid, nitroglycerin, simvastatin and diltiazem. Physical examination revealed a blood pressure of 143/94mm Hg, heart rate of 84 beats per minute, and lack of fever. The patient experienced intense pain in right renal fossa, with no other abnormalities.

The Emergency Department laboratory analysis found the following: haemoglobin, 13.5g/dl; leukocytes, 14  $300/\mu$ l; platelet count, 201  $000/\mu$ l; creatinine, 1.17mg/dl (baseline

1mg/dl); urea, 42mg/dl; sodium, 136mmol/l; potassium, 3.8mmol/l; alanine transaminase, 66IU/l; aspartate transaminase, 97IU/l; bilirubin, 0.9mg/dl; gamma-glutamyl transferase, 28IU/l; alkaline phosphatase, 43IU/l; lactate-dehydrogenase (LDH), 2124IU/l; creatine-kinase, 1210IU/l; C-reactive protein, 1.1mg/dl. The systematic urine analysis showed only 5-10 leukocytes per field.

Electrocardiography was performed, revealing sinus rhythm with several ventricular and atrial extrasystoles. The Emergency Department performed an abdominal ultrasound which showed no inflammatory changes in the right iliac fossa. It was concluded that the kidneys presented no significant abnormalities.

Given the patient's intense pain and high LDH level, computed tomography was performed. The scan revealed an extensive right renal infarction with a filling defect in the main renal artery, proximal to its trifurcation (Figure 1).

The patient was admitted and began systemic anticoagulation therapy with heparin sodium.

The echocardiogram performed on the day after hospital admission showed akinesis of the inferior septum, inferior wall and distal third of all walls, with an aneurysm of the distal thirds of the anterior and lateral walls; left ventricular ejection fraction 35%; mild to moderate mitral regurgitation; and mild tricuspid regurgitation (Figure 2). A Holter monitor confirmed the presence of multiple ventricular extrasystoles.

During the following days, the patient's renal function decreased to 1.6mg/dl, at which point it stabilised.

The interesting feature of this case is that thromboembolic events following an infarction due to a left ventricular thrombus usually appear in an early stage (the first 4 months),<sup>8</sup> while in our patient, they occurred 15 years later. Likewise, in 80% of all cases, left ventricular aneurysms

Servicio de Nefrología. Hospital General Universitario Gregorio Marañón. Doctor Esquerdo, 46. 28007 Madrid. Spain. borjagg@gmail.com

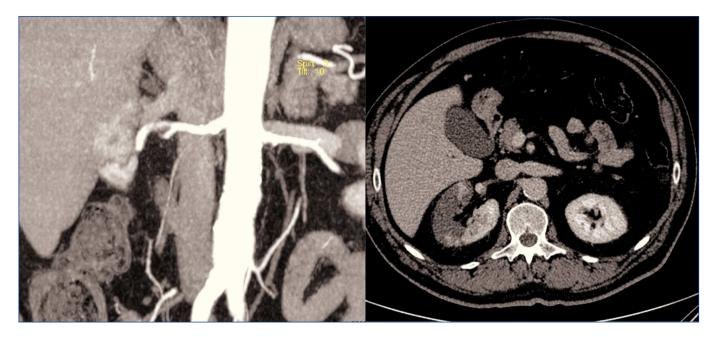

Figure 1. Different computed tomography views of the right renal infarction.

follow infarction of the anterior descending artery,9 while our patient had an occluded right coronary artery. At the present time, the option of fitting the patient with a defibrillator is being considered.

## **Conflicts of interest**

The authors affirm that they have no conflicts of interest related to the content of this article.

## **REFERENCES**

- 1. Hazanov N, Somin M, Attali M, Beilinson N, Thaler M, Mouallem M, et al. Acute renal embolism. Forty-four cases of renal infarction in patients with atrial fibrillation. Medicine (Baltimore) 2004;83:292.
- 2. Nasser NJ, Abadi S, Azzam ZS. Acute renal infarction from a cardiac thrombus. Nat Clin Pract Nephrol 2007;3:631.
- 3. Cosby RL, Miller PD, Schrier RW. Traumatic renal artery thrombosis. Am J Med 1986;81:890.
- 4. Stawicki SP, Rosenfeld JC, Weger N, Fields EL, Balshi JD. Spontaneous renal artery dissection: three cases and clinical algorithms. J Hum Hypertens 2006;20:710.
- Sastre A, Álvarez-Navascués R, Marín R. Renal infarction. Nefrologia 2007;27(4):522.
- 6. Mills NL, Everson CT, Hockmuth DR. Technical advances in the treatment of left ventricular aneurysm. Ann Thorac Surg 1993;55:792.
- 7. Cabin HS, Roberts WC. Left ventricular aneurysm, intraaneurysmal thrombus and systemic embolus in coronary heart disease. Chest 1980;77:586.

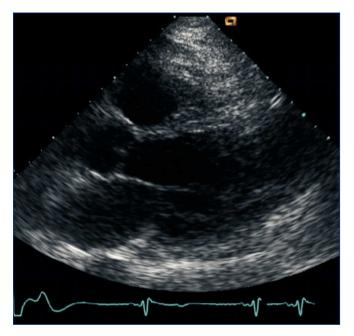

**Figure 2.** Echocardiogram showing the ventricular aneurysm.

- 8. Weinreich DJ, Burke JF, Pauletto FJ. Left ventricular mural thrombi complicating acute myocardial infarction. Long-term follow-up with serial echocardiography. Ann Intern Med 1984;100:789.
- Nagle RE, Williams DO. Proceedings: Natural history of ventricular aneurysm without surgical treatment. Br Heart J 1974;36:1037.

Sent to review: 4 Feb. 2012 | Accepted: 5 Feb. 2012