

An update for atypical haemolytic uraemic syndrome: diagnosis and treatment. A consensus document

Josep M. Campistol¹, Manuel Arias², Gema Ariceta³, Miguel Blasco¹, Mario Espinosa⁴, Josep M. Grinyó⁵, Manuel Praga⁶, Roser Torra⁷, Ramón Vilalta³, Santiago Rodríguez de Córdoba⁸

¹ Servicio de Nefrología. Hospital Clínic. Barcelona (Spain)

² Servicio de Nefrología. Hospital Universitario Marqués de Valdecilla. Santander (Spain)

³ Servicio de Nefrología Pediátrica. Hospital Universitari Materno-Infantil Vall d'Hebrón. Barcelona (Spain)

⁴ Servicio de Nefrología. Hospital Universitario Reina Sofía. Córdoba (Spain)

⁵ Servicio de Nefrología. Hospital Universitari de Bellvitge. Barcelona (Spain)

⁶ Servicio de Nefrología. Hospital Universitario 12 de Octubre. Madrid (Spain)

⁷ Enfermedades Renales Hereditarias. Fundació Puigvert. Barcelona (Spain)

⁸ Departamento de Medicina Celular y Molecular. Centro de Investigaciones Biológicas (CSIC). Madrid (Spain)

Nefrología 2013;33(1):27-45

doi:10.3265/Nefrologia.pre2012.Nov.11781

ABSTRACT

Haemolytic uraemic syndrome (HUS) is a clinical entity defined as the triad of nonimmune haemolytic anaemia, thrombocytopenia, and acute renal failure, in which the underlying lesions are mediated by systemic thrombotic microangiopathy (TMA). Atypical HUS (aHUS) is a sub-type of HUS in which the TMA phenomena are the consequence of decreased regulation of the alternative complement pathway on cell surfaces due to a genetic cause. aHUS is an extremely rare disease that, despite the administration of standard treatment with plasma therapy, often progresses to terminal chronic renal failure with a high associated rate of mortality. In recent years, research has established the key role that the complement system plays in the induction of endothelial damage in patients with aHUS, through the characterisation of multiple mutations and polymorphisms in the genes that code for certain complement factors. Eculizumab is a monoclonal antibody that inhibits the terminal fraction of the complement protein, blocking the formation of a cell membrane attack complex. In prospective studies in patients with aHUS, administering eculizumab produces a rapid and sustained interruption in the TMA process, with significant improvements in long-term renal function and an important decrease in the need for dialysis or plasma therapy. In this document, we review and bring up to date the important aspects of this disease, with special emphasis on how recent advancements in diagnostic and therapeutic processes can modify the treatment of patients with aHUS.

Keywords: Atypical haemolytic uraemic syndrome. Eculizumab. Complement. Thrombotic microangiopathy.

Correspondence: Josep M. Campistol

Servicio de Nefrología.

Hospital Clínic.

C/ Villarroel, 170. 08036 Barcelona. (Spain).

JMCAMPIS@clinic.ub.es

Actualización en síndrome hemolítico urémico atípico: diagnóstico y tratamiento. Documento de consenso

RESUMEN

El síndrome hemolítico urémico (SHU) es una entidad clínica definida por la tríada anemia hemolítica no inmune, trombocitopenia e insuficiencia renal aguda, en la que las lesiones subyacentes están mediadas por un proceso de microangiopatía trombótica (MAT) sistémica. El SHU atípico (SHUa) es un subtipo de SHU en el que los fenómenos de MAT son consecuencia de la pérdida de regulación de la vía alternativa del complemento sobre las superficies celulares de causa genética. El SHUa es una enfermedad ultra-rara que, pese al tratamiento estándar con terapia plasmática, frecuentemente evoluciona a la insuficiencia renal crónica terminal, con elevada mortalidad. En los últimos años, se ha establecido el papel clave que desempeña el sistema del complemento en la inducción de daño endotelial en los pacientes con SHUa, mediante la caracterización de múltiples mutaciones y polimorfismos en los genes que codifican determinados factores del complemento. Eculizumab es un anticuerpo monoclonal que inhibe la fracción terminal del complemento bloqueando la formación del complejo de ataque de membrana. En estudios prospectivos en pacientes con SHUa su administración ha demostrado la interrupción rápida y sostenida del proceso de MAT, con mejoras significativas de la función renal a largo plazo y con una reducción importante de la necesidad de diálisis o terapia plasmática. En el presente documento se revisan y actualizan los diversos aspectos de interés de esta enfermedad, con especial atención a cómo los recientes avances diagnósticos y terapéuticos pueden modificar el tratamiento de los pacientes con SHUa.

Palabras clave: Síndrome hemolítico urémico atípico. Eculizumab. Complemento. Microangiopatía trombótica.

INTRODUCTION

Haemolytic uraemic syndrome (HUS) is a clinical entity defined by the triad of non-immune haemolytic

microangiopathic anaemia, thrombocytopenia, and acute renal failure.¹ Histological damage from HUS is characterised by the appearance of systemic thrombotic microangiopathy (TMA), which primarily affects the renal blood vessels, producing thickening of the vessel wall, thrombosis, and obstruction of the vascular lumen. The majority of cases of HUS are caused by an enteric infection by shiga toxin-producing *Escherichia coli* (STEC) or other micro-organisms that produce verotoxin (VTEC), giving way to the so-called typical HUS or STEC (VTEC)-HUS. In a similar manner, TMA lesions and HUS can be secondary to other underlying diseases, drugs, certain types of organ transplants, or pregnancy. Rarely, HUS is produced as the consequence of deregulation of the alternative pathway for the complement system due to genetic abnormalities, which leads to endothelial damage and convey systemic TMA.² This type of HUS is known as atypical HUS (aHUS), constituting a severe disease associated with a poor prognosis and elevated mortality rates. The prognosis for aHUS is sombre despite recommendations for intensive treatment regimens with plasma therapy (PT) and life support measures. More than 50% of patients with aHUS die from this disease, require dialysis, or develop permanent kidney damage during the year following diagnosis.³

Recent advances in the characterisation of the genetic component of aHUS (including the identification of multiple mutations and polymorphisms in the genes that code for certain complement proteins) have led to the conclusion that the endothelial damage produced by the complement system is the critical factor in the pathophysiology of this disease, and the hypothesis that inhibition of the complement system is a viable treatment option in these patients. In 2011, the governing regulatory agencies of the United States and Europe approved the indication for eculizumab (Soliris®; Alexion Pharmaceuticals, Connecticut, USA),⁴ a humanised monoclonal antibody that inhibits the activation of C5 and blocks the generation of the proinflammatory anaphylotoxin C5a and the lytic pathway of the complement system (which produces cell lysis), for the treatment of aHUS.⁵ In prospective studies of patients with aHUS, eculizumab has been shown to effectively interrupt the process of TMA and its consequences, associated with significant long-term improvements in haematological parameters and renal function.^{6,9}

With the objective of elaborating updated diagnostic and treatment protocols for aHUS, a consensus conference was held on February 2 and 3 of 2012 in Barcelona, which brought together clinical and research experts in the field of TMA. Using the platform of the available scientific evidence and clinical experience, this conference discussed various aspects of interest of the disease, such as the aetiological classification of TMA, the pathophysiology of aHUS, and differential diagnosis, and recommendations were made for treating patients with aHUS. This article summarises the primary conclusions derived from this meeting.

AETIOLOGICAL CLASSIFICATION OF THROMBOTIC MICROANGIOPATHY

The term TMA defines a histological lesion found in the arterioles and capillaries that is characterised by thickening and inflammation of the vascular wall, detachment of endothelial cells, subendothelial widening due to the accumulation of proteins and cellular debris, and platelet thrombi that occlude the vascular lumen (Figure 1).¹ Two different clinical entities are characterised by primary TMA lesions, which have different causes and histopathological foundations: thrombocytopenic thrombotic purpura (TTP) and HUS.

Intravascular thrombosis in TTP is the consequence of a severe deficiency of metalloprotease activity of the ADAMTS13 (*A Disintegrin And Metalloproteinase with a ThromboSpondin type 1 motif, member 13*), a plasma enzyme responsible for fragmenting the ultra-long multimeres of the von Willebrand factor.¹⁰ This deficiency can be caused by genetic abnormalities or can be acquired through circulating IgG antibodies that block ADAMTS13 (especially in patients on treatment with anti-platelet medications).¹¹

Approximately 90% of cases of HUS are caused by an enteric infection by STEC from contaminated foods (typical HUS/STEC[VTEC]-HUS).² The shiga toxin exerts a direct damaging effect on the vascular endothelium, triggering multiple cellular and vascular phenomena that lead to the

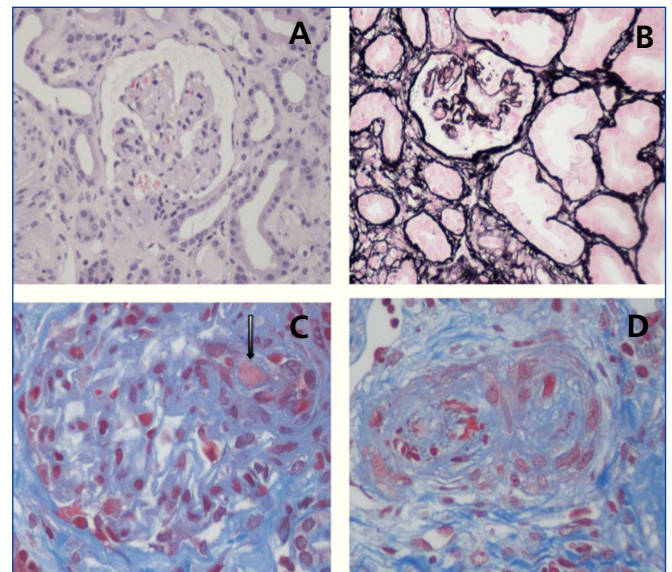

Figure 1. Renal histopathological lesions from haemolytic uraemic syndrome.

A. Ischaemic and retracted glomeruli; B. Mesangiolytic glomeruli; C. Thrombi in the glomerular capillaries (arrow); D. Artery occluded by platelet thrombi.

Photographs courtesy of Dr R. Ortega (Histopathology department of the Hospital Universitario Reina Sofía de Córdoba).

development of TMA.² The disease appears clinically in the form of abdominal pain and diarrhoea, with acute renal failure appearing after 4-10 days. The prognosis tends to be good: mortality is <5% and a complete clinical recovery is achieved in 80% of patients.^{12,13}

In contrast, aHUS is a disease in which the TMA phenomena are the consequence of a deregulation of the alternative complement pathway on cell surfaces. This alteration can be produced by mutations or polymorphisms that decrease the activity of complement regulating proteins, or that increase the function of activator proteins. In both cases, activation of the complement system (induced by a range of triggering factors) is not appropriately controlled, provoking endothelial damage and thrombosis. Of the more than 1000 patients with aHUS published in the medical literature, mutations have been detected in one or more complement proteins in 50%,^{14,21} although we cannot rule out that in the other cases there may have also been a genetic or environmental component involved that could have affected the abnormal complement system activity. In fact, it is notable that auto-antibodies against complement factor H (FH) are found in 5%-10% of patients with aHUS.²² In contrast to STEC-HUS, which tends to occur as a single event, aHUS is a chronic condition due to the genetic origins of the disease, and involves a poor prognosis. After the first episode of aHUS, mortality is 10%-15%, and 50% of patients will never recover renal function.^{3,14,15}

In addition to infection by STEC or genetic deregulation of the complement system, there are many other clinical entities and triggering factors that can be associated with the development of HUS or TTP (secondary TMA). In children, some cases are associated with methylmalonic aciduria²³ or, more frequently (5% of cases of HUS in children), with invasive infections by *Streptococcus pneumoniae* strains that produce the enzyme neuraminidase, which exposes the cryptoantigen T in the cell surface, thus producing TMA,²⁴ or by H1N1 virus infection.²⁵ In adults, cases of TMA have been described in association with human immunodeficiency virus (HIV) infection, certain types of cancer, drugs (chemotherapy agents, calcineurin inhibitors [cyclosporine and tacrolimus], mTOR [mammalian target of rapamycin; sirolimus, everolimus] inhibitors, vascular endothelial growth factor inhibitors, anti-platelet agents, and oral contraceptives, among others), malignant arterial hypertension, bone marrow and solid organ transplantation, pregnancy, and systemic diseases (systemic lupus erythematosus, scleroderma, and antiphospholipid syndrome).²⁶

Table 1 displays the proposed aetiological classification of TMA. In certain patients more than one aetiological factor responsible for the TMA lesion may coexist, producing a variety of clinical presentations. Recently, it has been shown that as many as 25% of patients with STEC-HUS, and 86% of patients with HUS secondary to pregnancy, may have mutations in complement system gene sequences,^{27,28} which

could signify that the underlying cause of these cases is in reality aHUS. In this context, Figure 2 represents the potential overlap that could occur between these two clinical entities. The primary motivation for discussion in this article is an update of aHUS mediated by altered complement regulation, and the following sections will refer exclusively to this entity.

ATYPICAL HAEMOLYTIC URAEMIC SYNDROME: CLINICAL ENTITY

Epidemiology

aHUS is considered to be an extremely rare disease. Very few sources of data are available regarding the incidence and prevalence of this condition, severely limiting our understanding of its true epidemiology. In the United States, aHUS is estimated to have an annual incidence rate of ~1-2 cases/million inhabitants.²⁹ In Europe, a recent international, multi-centre study reported an incidence of 0.11 cases/million inhabitants between the ages of 0 and 18 years. As regards prevalence, the EMA (European Medicines Agency) estimates approximately 3.3 patients/million inhabitants/year in individuals younger than 18 years of age, with lower rates in adults.

aHUS primarily affects children and young adults, although it can appear at any stage of life.^{14,15} The start of the disease is more common before the individual has reached 18 years of age (60% vs. 40%), and the sex distribution is similar (with a slight predominance in females when the disease appears later in life).^{14,16}

Clinical manifestations

The initial onset of this disease can be abrupt, although it may occur progressively in approximately 20% of patients (a matter of weeks or months), with sub-clinical anaemia, fluctuating thrombocytopenia, and conserved renal function.¹⁴ Symptoms are characterised by the triad of non-immune microangiopathic haemolytic anaemia, thrombocytopenia, and acute renal failure.¹ High levels of lactate dehydrogenase (LDH), undetectable haptoglobin levels, and schistocytes confirms the presence of intravascular haemolysis.³ Patients also develop haematuria, proteinuria, and/or acute renal failure (with or without oligoanuria). Arterial hypertension is a common finding, whether due to volume overload or vascular damage.¹

Although aHUS predominantly affects the renal vessels, the diffuse character of TMA phenomena leads to involvement of the microvasculature of other organ systems (the brain, heart, intestines, pancreas, and lungs),¹ which explains the common appearance of extra-renal symptoms.^{14,15} The most frequent of these symptoms are neurological (48%),³⁰ which

Table 1. Aetiological classification of thrombotic microangiopathies**TTP associated with genetic or immune abnormalities of ADAMTS13 (activity \leq 5%)**

- Genetic
- Antibodies (associated with ticlopidine and clopidogrel)

HUS associated with infections (STEC and STEC-like)

- HUS from STEC infection (VTEC) strain O157:H7 and other non-O157:H7 strains, *Shigella dysenteriae* type I
- HUS associated with *Streptococcus pneumoniae* infection (neuraminidase)

Atypical HUS associated with genetic abnormalities or immune system alterations of the complement system

- Mutations in *CFH*, *MCP*, *CFI*, *THBD*, *CFB* and *C3*
- Anti-CFH antibodies

Secondary TMA

- Pregnancy
 - HELLP syndrome
 - Postpartum
- Diseases
 - Systemic
 - SLE
 - Anti-phospholipid syndrome
 - Scleroderma
 - Other
 - HIV infection
 - Glomerulopathies
 - Malignant arterial hypertension
 - H1N1 infection (influenza A)
 - Cancer
 - Methylmalonic aciduria with homocysteinuria
- Treatments
 - Quinine
 - Mitomycin
 - Gemcitabine
 - Cisplatin
 - Ionising radiation
 - Interferon
 - VEGF and tyrosine kinase (sunitinib, imtinib, and dasatinib)
 - Ticlopidine and clopidogrel
 - Calcineurin inhibitors (cyclosporine, tacrolimus)
 - Sirolimus
 - Valaciclovir
 - Oral contraceptives
- Solid organ and bone marrow transplants

ADAMTS13: a disintegrin and metalloproteinase with a thrombospondin type 1 motif, member 13; *CFB*: complement factor B gene; *CFH*: complement factor H gene; *CFI*: complement factor I gene; HELLP: haemolysis, elevated liver enzymes, low platelet count; SLE: systemic lupus erythematosus; TMA: thrombotic microangiopathy; *MCP*: membrane cofactor protein; STEC: shiga toxin producing *Escherichia coli*; *THBD*: thrombomodulin gene; VEGF: vascular endothelial growth factors; HIV: human immunodeficiency virus; VTEC: verotoxin producing *Escherichia coli*.

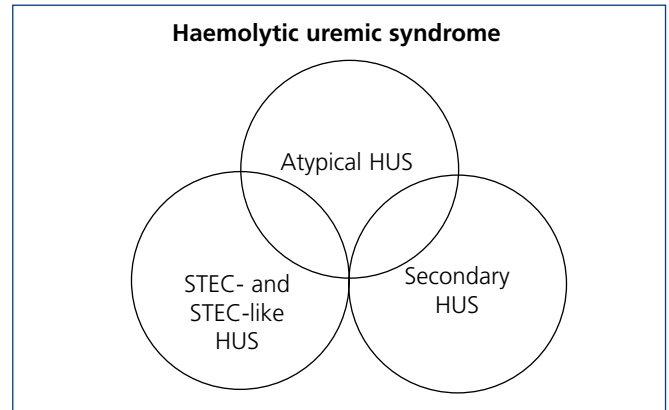

**Figure 2.** Representation of the clinical overlap of the different types of haemolytic uraemic syndrome. HUS: haemolytic uraemic syndrome; STEC: shiga toxin producing *Escherichia coli*.

can include irritability, somnolence, confusion, convulsions, encephalopathy, cerebrovascular accidents, hemiparesia, hemiplexia, and coma.^{1,15,30,31} Myocardial infarction has also been described in as many as 3% of patients with aHUS, and can cause sudden death.^{15,32} Cardiomyopathy, heart failure, and peripheral ischaemic heart disease have also been described,^{22,30,33,34} in addition to diarrhoea (30%) and other gastrointestinal symptoms (colitis, nausea and vomiting, and abdominal pain).^{15,22,31,35} The variability in symptoms presented is an impediment to performing a differential diagnosis in comparison with other sources of TMA.

Pathophysiology

The complement system, which is composed of numerous proteins in plasma and in the cellular membranes, is essential in the defence against infection, the processing of immune complexes, the antibody responses, and the elimination of cell remnants from apoptosis. The activation of the complement system through any of the known pathways (classical/lectin and alternative pathways) leads to the formation of multi-protein complexes with C3-convertase activity that cleaves C3, generating C3b (Figure 3). This molecule can bind covalently to the cell surfaces responsible for complement activation, facilitating phagocytosis by polymorphonuclear leukocytes and macrophages, and initiating the cell membrane attack complex that induces cellular lysis. In addition, C3b exponentially amplifies the activation of the complement system, promoting the formation of more C3-convertase.³⁶ In order to avoid complete consumption by the activation of the complement system as well as damage to untargeted tissues (C3b binds indiscriminately to both pathogenic cells and native somatic cells), a number regulatory proteins such as complement factor H (FH), membrane cofactor protein (*MCP*), and complement factor 1 (F1) act to dissociate the C3-convertase

and induce the degradation of C3b. As a consequence, under normal conditions, C3b is maintained at low levels, and when the complement system is activated, its deposition is limited to those structures responsible for the activation.

Multiple studies have reported that 40%-60% of patients with aHUS carry mutations in the complement system genes (complement factor H gene [CFH], membrane cofactor protein gene [MCP], complement factor B gene [CFB], and C3 gene [C3]),³⁷⁻⁴⁶ which are related to deregulation of the alternative pathway (Table 2). FH acts in the plasma controlling homeostasis of the complement

system, as well as avoiding damage to self cell surfaces. Mutations in the FH gene associated with aHUS cluster at the C-terminal region, which results in a decreased FH-mediated protection of cell surfaces against accidental damage produced through activation of the complement system, but does not affect complement regulation in the plasma.⁴⁷ One conclusion from the functional analyses performed with these FH mutants is that aHUS is the consequence of damage caused by the complement system due to the dysregulation of the complement activation on self cell surfaces. Functional analyses of mutations associated with aHUS found in other complement genes,

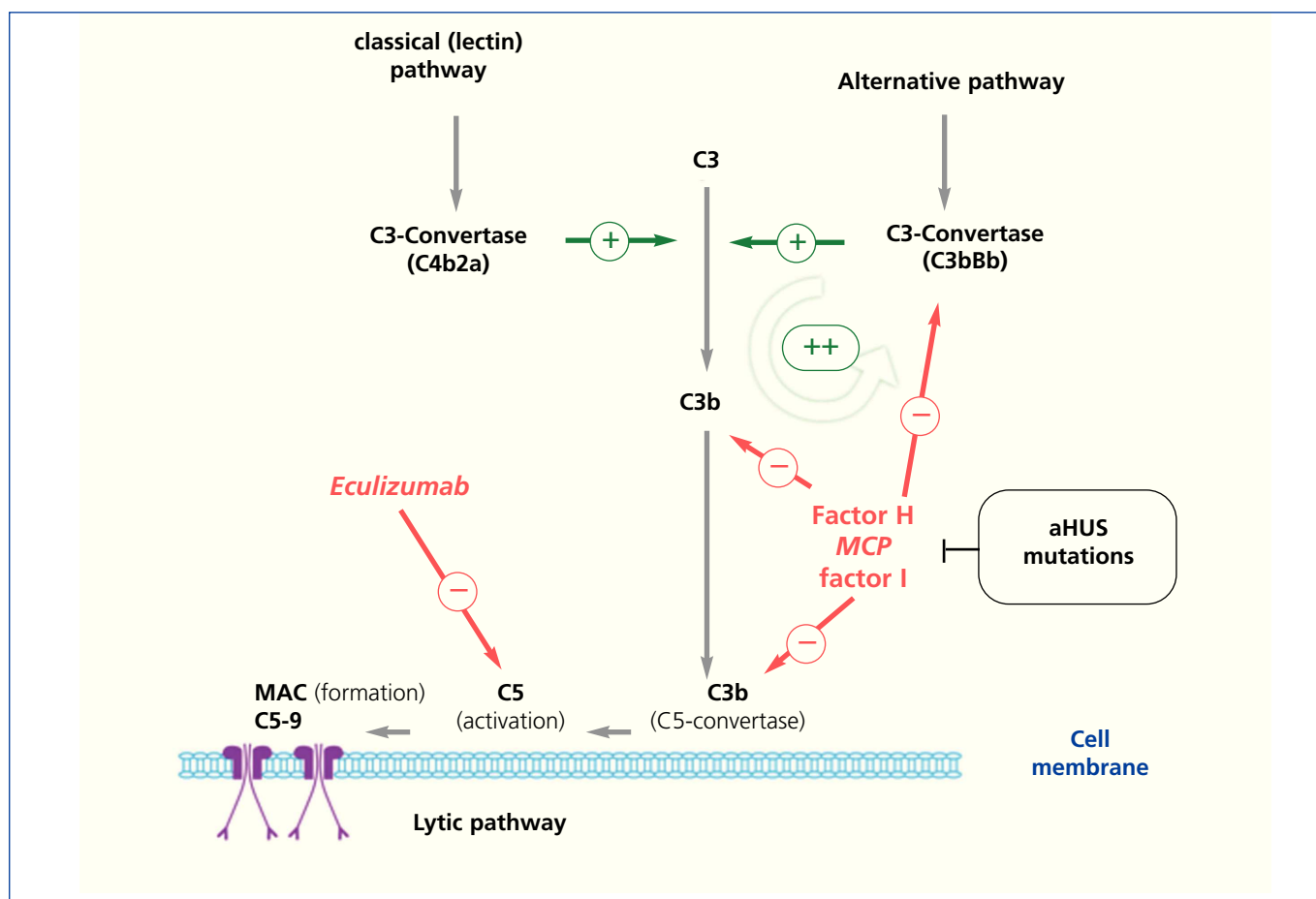

Figure 3. Complement dysregulation in atypical haemolytic uraemic syndrome.

Activation of the complement system by any of its three mechanisms (recognition of foreign antigens, alternative pathway, antibodies, classical pathway; or mannan polysaccharides (lectin pathway) leads to the deposition of large quantities of C3b on the activator cell membrane, which produces opsonisation and C5 activation (lytic pathway), which in turn produces the membrane attack complex and cell lysis. Activation of the complement system produces inflammation and recruitment of leukocytes. C3b production is the fundamental process in complement activation, and is also the best regulated. For the creation of C3b, unstable enzymatic complexes known as C3-convertases are needed, which catalyse the rupture of C3 to create C3b. C3b, in turn, is capable of forming more C3-convertase through the alternative pathway (C3bBb), thus amplifying the initial activation. The production of C3b is regulated at two levels: dissociation of C3-convertase, and proteolytic inactivation of C3b and C4b. Several regulatory proteins in the plasma and cell membrane carry out this regulatory activity. Among these, factor H, MCP, and factor I play key roles in the dissociation of alternative pathway C3-convertase (C3bBb) and the proteolytic degradation of C3b. Mutations in these genes observed in patients with aHUS interfere with this regulatory function of the activation of the alternative pathway. MAC: membrane attack complex; MCP: membrane cofactor protein gene; aHUS: atypical haemolytic uraemic syndrome.

Table 2. Risk factors for atypical haemolytic uraemic syndrome^a**Mutations**

- Loss of function
 - CFH* (~13%)
 - MCP* (~11%)
 - CFI* (~10%)
 - THBD* (~4%)
- Gain of function
 - C3* (~4%)
 - CFB* (~3%)

Polymorphisms

- Increased risk
 - CFH*: c.-332C>T; c.2016A>G (p.Gln672Gln); c.2808G>T (p.Glu936Asp)
 - MCP*: c.-652A>G; c.-366A>G; c.989-78G>A; *897T>C
- Protection conferred
 - CFH*: c.184G>A (p.Val62Ile)

Auto-antibodies

- Anti-FH (~5%)

Environmental factors

- Infections
- Immunosuppressants
- Oral contraceptives
- Anti-cancer drugs

Anti-FH: anti-complement factor H antibody; *CFB*: complement factor B gene; *CFH*: complement factor H gene; *CFI*: complement factor I gene; *MCP*: membrane cofactor protein gene; aHUS: atypical haemolytic uraemic syndrome; *THBD*: thrombomodulin gene.

^aMultiple hits theory. aHUS is a complex disease that normally involves the combination of multiple genetic and environmental risk factors. It is not uncommon that patients will have more than one mutation in the genes coding for complement factors, or a combination of mutations with risk-associated polymorphisms. The concurrence of one mutation with others, with risk-associated polymorphisms, with auto-antibodies, or with triggering environmental factors, explains the incomplete penetrance of aHUS, as well as the differences in its presentation and progression, in patients with mutations to complement genes.

such as *MCP*, *CFI*, *CFB*, and *C3*, have confirmed the hypotheses anticipated in the studies with FH mutants, demonstrating, in addition, that dysregulation of complement on cell surfaces in aHUS may be due to decreased activity of the regulatory proteins or to an abnormally high activity of the C3-convertase. In this context, whereas mutations in FH, MCP, FI, and thrombomodulin (THBD) incapacitate these proteins from being able to carry out their regulatory function, mutations in complement factor B (FB) or in C3 result in a more active C3-convertase.

Anti-FH auto-antibodies directed towards the C-terminal region are found in 5%-10% of all patients with aHUS, with similar consequences to those produced by FH mutations.^{48,49} The role of these mutations in the pathogenesis of aHUS is not completely understood, but it appears to be associated with both the onset and the recurrences of disease. Antibody titres decrease with time, and should be measured at the first indication of aHUS.

Penetrance of aHUS in carriers of mutations in the complement genes is approximately 50%. It is common that in families with complement mutations only some carriers develop aHUS, with variable clinical presentations. There is also a wide range of clinical heterogeneity between unrelated patients with the same mutation. This suggests that additional genetic and environmental factors must exist that modulate the development and progression of this disease. The search for additional mutations to genes in complement genes in patients with aHUS along with case-control association studies that using genetic polymorphisms in candidate genes or genetic markers distributed throughout the whole human genome have demonstrated that certain variants (polymorphisms) in the genes *CFH* and *MCP* modulate the presence and severity of this disease (Table 2).^{41,50,51} These observations, along with the fact that as many as 10% of patients with aHUS have mutations in more than one complement gene, indicates that the coincidence of different genetic risk factors is a determining factor in the development of aHUS (multiple hits theory).⁵¹

In addition to these genetic abnormalities, the onset of aHUS involves the participation of triggering environmental factors. The aforementioned mutations predispose the patient to disease, hampering adequate regulation of the complement system on cell surfaces in a situation that affects the microvasculature system. Infectious diseases can trigger aHUS in 50%-80% of patients,^{14,15,33} especially diseases of the upper respiratory tract (H1N1 virus). Diarrhoea from gastroenteritis may precede aHUS in as many as 30% of cases (including STEC diarrhoea^{14,15,22}). In women, pregnancy can also be a triggering factor for aHUS.^{15,28}

Prognosis

Table 3 displays the clinical evolution of patients with aHUS based on the type of mutation involved. In general, patients with FH and C3 mutations have a worse prognosis during the episode of aHUS and following months, with rates of mortality and terminal chronic renal failure (TCRF) or recurrence of 50%-70% and 50%, respectively. On the other hand, only 0.6% of patients with *MCP* mutations dies or develops TCRF, although the risk of recurrence is greater. Three out of four patients with FH, C3, or FB mutations die or develop TCRF.¹

Table 3. Clinical characteristics of patients with atypical haemolytic uraemic syndrome based on complement abnormality

Gen	Risk of death or TCRF in the first episode or one year after	Risk of recurrence	Risk of death or TCRF after 3-5 years	Risk of recurrence after kidney transplant
<i>CFH</i>	50-70%	50%	75%	75-90%
<i>CFI</i>	50%	10-30%	50-60%	45-80%
<i>MCP</i>	0-6%	70-90%	6-38% ^a	< 20%
<i>C3</i>	60%	50%	75%	40-70%
<i>CFB</i>	50%	3/3 not with TCRF	75%	100%
<i>THBD</i>	50%	30%	54% ^a	1 patient
Anti-FH	30-40%	40-60%	35-60% ^a	Greater with elevated antibody levels

Anti-FH: anti-complement factor H antibodies; *CFB*: complement factor B gene; *CFH*: complement factor H gene; *CFI*: complement factor I gene; TCRF: terminal chronic renal failure; *MCP*: membrane cofactor protein gene; *THBD*: thrombomodulin gene.

^a Data for TCRF.

Adapted from Loirat.¹

Recurrence of atypical haemolytic uraemic syndrome after kidney transplantation

The results of kidney transplants (KT) in patients with TCRF caused by aHUS have been limited historically by the high percentage of post-transplant recurrence of disease (~50%; graft loss rate: 80%-90%^{52,53}), although results vary based on the type of mutation present. FH mutations are associated with a greater risk of recurrence or graft loss following KT (75%-90%), and high levels of risk are also associated with C3 and FI mutations (40%-80%; Table 3).^{15,35,40,54} Until now, very few transplants have been attempted in patients with FB mutations, but all cases that have been reported to date have involved recurrence of aHUS and graft loss.^{41,55} In general, the plasma complement factors involved in aHUS are primarily synthesised by the liver, and so patients with mutations to complement genes that code for these factors continue to be susceptible to aHUS after KT, since the dysfunctional factors continue to be produced. On the other hand, *MCP* is a transmembrane protein primarily produced by the kidney, and so a KT may correct the deficit by producing unaltered *MCP* in the new kidney. More than 80% of patients with *MCP* mutations do not develop recurrent aHUS after KT, with a similar long-term survival rate to that of patients who receive transplants for other reasons.^{33,52,53} The risk of post-transplant recurrence in patients with *THBD*⁵⁶ or anti-FH antibody mutations is not well understood, although in the case of FH antibodies, it appears that recurrence is related to persistently high antibody levels.^{22,57}

DIAGNOSIS OF ATYPICAL HAEMOLYTIC URAEMIC SYNDROME

Figure 4 and Table 4 display the algorithm for the differential diagnosis of TMA and the biological tests

recommended to be performed in patients with a suspected diagnosis of aHUS.² Due to the rapid and severe progression of TMA, the diagnostic process must first involve an immediate phase (first 24 hours) that involves identifying the syndrome responsible and instating initial support measures, followed by a second phase of aetiological diagnosis.

In patients with TMA, laboratory results indicate the presence of thrombocytopenia (platelets <150 000mm³ or decrease of >25% since initial level³) and microangiopathic haemolysis (haemoglobin <10mg/dl with a negative direct Coombs test result [although some patients with HUS related to pneumococcal infection may have a positive direct Coombs test result],²⁴ elevated LDH, decreased haptoglobin levels, reticulocytosis, and schistocytes^{3,56}). Although it is possible to detect schistocytes in the majority of patients with kidney disease, preeclampsia, and mechanical valves, a number of schistocytes >1% is diagnostic of TMA when in the absence of another known cause.⁵⁸

Elevated serum creatinine levels, low glomerular filtration rates (GFR), proteinuria, or haematuria would be indicative of renal dysfunction.^{3,14,54} In paediatric patients, a renal biopsy is not needed for diagnosis. A renal biopsy is usually indicated in adult patients in the case of acute renal failure in order to establish the aetiology of the disease, rule out other processes, and evaluate prognosis, although the indications for biopsy should be individually evaluated in patients suspected of TMA due to a risk of bleeding.

A complete clinical history is imperative, including family history, triggering factors, and an exhaustive physical examination. Contrary to medical opinion several years ago, it is currently held that the signs and symptoms for different types of TMA are not specific to each individual form, and so a differential diagnosis is not feasible.¹ Traditionally, the

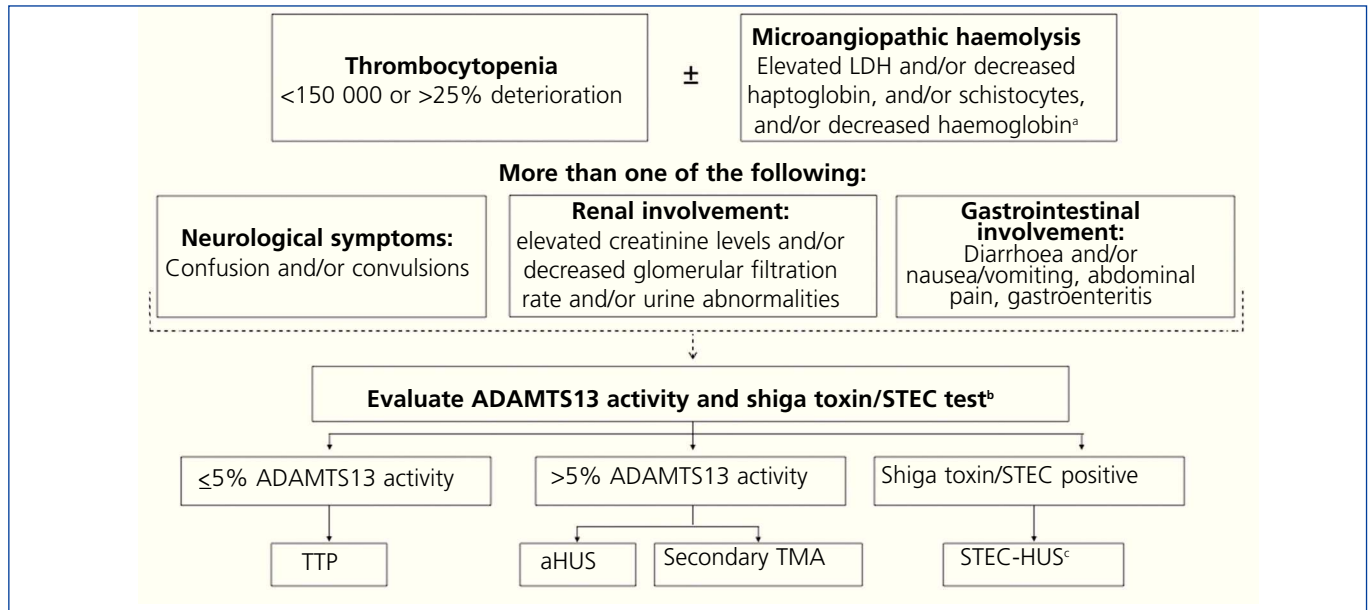

Figure 4. Algorithm for the differential diagnosis of primary thrombotic microangiopathy.

ADAMTS13: a disintegrin and metalloproteinase with a thrombospondin type 1 motif, member 13; LDH: lactate dehydrogenase; TMA: thrombotic microangiopathy; TTP: thrombotic thrombocytopenic purpura; HUS: haemolytic uraemic syndrome; aHUS: atypical haemolytic uraemic syndrome; STEC: shiga toxin producing *Escherichia coli*.

^a Negative direct Coombs test; ^b The shiga toxin test/STEC is indicated when the patient has a history of digestive system involvement or gastrointestinal symptoms; ^c Rarely, in some patients with aHUS, STEC infection can trigger the underlying disease.

Table 4. Tests recommended for the diagnosis of atypical haemolytic uraemic syndrome.

STEC infection	Faecal sample (diarrhoea) or rectal swab: STEC cultures (MacConkey for <i>E. coli</i> O157:H7); PCR for Stx genes O157:H7 and other serotypes, and other virulent characteristics; ELISA and/or Vero cell tissue culture assay for Stx serum: anti-LPS antibodies for prevalent serotypes
Pneumococcus infection	Bacterial culture (generally) of sterile body fluids: DAT (Coombs test), viral test (respiratory), chest x-ray (pleural effusion as a characteristic of most cases), cytochemistry, and LCR culture in cases secondary to meningitis caused by a pneumococcus.
Altered regulation of the complement system	C3, C4 (plasma/serum), AH50 FH, FI, FB (plasma/serum) Anti-FH auto-antibodies Expression of superficial MCP on leukocytes (poly- or mononuclear leukocytes using FACS test) Mutation analysis for FH, FI, MCP, C3, FB ± THBD
ADAMTS13 deficiency (acquired or hereditary)	Plasma activity of ADAMTS13 or dose (ELISA) ± inhibitor
Cobalamin metabolism: methylmalonic aciduria	Amino acid chromatography in plasma/urine samples (hyperhomocysteinemia, hypomethioninemia, homocysteinuria); organic acid chromatography in urine samples (methylmalonic aciduria) Mutation analysis for the gene MMACHC
HIV	Serology, viral load (PCR)
H1N1 virus	Culture and PCR
Pregnancy, HELLP syndrome	Pregnancy test, liver enzyme levels. Analysis same as lines 3 and 4
Other	Anti-nuclear antibodies, lupus anticoagulants, and anti-phospholipid antibodies

ADAMTS13: a disintegrin and metalloproteinase with a thrombospondin type 1 motif, member 13; DAT: direct antiglobulin test; ELISA: enzyme-linked immunosorption assay; FACS: fluorescence activated cell sorting; FB: complement factor B; FH: complement factor H; FI: complement factor I; HELLP: haemolysis, elevated liver enzymes, low platelet count; CSF: cerebrospinal fluid; MCP: membrane cofactor protein; PCR: polymerase chain reaction; STEC: shiga toxin producing *Escherichia coli*; THBD: thrombomodulin; HIV: human immunodeficiency virus.

Adapted from Loirat.²

distinction between HUS and TTP was based on clinical criteria, considering HUS to be an entity with predominately renal involvement, and TTP as primarily affecting the neurological system. However, it has been shown that 50% of patients with TTP have renal dysfunction, and 50% of patients with aHUS have neurological alterations.^{30,59} It is also impossible to use clinical symptoms to differentiate between STEC-HUS and aHUS, since as many as 30% of patients with aHUS first experience symptoms of gastroenteritis¹⁵ or diarrhoea,³⁵ characteristic symptoms of STEC-HUS.

Detection of shiga toxin or positive STEC cultures in patients with TMA is diagnostic of STEC-HUS,²⁷ whereas the diagnosis of TTP requires a direct demonstration that plasma activity of ADAMTS13 is $\leq 5\%$.⁶⁰ In all other cases, the diagnosis should be orientated towards aHUS,⁶⁰ requiring additional tests to rule out secondary forms of TMA.

TREATMENT FOR ATYPICAL HAEMOLYTIC URAEMIC SYNDROME

Plasma therapy

The two modalities of plasma therapy are plasma infusion (PI) and plasma exchange (PE). PI involves viro-inactive, non-native, fresh frozen plasma (FFP) with functional complement regulators.⁶¹ In PE, the patient receives FFP to replace the native plasma with aHUS, which implies the administration of not only elevated levels of functional complement regulatory proteins, but also the elimination of dysfunctional endogenous soluble complement inhibitors, with a lower risk of volume overload. In addition, PE purifies the blood of anti-FH antibodies and the possible presence of inflammatory/thrombogenic factors that participate in producing endothelial damage and platelet hyper-aggregation. Traditionally, the treatment of choice recommended for episodes of aHUS consisted of early and intensive PE at high volumes and a variable frequency based on disease activity, whereas PI tends to be ineffective, except for in the few patients with complete deficit of FH.⁶² In general, PT is not considered to be effective in patients with *MCP* mutations, since this is a non-circulating protein anchored in the cell membrane, and virtually all of these patients go into remission after the episode of aHUS, regardless of the use of PT.¹⁵

Although information from prospective clinical trials is not available, PT has been empirically the treatment of choice for aHUS for several years, after observing more than three decades ago that this treatment decreases mortality rates in patients with HUS-TTP. Table 5 presents the results of the largest international registry of PT in patients with aHUS (International Registry of Recurrent and Familial HUS/TTP), which included 273 patients diagnosed between 1996 and 2007.¹⁵ In this registry, the rates of complete haematological

and renal recovery in patients treated with PT were generally lower than 50% (with the exception of patients with THBD and *MCP* mutations), and these rates were especially low in patients with FH and FI mutations (5% and 12.5%).¹⁵ Mortality and progression of TCRF are globally high, occurring in 3 out of 4 patients with FI mutations. Certain observations indicate that early and intensive PE is essential for salvaging patients from aHUS, and maintenance of this type of treatment can prevent disease recurrence and TCRF,^{14,61} but we still have yet to establish the most effective treatment regimen, nor do we fully understand the long-term impacts of this type of therapy on renal function.

In patients with anti-FH antibodies, it has been shown that concomitant immunosuppressant treatment along with PT can improve results.^{22,63,64} In these cases, an elevated antibody titre is correlated with a greater risk of recurrence and renal sequelae.²²

The appearance of anaphylactic reactions to FFP, hypervolemia, hypertension, heart failure, and hyperproteinaemia are potential complications of PI. The primary complications that arise due to PE are venous access obstruction (6%), hypotension (5%), and allergy (4%),⁶⁵ and these are most common in paediatric patients.⁶⁵

Eculizumab

Eculizumab is an IgG_{2/4k} humanised monoclonal antibody that binds to complement C5 proteins with great affinity, blocking its excision into C5a and C5b and impeding the production of the C5b-9 terminal complement complex (membrane attack complex) (Figure 3).⁵ In aHUS, deregulation of the alternative complement pathway leads to uncontrolled activation of this process, provoking damage to endogenous structures through the formation of membrane attack complexes. In this sense, blocking the terminal complement complex with eculizumab quickly and sustainably diminishes this activity, and in many cases of patients with aHUS that receive this treatment, a good clinical response to the drug has been reported (Table 6).^{31,35,54,66-84}

The efficacy and safety of eculizumab as a treatment for aHUS was evaluated recently in two phase II prospective, multi-centre, controlled, open clinical studies of 26 weeks duration, carried out in patients ≥ 12 years of age and with primary or recurrent (post-KT) disease.^{85,86} One included 17 patients resistant to PT (≥ 4 sessions/week) (Study C08-002)⁸⁵ and one included 20 patients on chronic plasma treatment (≥ 8 weeks) (study C08-003).⁸⁶ The most common mutations in this sample were related to FH (15 patients) and FI.⁸ Three patients had *MCP* mutations, three had C3, and one had FB. We found anti-FH antibodies in 4 patients and no genetic abnormalities were observed in 10 patients. In both studies,

Table 5. Prognosis of patients with atypical haemolytic uraemic syndrome treated with plasma infusion or plasma exchange

	Remission	Death or terminal renal failure
<i>CFH</i>	63% (complete: 5%; partial: 58%)	37%
<i>CFI</i>	25% (complete: 12,5%; partial: 12,5%)	75%
<i>C3</i>	57% (complete: 43%; partial: 14%)	43%
<i>THBD</i>	88% (complete: 62%; partial: 25%)	13%
Anti-FH antibodies	75% (complete: 25%; partial: 50%)	na
<i>MCP</i>	97% of treated patients (complete: 90%; partial: 7%) and 100% of non-treated patients	na

Complete remission: normalisation of haematological parameters and renal function. Partial remission: normalisation of haematological parameters and sequelae of kidney issues.

Anti-FH: anti-complement factor H antibodies; *CFH*: complement factor H gene; *CFI*: complement factor I gene; *MCP*: membrane cofactor protein gene; na: not available; *THBD*: thrombomodulin gene.

Adapted from Noris.¹⁵

the response to eculizumab was similar between patients with mutations and/or anti-FH antibodies and those with no genetic abnormalities. The response was also similar regardless of the type of mutation identified. After 6 months of treatment with eculizumab, rates of haematological normalisation (≥ 2 consecutive normal measurements of platelets and LDH) reached 76% in resistant cases and 90% of chronic cases. The rates of patients free from TMA events (no reduction in platelets $>25\%$; with no need for PT or new dialysis sessions) were 88% and 80%, accompanied by a significant reduction in the rate of daily interventions for TMA (PE or PI sessions or new dialysis sessions) from baseline values of 6 and 1.5, respectively, to 0 ($P < .0001$). At the end of the follow-up period, GFR had increased significantly for both patient groups (resistant patients: $+31 \text{ ml/min/1.73m}^2$; $P = .0001$; chronic patients: $+6.1 \text{ ml/min/1.73m}^2$; $P = .0003$), and 80% of resistant patients who were on dialysis at the start of treatment (4 out of 5) were able to exit dialysis by the end of the treatment period. We also observed that patients who started treatment with eculizumab during the first 10 days following the diagnosis of aHUS exhibited a greater increase in GFR than those who started treatment after 2-4 months ($+59 \text{ ml/min/1.73m}^2$ vs. $+7 \text{ ml/min/1.73m}^2$; $P = .03$). In extended studies (62-64 weeks mean follow-up period), the improvement in renal function was maintained.⁶⁻⁹ After one year of eculizumab treatment, proteinuria levels were significantly lower than baseline values ($P = .05$). Adverse side effects were observed in 19 patients, including 4 severe adverse effects (peritonitis, influenza infection, venous disorder, and severe hypertension). Due to its mechanism of action, eculizumab increases the risk of infection by *Neisseria meningitidis*, which prompted to vaccination of all patients against *Neisseria* (tetraivalent vaccine) before starting

treatment or antibiotic prophylaxis, with no cases of meningitis produced. Survival was 100% in both studies.

Another retrospective study involved 19 paediatric patients treated in clinical practice with eculizumab for a mean 28 weeks.^{4,11} In this study, 89% of patients obtained normal platelet levels and 68% were free of TMA events. The rate of interventions for TMA was reduced from $\sim 3/\text{patient/week}$ to 0. Mean GFR increased by $\geq 15 \text{ ml/min/1.73m}^2$ in 47% of patients, and the need for dialysis was eliminated in 50% of patients. The most common adverse effects of treatment were pyrexia (47%), diarrhoea (32%), and upper respiratory tract infections (32%).

Based on these results, the FDA (Food and Drug Administration) and the EMA approved in the United States and Europe, respectively, the indication for eculizumab in the treatment of aHUS.⁴ The recent availability of this drug in Spain has offered the possibility of substantially improving the management of patients with aHUS, since the approved indication authorises its use as a primary treatment. Here, we present the recommendations for treating aHUS as compiled by the authors of this document based on the available evidence and pertinent clinical experience.

RECOMMENDATIONS FOR THE MANAGEMENT OF ATYPICAL HAEMOLYTIC URAEMIC SYNDROME

Treatment recommendations

Considering the technical difficulties involved in administering PT to paediatric patients (due to body size), as

Table 6. Cases published of patients with atypical haemolytic uraemic syndrome who received eculizumab

PATIENTS WITH aHUS IN NATIVE KIDNEYS						
Reference	Mutation	Response to plasma therapy	Baseline serum creatinine, $\mu\text{mol/l}$	Patient evolution	Last serum creatinine value, $\mu\text{mol/l}$	
(66, 76)	Not identified	Resistant to plasma exchange	265	Remission after 3 years	35	
(77)	CFH	Partially responsive to plasma exchange	80	Remission after 10 weeks	26	
(78) ^a	Not identified	Resistant to plasma exchange	690	Recurrence after 2 weeks	Terminal renal failure	
(79) ^a	Not identified	Resistant to plasma exchange	~310	Recurrence after 2 weeks	Terminal renal failure	
(80)	CFH S1191L V1197A	Resistant to plasma infusion	108	Remission after 15 months	44	
(81)	CFI p.A258T	Resistant to plasma exchange	610	Remission after 7 months	230	
(31, 82) ^b	Not identified	No plasma therapy administered	600	Remission after 6 months	125	
(67)	CFH C611Y	Intolerance to plasma exchange	~230	Remission after 24 months	~100	
(99)	Not identified	Resistant to plasma exchange	~325 (dialysis)	Remission after 9 months	~80	
(100)	CFH	Resistant to plasma exchange	~310 (dialysis)	Remission after 18 months	~75	
(101)	MCP c.286+1G>C	Resistant to plasma exchange	Dialysis	Normalised haematological parameters. Irreversible renal damage impeded recovery of renal function	Terminal renal failure	
(102)	Not identified	Resistant to plasma infusion	Continuous haemodiafiltration	Remission after one year	18	
(84)	CFH 3355 G>a; Asp1119Asn; SCR19; SCR19	Resistant to plasma exchange	(dialysis)	Remission >2.5 years	26.5	
TRANSPLANTED RENAL PATIENTS						
Preventative use of eculizumab						
Reference	Mutation	Prior transplants (number)	Response to plasma therapy	Baseline serum creatinine measurement, $\mu\text{mol/L}$	Patient evolution	Last serum creatinine measurement, $\mu\text{mol/l}$
(72)	CFH W1183C	No	Responsive to plasma exchange	~45	No recurrence	44
(73)	CFH E1198stop	No	No plasma therapy administered	Dialysis	No recurrence	Normal
(74)	CFH:CFHR1 hybrid gene	No	Responsive to plasma exchange	Dialysis	No recurrence	80
(89)	CFH:CFHR1 hybrid gene	No	Responsive to plasma exchange	Dialysis	No recurrence	Normal
Use of eculizumab to treat post-transplant recurrence of aHUS						
(68) ^a	CFH Y475S	Yes (1)	Resistant to plasma exchange	132	Graft loss	ne
(68) ^a	CFH Y475S	Yes (1)	Resistant to plasma exchange	132	Graft loss	ne
(69, 83)	C3 R570Q	Yes (1)	Responsive to plasma exchange	320	2 recurrences in cases of delayed administration of eculizumab	230

Continues on next page >>

Continues table 6. Cases published of patients with atypical haemolytic uraemic syndrome who received eculizumab.

(70)	Not specified	No	Resistant to plasma exchange	323	Remission	238
(71)	CFH S1191L	Yes (2)	Intolerance to plasma exchange	131	Remission	130
(103) ^a	Not identified	No	Resistant to plasma exchange	415	Graft loss	na
(35)	CFH	Yes (1)	Resistant to plasma exchange	500	Remission	62
(54)	C3 R570W	Yes (2)	Partially responsive to plasma exchange	220	Remission	115
(75)	CFH E3514Stop	No	Partially responsive to plasma exchange	565 (dialysis)	Remission	229
(104)	Not identified	Yes (1)	Resistant to plasma exchange	449 (dialysis)	Recurrence 5 months after suspension of eculizumab. Graft loss	na

^a Received one single dose of eculizumab. ^b Reduced levels of eculizumab.

CFH: complement factor H gene; CFHR1: complement factor H-related protein 1 gene; CFI: complement factor I gene; na: not specified; HUS: haemolytic uraemic syndrome; aHUS: atypical haemolytic uraemic syndrome.

well as the potential complications that arise from this strategy, the early use of eculizumab in this population is especially highly indicated, thus avoiding the need for PE. As such, given a suspicion of aHUS in a paediatric patient, it is recommended to provide early treatment with eculizumab as the first choice (Figure 5). In adult patients with the suspicion of aHUS, early eculizumab is also recommended. In the case that the start of this treatment might be delayed, early and intensive PE should be administered until eculizumab is an available option.⁶²

Prior to this point, it is necessary to first vaccinate all patients against *Neisseria meningitidis* (preferably with

conjugated tetravalent vaccines against serotypes A, C, Y, and W135). In the case that treatment with eculizumab cannot be delayed until obtaining proper vaccination, treatment can still be started along with antibiotic prophylaxis⁴ against *Neisseria meningitidis* based on the protocol at each hospital. Considering the more elevated rate of invasive infection by meningococci in paediatric patients, as well as the absence of protection against serotype B infections (which is the most prevalent type due to the systematic vaccination of the other serotypes), these patients should be maintained on antibiotic prophylaxis with penicillin or amoxicillin to accompany

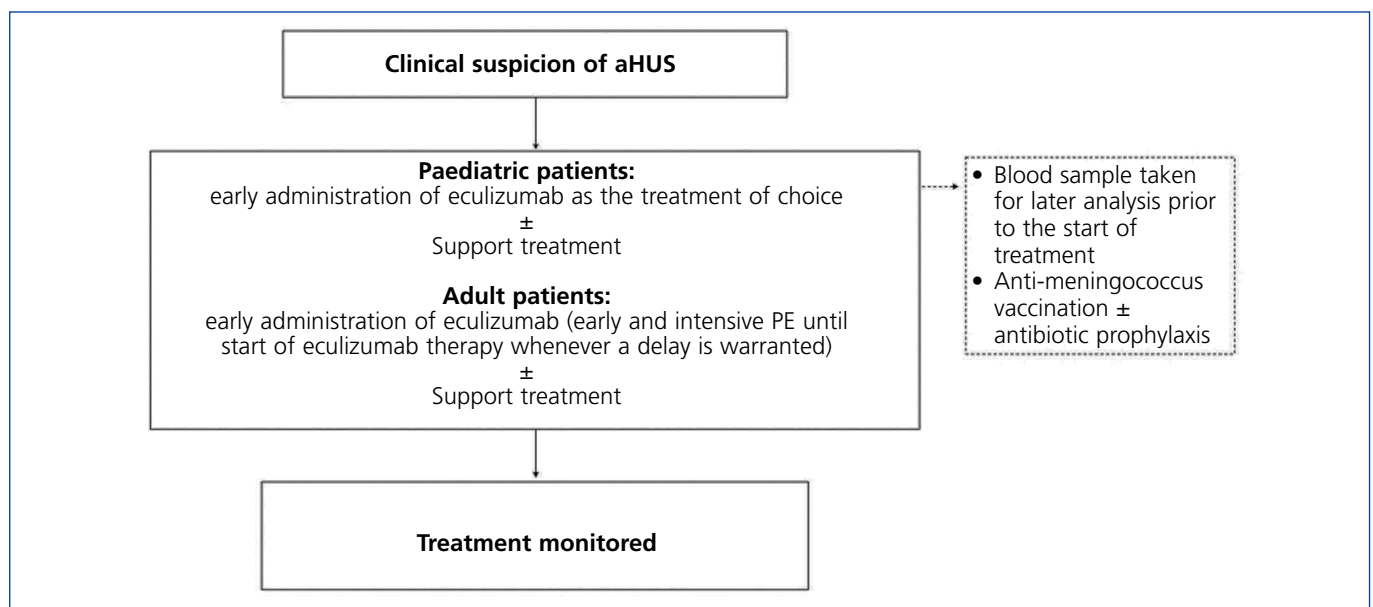

Figure 5. Treatment for atypical haemolytic uraemic syndrome. PE: plasma exchange; aHUS: atypical haemolytic uraemic syndrome.

eculizumab.² In adult patients, antibiotic prophylaxis should be maintained throughout the duration of treatment with eculizumab as based on the attending physician's judgement and patient characteristics. In paediatric patients, vaccination against *Haemophilus influenzae* and pneumococci is also necessary, along with strict adherence to local guidelines regarding obligatory vaccinations for each age group.

When patients exhibit a positive response to eculizumab, treatment should be extended (chronic) as advised by the drug technical data sheet.⁴ It is currently impossible to provide recommendations regarding the most appropriate duration of treatment, although as our experience with this drug continues to develop, we may be able to evaluate the possibility of treatment removal in certain low-risk patients

on an individual basis. In patients with clinical indications requiring the removal of treatment, subsequent care must include close monitoring for at least 12 weeks in order to detect possible abnormalities suggestive of TMA.⁴ In these cases, patients should be evaluated for reintroduction to eculizumab and/or treatment with PE.⁴

When considering the application of PT in patients with aHUS, PE with FFP should be preferentially evaluated (1.5 per volume plasma [60–75ml/kg] per session). Sessions should continue until platelet levels have normalised, haemolysis has stopped, and a sustained improvement in renal function has been observed for several days. Later, 5 sessions per week should be administered during the following 2 weeks, followed by another two weeks of 3 sessions per week and an individualised assessment for considering the appropriateness of continued treatment.^{2,62}

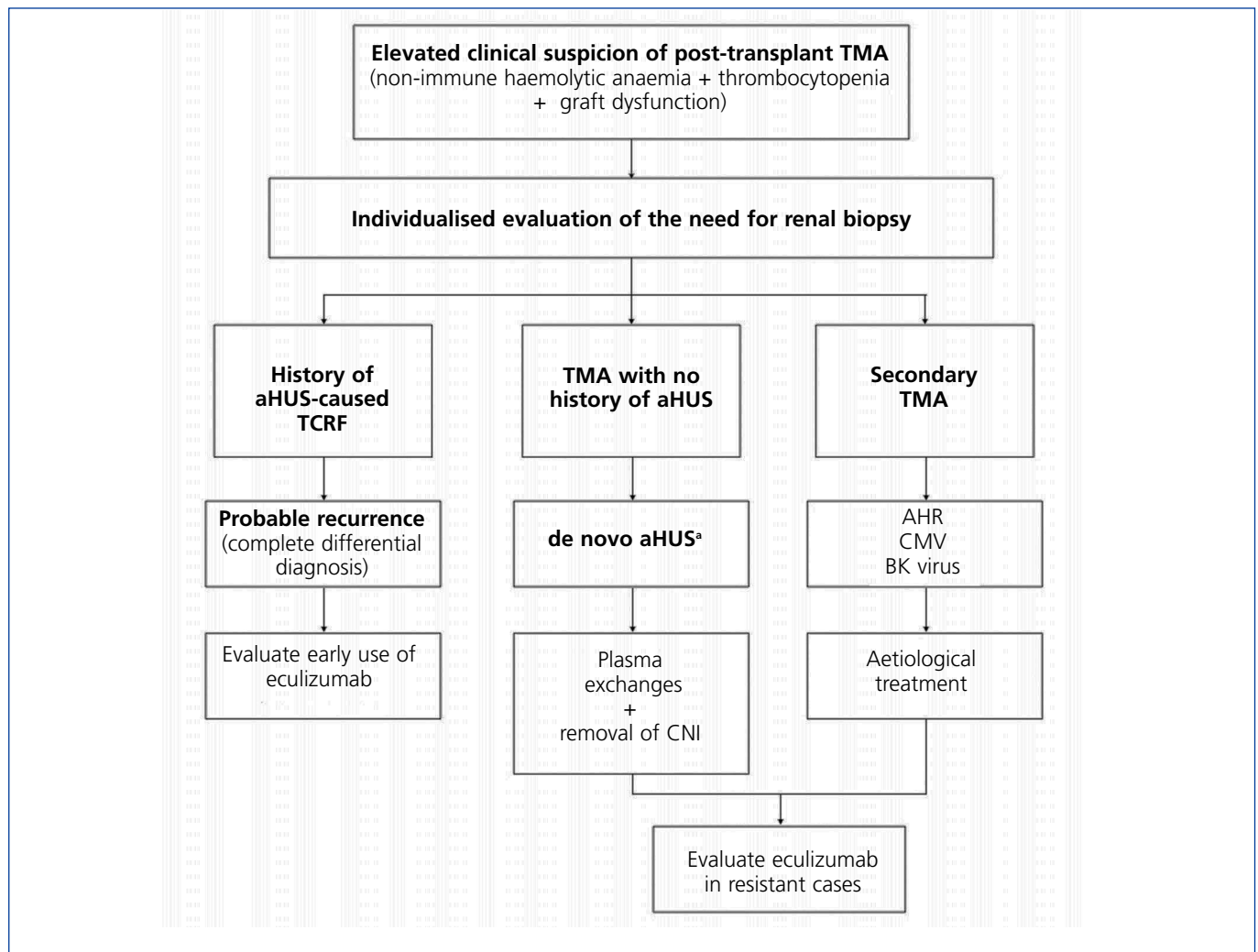

Figure 6. Diagnosis and treatment of thrombotic microangiopathy in kidney transplants.

^a Normally, deterioration in renal function with no haematological manifestations.

CMV: cytomegalovirus; CNI: calcineurin inhibitors; TCRF: terminal chronic renal failure; TMA: thrombotic microangiopathy; AHR: acute humoral rejection; HUS: haemolytic uraemic syndrome; aHUS: atypical haemolytic uraemic syndrome.

Immunosuppression therapy should be administered as a concomitant treatment in patients with aHUS and anti-FH antibodies on PT.^{22,57,63,64} The response to treatment in these cases should be monitored through the evolution of antibody titres.⁵⁷

Whenever necessary, support measures can be put into place to control hypertension and volemia. For the treatment of anaemia, red blood cell transfusions and/or erythropoietin stimulating factors can be administered. Platelet transfusions should be limited to cases of severe platelet depletion (<30 000mm³) or in rare cases of severe haemorrhage or in anticipation of invasive procedures with a risk of major blood loss, since this could worsen the TMA phenomena. Another priority is the identification and treatment of possible triggering agents of aHUS. Paediatric patients with aHUS should be transferred to specialised paediatric nephrology centres for treatment from experienced personnel with the availability of a paediatric intensive care unit in order to guarantee appropriate care.

Recommendations for transplantation in patients with atypical haemolytic uraemic syndrome

Prior evaluation

In patients with TCRF and aHUS who are candidates for KT, an exhaustive analysis is first required to determine plasma levels of C3, C4, FH, FI, and FB, as well as *MCP* expression in peripheral leukocytes.³⁵ A complete genetic analysis should also be performed in order to detect known complement mutations (and polymorphisms associated with risk factors), along with a screening process for anti-FH antibodies.³⁵ Based on these analyses, the patient should be evaluated on an individual basis for the indications for KT and its concomitant treatment, based on the risk of recurrence of aHUS.

Clinically, aHUS is considered as a contraindication for live kidney donation (especially in patients with high-risk mutations) due to the elevated rates of recurrence and graft loss, as well as the risk that the donor could have undetected complement mutations that would facilitate the development of aHUS.^{1,53,87} Currently, the advancements in genetic diagnostics and the use of eculizumab could allow for considering these patients for live kidney donation through an individualised evaluation of select cases. In the case of related donors, a complete genetic-molecular analysis is also required. As a general rule, the transplant should only be considered as a viable option if the recipient mutations known to be associated with aHUS have already been identified, and these mutations have been ruled out in the potential donor.

Treatment and prophylaxis for the recurrence of atypical haemolytic uraemic syndrome following transplantation

Treatment for recurrence of disease in patients who receive kidney transplants for aHUS should be provided under the same framework as for aHUS in native kidneys, based on early administration of eculizumab,^{6-9,35,54,70,71,75,88} while taking into account the usefulness and convenience of applying PE. Figure 6 displays a management algorithm for the primary causes of TMA in KT.

Before the availability of eculizumab, it was impossible to recommend single kidney transplants in patients with TCRF secondary to aHUS on dialysis with a high risk of recurrence of disease following transplantation (patients with high-risk mutations and/or episodes of recurrence of aHUS). In recent years, several initial pilot studies have been reported with positive experience with the use of eculizumab as prophylaxis in paediatric patients with FH mutations prior to KT from cadaveric donors,^{72-74,89} suggesting that KT along with preventative treatment with eculizumab could be the indicated treatment option for these patients. Recently, a study administered prophylactic eculizumab to 9 patients in order to prevent the recurrence of aHUS following KT.⁸⁸ This study involved 6 paediatric patients and 3 adults with different mutations to the alternative complement pathway (5 FH mutations, 1 C3, and 3 patients with non-homologous genomic reorganisations between *CFH* and *CFHR1* genes). Two patients received post-KT PE and were then transferred to treatment with eculizumab, 2 received eculizumab starting at the week prior to transplantation (live unrelated donor, urgent transplant from cadaveric donor), and the remaining 5 received eculizumab immediately following transplantation. Except for one case involving an early thrombosis that led to graft loss, the other 8 cases had favourable evolution with no recurrences after a mean follow-up period of 14.5 months (mean creatinine: 71.6±44.8μmol). In this context, the recent guidelines from an aHUS research group in France recommended prophylaxis with eculizumab in patients with TCRF secondary to aHUS who are candidates for KT.⁹⁰

In children with aHUS that have mutations to genes that code for complement factors synthesised in the liver (FH, FB, or FI), liver/kidney and liver transplants have been performed in order to correct the consequences of the genetic defect and prevent disease recurrence. This strategy, combined with perioperative administration of plasma (in order to provide sufficient functional complement factors until the liver graft recovers its ability for synthesis) or eculizumab, has produced successful results in several cases, yielding good liver function and no aHUS recurrence to date.⁹¹⁻⁹⁵ However, it is essential to evaluate the risk and the morbidity/mortality associated with these procedures, as well as the possible secondary side effects from the long-term immunosuppression

required by transplant recipients. It is also unclear whether the minimal extra-hepatic synthesis of FH (in adipose tissue, renal tissue, and monocytes) could induce recurrence of aHUS in the post-transplant period.²

Taking into account that calcineurin inhibitors can be associated with post-transplant TMA due to their nephrotoxic effect, these drugs must be used with caution in patients with aHUS who have received transplants. To this end, a treatment regimen free of calcineurin inhibitors based on belatacept and/or mTOR inhibitors could be a possibility, taking into account the immunological risk of the patient, although no conclusive data are available regarding the most appropriate immunosuppression regimen for the at-risk population.

CONCLUSIONS

- aHUS is caused by a deregulation of genetic origin of the activation of the alternative complement system pathway on cell surfaces, leading to the development of systemic TMA. In recent years, several mutations and polymorphisms have been identified in the genes of certain complement factors that have been related to this deregulation.
- This syndrome is characterised clinically by the triad of non-immune microangiopathic haemolytic anaemia, thrombocytopenia, and acute renal dysfunction, commonly associated with extra-renal manifestations. The prognosis varies based on the type of mutation present, although in general, the syndrome is associated with high mortality rates and occurrence of TCRF, despite standard treatment with PT. There is also an elevated rate of recurrence of aHUS following KT.
- Given clinical signs and symptoms suggestive of TMA, the diagnosis must be orientated towards aHUS if the shiga toxin/STEC test is negative, plasma activity of ADAMTS13 is >5%, and secondary forms of HUS have been ruled out.
- Eculizumab is a monoclonal antibody that inhibits the activation of C5 and the formation of the cell membrane attack complex, which is responsible for the damage produced to native cell structures in aHUS. In prospective studies involving patients with aHUS, eculizumab effectively interrupted the process of TMA, associated in the long-term with significant haematological improvements and recovery of renal function.
- The FDA, the EMA, and the Spanish Agency of Medicines have approved the use of eculizumab for the treatment of aHUS, authorising its use as a first line of treatment. The authors of this document recommend its early use in patients with a clinical suspicion of aHUS in native kidneys, as well as in patients with recurrent aHUS following KT.

APPENDIX 1. RECOMMENDATIONS FOR THE TREATMENT OF SECONDARY FORMS OF HAEMOLYTIC URAEMIC SYNDROME

The management of secondary forms of HUS should be based on the primary aetiology of the disease and the administration of PE. In the case of resistance to treatment, eculizumab should be administered (probably on a temporary basis) as a salvage therapy in selected severe cases,⁹⁶⁻⁹⁸ although little data is available to establish a concrete recommendation in this context.

APPENDIX 2. RECOMMENDATIONS OF INTEREST FOR THE DIAGNOSIS OF GENETIC ABNORMALITIES

Although not necessary for the clinical diagnosis of aHUS, a complete evaluation of the complement system is recommended, including plasma levels of all complement factors and a complete genetic analysis of affected patients. Samples should be taken prior to the start of treatment and sent to a reference laboratory (Table 7). Taking into account that complement mutations have been identified for STEC-HUS and secondary HUS, it is also recommended that these patients undergo an individualised genetic analysis in order to examine the possible correlation with complement abnormalities/aHUS.²

Table 7. Protocol for sample collection for complement analyses in patients with atypical haemolytic uraemic syndrome.

In the case of samples to be sent to a reference laboratory, it is strongly recommended to contact first with this laboratory and strictly follow their instructions regarding what is required to perform the complement studies.

If no reference laboratory is available and the patient's samples are going to be stored for future analyses, the samples obtained should include:

- 10ml of blood with EDTA
- 10ml of coagulated blood for serum.
- If the patient is a small child and 20ml of blood cannot be extracted, 2-3ml can be obtained for each sample (6-9ml total).
- Blood with EDTA must be centrifuged immediately at 3000rpm for 10 minutes at 4°C, followed by plasma collection in a sterile tube, taking care not to absorb any red blood cells. After labelling five tubes with patient name, date, and a mark indicating EDTA plasma, the plasma is distributed into these tubes for immediate freezing, keeping samples stored at -80°C.
- After removing the EDTA-plasma, store the cellular pellet frozen at -80°C. This will be used to obtain DNA.
- Coagulated blood for one hour at room temperature is centrifuged at 3000rpm for 10 minutes at 4°C, immediately separating the serum from the blood, taking care not to collect any red blood cells in the sterile tube. After labelling five tubes with patient name, date, and a mark indicating serum, the serum is distributed into these tubes for immediate freezing, keeping samples stored at -80°C.

However, a genetic diagnosis of abnormal complement genes would allow for assessing prognosis on an individual bases, as well as the risk of recurrence of disease, making this a recommended step for all patients. In patients who are potential candidates for KT, the genetic analysis is indispensable.

An online database of complement mutations in patients with aHUS is currently available in Spain to facilitate data collection and future studies: <https://www.tmadd.es>.

We also recommend taking graft samples from patients who receive kidney transplants due to aHUS for future studies.

Sources of funding and acknowledgements

The research carried out by Dr Rodriguez de Cordoba is financed by the Ministry of Economy and Competition (SAF2010-26583), the Autonomous Community of Madrid (S2010/BMD-2316), and the Fundacion Renal Inigo Alvarez de Toledo.

The authors would like to thank Alexion Pharmaceuticals for their logistic support in carrying out the consensus meetings, as well as editorial support through Ogilvy Healthworld.

Approval

This document has been approved by the Spanish Transplant Society (S.E.T.) and the Spanish Society of Nephrology (S.E.N.) and Spanish Association of Pediatric Nephrology (A.E.N.P.).

Conflicts of interest

Dr Ariceta, Dr Blasco, Dr Campistol, Dr Praga, Dr Rodríguez de Córdoba, and Dr Vilalta have provided consultation and teaching services to Alexion Pharmaceuticals. Dr Torra has formed part of expert consensus committees for aHUS sponsored by Alexion Pharmaceuticals. Dr Espinosa also has participated in clinical studies sponsored by Alexion Pharmaceuticals.

None of the aforementioned activities have influenced the elaboration or interpretation of this manuscript, and the authors are responsible for all content.

REFERENCES

- Loirat C, Fremeaux-Bacchi V. Atypical hemolytic uremic syndrome. *Orphanet J Rare Dis* 2011;6:60.
- Loirat C, Saland J, Bitzan M. Management of hemolytic uremic syndrome. *Presse Med* 2012;41(3 Pt 2):e115-35.
- Caprioli J, Noris M, Brioschi S, Pianetti G, Castelletti F, Bettinaglio P, et al. Genetics of HUS: the impact of MCP, CFH, and IF mutations on clinical presentation, response to treatment, and outcome. *Blood* 2006;108(4):1267-79.
- Alexion Pharmaceuticals I. Soliris (eculizumab). Ficha técnica 2012.
- Rother RP, Rollins SA, Mojic CF, Brodsky RA, Bell L. Discovery and development of the complement inhibitor eculizumab for the treatment of paroxysmal nocturnal hemoglobinuria. *Nat Biotechnol* 2007;25(11):1256-64.
- Licht C, Muus P, Legendre C, Douglas KW, Hourmant M, Delmas Y, et al. Eculizumab Is An Effective Long-Term Treatment In Patients with Atypical Hemolytic Uremic Syndrome (aHUS) Previously Receiving Chronic Plasma Exchange/Infusion (PE/PI): Extension Study Results. *Blood* 2011;118(21):abstr 3303.
- Greenbaum L, Babu S, Furman RR, Sheerin N, Cohen D, Gaber O, et al. Eculizumab Is An Effective Long-Term Treatment In Patients with Atypical Hemolytic Uremic Syndrome (aHUS) Resistant to Plasma Exchange/Infusion (PE/PI): Results of An Extension Study. *Blood* 2011;118(21):abstr 193.
- Greenbaum LA, Babu S, Furman R, Sheerin N, Cohen D, Gaber O, et al. Continued improvements in renal function with sustained eculizumab (ECU) in patients (PTS) with atypical hemolytic uremic syndrome (aHUS) resistant to plasma exchange/infusion (PE/PI). *J Am Soc Nephrol* 2011;22(suppl):197A abstr TH P0367.
- Licht C, Muus P, Legendre CM, Douglas K, Hourmant M, Delmas Y, et al. Ph II study of eculizumab (ECU) in patients (PTS) with atypical hemolytic uremic syndrome (aHUS) receiving chronic plasma exchange/infusion (PE/PI). *J Am Soc Nephrol* 2011;22(suppl):197A abstr TH P0366.
- Furlan M, Robles N, Lammle B. Partial purification and characterization of a protease from human plasma cleaving von Willebrand factor to fragments produced by in vivo proteolysis. *Blood* 1996;87:4223-34.
- Pisoni R, Ruggenenti P, Remuzzi G. Drug-induced thrombotic microangiopathy: incidence, prevention and management. *Drug Saf* 2001;24(7):491-501.
- Siegler R, Oakes R. Hemolytic uremic syndrome; pathogenesis, treatment, and outcome. *Curr Opin Pediatr* 2005;17(2):200-4.
- Oakes RS, Siegler RL, McReynolds MA, Pysher T, Pavia AT. Predictors of fatality in postdiarrheal hemolytic uremic syndrome. *Pediatrics* 2006;117(5):1656-62.
- Sellier-Leclerc AL, Fremeaux-Bacchi V, Dragon-Durey MA, Macher MA, Niaudet P, Guest G, et al. Differential impact of complement mutations on clinical characteristics in atypical hemolytic uremic syndrome. *J Am Soc Nephrol* 2007;18(8):2392-400.
- Noris M, Caprioli J, Bresin E, Mossali C, Pianetti G, Gamba S, et al. Relative role of genetic complement abnormalities in sporadic and familial aHUS and their impact on clinical phenotype. *Clin J Am Soc Nephrol* 2010;5(10):1844-59.
- Sullivan M, Erlic Z, Hoffmann MM, Arbeiter K, Patzer L, Budde K, et al. Epidemiological approach to identifying genetic predispositions for atypical hemolytic uremic syndrome. *Ann Hum Genet* 2010;74(1):17-26.
- Westra D, Volokhina E, van der Heijden E, Vos A, Huigen M, Jansen J, et al. Genetic disorders in complement (regulating) genes in patients with atypical haemolytic uraemic syndrome (aHUS). *Nephrol Dial Transplant* 2010;25(7):2195-202.
- Esparza-Gordillo J, Goicoechea de Jorge E, Buil A, Carreras Berges L, López-Trascasa M, Sánchez-Corral P, et al. Predisposition to atypical hemolytic uremic syndrome involves the concurrence of

- different susceptibility alleles in the regulators of complement activation gene cluster in 1q32. *Hum Mol Genet* 2005;14(5):703-12.
19. Dragon-Durey MA, Blanc C, Marliot F, Loirat C, Blouin J, Sautes-Fridman C, et al. The high frequency of complement factor H related CFHR1 gene deletion is restricted to specific subgroups of patients with atypical haemolytic uraemic syndrome. *J Med Genet* 2009;46(7):447-50.
20. Bienaime F, Dragon-Durey MA, Regnier CH, Nilsson SC, Kwan WH, Blouin J, et al. Mutations in components of complement influence the outcome of Factor I-associated atypical hemolytic uremic syndrome. *Kidney Int* 2010;77(4):339-49.
21. Maga TK, Nishimura CJ, Weaver AE, Frees KL, Smith RJ. Mutations in alternative pathway complement proteins in American patients with atypical hemolytic uremic syndrome. *Hum Mutat* 2010;31(6):E1445-60.
22. Dragon-Durey MA, Sethi SK, Bagga A, Blanc C, Blouin J, Ranchin B, et al. Clinical features of anti-factor H autoantibody-associated hemolytic uremic syndrome. *J Am Soc Nephrol* 2010;21(12):2180-7.
23. Sharma AP, Greenberg CR, Prasad AN, Prasad C. Hemolytic uremic syndrome (HUS) secondary to cobalamin C (cblC) disorder. *Pediatr Nephrol* 2007;22(12):2097-103.
24. Waters AM, Kerecuk L, Luk D, Haq MR, Fitzpatrick MM, Gilbert RD, et al. Hemolytic uremic syndrome associated with invasive pneumococcal disease: the United Kingdom experience. *J Pediatr* 2007;151(2):140-4.
25. Allen U, Licht C. Pandemic H1N1 influenza A infection and (atypical) HUS—more than just another trigger? *Pediatr Nephrol* 2011;26(1):3-5.
26. Besbas N, Karpman D, Landau D, Loirat C, Proesmans W, Remuzzi G, et al. A classification of hemolytic uremic syndrome and thrombotic thrombocytopenic purpura and related disorders. *Kidney Int* 2006;70(3):423-31.
27. Bitzan M, Schaefer F, Reymond D. Treatment of typical (enteropathic) hemolytic uremic syndrome. *Semin Thromb Hemost* 2010;36(6):594-610.
28. Fakhouri F, Roumenina L, Provot F, Sallée M, Caillard S, Couzi L, et al. Pregnancy-associated hemolytic uremic syndrome revisited in the era of complement gene mutations. *J Am Soc Nephrol* 2010;21(5):859-67.
29. Constantinescu AR, Bitzan M, Weiss LS, Christen E, Kaplan BS, Cnaan A, et al. Non-enteropathic hemolytic uremic syndrome: causes and short-term course. *Am J Kidney Dis* 2004;43(6):976-82.
30. Neuhaus TJ, Calonder S, Leumann EP. Heterogeneity of atypical haemolytic uraemic syndromes. *Arch Dis Child* 1997;76(6):518-21.
31. Ohanian M, Cable C, Halka K. Eculizumab safely reverses neurologic impairment and eliminates need for dialysis in severe atypical hemolytic uremic syndrome. *Clin Pharmacol* 2011;3:5-12.
32. Sallee M, Daniel L, Piercecchi MD, Jaubert D, Fremeaux-Bacchi V, Berland Y, et al. Myocardial infarction is a complication of factor H-associated atypical HUS. *Nephrol Dial Transplant* 2010;25(6):2028-32.
33. Loirat C, Noris M, Fremeaux-Bacchi V. Complement and the atypical hemolytic uremic syndrome in children. *Pediatr Nephrol* 2008;23(11):1957-72.
34. Kaplan BS, Garcia CD, Chesney RW, Segar WE, Giugno K, Chem R. Peripheral gangrene complicating idiopathic and recessive hemolytic uremic syndromes. *Pediatr Nephrol* 2000;14(10-11):985-9.
35. Zuber J, Le Quintrec M, Sberro-Soussan R, Loirat C, Fremeaux-Bacchi V, Legendre C. New insights into postrenal transplant hemolytic uremic syndrome. *Nat Rev Nephrol* 2011;7(1):23-35.
36. Law SKA, Reid KBM. *Complement*. 2nd ed. Oxford: IRL Press; 1995.
37. Caprioli J, Bettinaglio P, Zipfel PF, Amadei B, Daina E, Gamba S, et al. The molecular basis of familial hemolytic uremic syndrome: mutation analysis of factor H gene reveals a hot spot in short consensus repeat 20. *J Am Soc Nephrol* 2001;12(2):297-307.
38. Fremeaux-Bacchi V, Dragon-Durey MA, Blouin J, Vigneau C, Kuypers D, Boudailliez B, et al. Complement factor I: a susceptibility gene for atypical haemolytic uraemic syndrome. *J Med Genet* 2004;41:e84.
39. Fremeaux-Bacchi V, Moulton EA, Kavanagh D, Dragon-Durey MA, Blouin J, Caudy A, et al. Genetic and functional analyses of membrane cofactor protein (CD46) mutations in atypical hemolytic uremic syndrome. *J Am Soc Nephrol* 2006;17(7):2017-25.
40. Fremeaux-Bacchi V, Miller EC, Liszewski MK, Strain L, Blouin J, Brown AL, et al. Mutations in complement C3 predispose to development of atypical hemolytic uremic syndrome. *Blood* 2008;112(13):4948-52.
41. Goicoechea de Jorge E, Harris CL, Esparza-Gordillo J, Carreras L, Arranz EA, Garrido CA, et al. Gain-of-function mutations in complement factor B are associated with atypical hemolytic uremic syndrome. *Proc Natl Acad Sci U S A* 2007;104(1):240-5.
42. Kavanagh D, Kemp EJ, Mayland E, Winney RJ, Duffield JS, Warwick G, et al. Mutations in complement factor I predispose to development of atypical hemolytic uremic syndrome. *J Am Soc Nephrol* 2005;16(7):2150-5.
43. Noris M, Brioschi S, Caprioli J, Todeschini M, Bresin E, Porrati F, et al. Familial haemolytic uraemic syndrome and an MCP mutation. *Lancet* 2003;362(9395):1542-7.
44. Pérez-Caballero D, González-Rubio C, Gallardo ME, Vera M, López-Trascasa M, Rodríguez de Córdoba S, et al. Clustering of missense mutations in the C-terminal region of factor H in atypical hemolytic uremic syndrome. *Am J Hum Genet* 2001;68(2):478-84.
45. Richards A, Buddles MR, Donne RL, Kaplan BS, Kirk E, Venning MC, et al. Factor H mutations in hemolytic uremic syndrome cluster in exons 18-20, a domain important for host cell recognition. *Am J Hum Genet* 2001;68(2):485-90.
46. Richards A, Kemp EJ, Liszewski MK, Goodship JA, Lampe AK, Decorte R, et al. Mutations in human complement regulator, membrane cofactor protein (CD46), predispose to development of familial hemolytic uremic syndrome. *Proc Natl Acad Sci U S A* 2003;100(22):12966-71.
47. de Córdoba SR, de Jorge EG. Translational mini-review series on complement factor H: genetics and disease associations of human complement factor H. *Clin Exp Immunol* 2008;151(1):1-13.
48. Dragon-Durey M-A, Loirat C, Cloarec S, Macher MA, Blouin J, Nivet H, et al. Anti-Factor H autoantibodies associated with atypical hemolytic uremic syndrome. *J Am Soc Nephrol* 2005;16(2):555-63.
49. Jozsi M, Strobel S, Dahse H-M, Liu WS, Hoyer PF, Oppermann M, et al. Anti factor H autoantibodies block C-terminal recognition

- function of factor H in hemolytic uremic syndrome. *Blood* 2007;110(5):1516-8.
50. Caprioli J, Castelletti F, Bucchioni S, Bettinaglio P, Bresin E, Pianetti G, et al. Complement factor H mutations and gene polymorphisms in haemolytic uraemic syndrome: the C-257T, the A2089G and the G2881T polymorphisms are strongly associated with the disease. *Hum Mol Genet* 2003;12(24):3385-95.
51. Esparza-Gordillo J, Jorge EGd, Garrido CA, Carreras L, López-Trascasa M, Sánchez-Corral P, et al. Insights into hemolytic uremic syndrome: Segregation of three independent predisposition factors in a large, multiple affected pedigree. *Mol Immunol* 2006;43(11):1769-75.
52. Bresin E, Daina E, Noris M, Castelletti F, Stefanov R, Hill P, et al. Outcome of renal transplantation in patients with non-Shiga toxin-associated hemolytic uremic syndrome: prognostic significance of genetic background. *Clin J Am Soc Nephrol* 2006;1(1):88-9.
53. Loirat C, Fremeaux-Bacchi V. Hemolytic uremic syndrome recurrence after renal transplantation. *Pediatr Transplant* 2008;12(6):619-29.
54. Al-Akash SI, Almond PS, Savell VH, Jr., Gharaybeh SI, Hogue C. Eculizumab induces long-term remission in recurrent post-transplant HUS associated with C3 gene mutation. *Pediatr Nephrol* 2011;26(4):613-9.
55. Roumenina LT, Jablonski M, Hue C, Blouin J, Dimitrov JD, Dragon-Durey MA, et al. Hyperfunctional C3 convertase leads to complement deposition on endothelial cells and contributes to atypical hemolytic uremic syndrome. *Blood* 2009;114(13):2837-45.
56. Delvaeye M, Noris M, De Vriese A, Esmon CT, Esmon NL, Ferrell G, et al. Thrombomodulin mutations in atypical hemolytic-uremic syndrome. *N Engl J Med* 2009;361(4):345-57.
57. Le Quintrec M, Zuber J, Noel LH, Thervet E, Frémeaux-Bacchi V, Niaudet P, et al. Anti-Factor H autoantibodies in a fifth renal transplant recipient with atypical hemolytic and uremic syndrome. *Am J Transplant* 2009;9(5):1223-9.
58. Burns ER, Lou Y, Pathak A. Morphologic diagnosis of thrombotic thrombocytopenic purpura. *Am J Hematol* 2004;75(1):18-21.
59. Mannucci PM. Thrombotic thrombocytopenic purpura and the hemolytic uremic syndrome: much progress and many remaining issues. *Haematologica* 2007;92(7):878-80.
60. Tsai HM. Pathophysiology of thrombotic thrombocytopenic purpura. *Int J Hematol* 2010;91(1):1-19.
61. Loirat C, Garnier A, Sellier-Leclerc AL, Kwon T. Plasmatherapy in atypical hemolytic uremic syndrome. *Semin Thromb Hemost* 2010;36(6):673-81.
62. Ariceta G, Besbas N, Johnson S, Karpman D, Landau D, Licht C, et al. Guideline for the investigation and initial therapy of diarrhea-negative hemolytic uremic syndrome. *Pediatr Nephrol* 2009;24(4):687-96.
63. Boyer O, Balzamo E, Charbit M, Biebuyck-Gougé N, Salomon R, Dragon-Durey MA, et al. Pulse cyclophosphamide therapy and clinical remission in atypical hemolytic uremic syndrome with anti-complement factor H autoantibodies. *Am J Kidney Dis* 2010;55(5):923-7.
64. Lionet A, Provôt F, Glowacki F, Frémeaux-Bacchi V, Hazzan M. A case of adult atypical haemolytic uraemic syndrome related to anti-factor H autoantibodies successfully treated by plasma exchange, corticosteroids and rituximab. *NDT Plus* 2009;2:458.
65. Michon B, Moghrabi A, Winikoff R, Barrette S, Bernstein ML, Champagne J, et al. Complications of apheresis in children. *Transfusion* 2007;47(10):1837-42.
66. Gruppo RA, Rother RP. Eculizumab for congenital atypical hemolytic-uremic syndrome. *N Engl J Med* 2009;360(5):544-6.
67. Tschumi S, Gugger M, Bucher BS, Riedl M, Simonetti GD. Eculizumab in atypical hemolytic uremic syndrome: long-term clinical course and histological findings. *Pediatr Nephrol* 2011;26(11):2085-8.
68. Nürnberger J, Philipp T, Witzke O, Opazo Saez A, Vester U, Baba HA, et al. Eculizumab for atypical hemolytic uremic syndrome. *N Engl J Med* 2009;360(5):542-4.
69. Chatelet V, Lobbedez T, Fremeaux-Bacchi V, Ficheux M, Ryckelynck JP, Hurault de Ligny B. Eculizumab: safety and efficacy after 17 months of treatment in a renal transplant patient with recurrent atypical hemolytic-uremic syndrome: case report. *Transplant Proc* 2010;42(10):4353-5.
70. Legault DJ, Boelkins MR. Successful Treatment of aHUS Recurrence and Arrest of Plasma Exchange Resistant TMA Post-Renal Transplantation with the Terminal Complement Inhibitor Eculizumab. *Blood* 2009;114(22):abstr 2421.
71. Davin JC, Gracchi V, Bouts A, Groothoff J, Strain L, Goodship T. Maintenance of kidney function following treatment with eculizumab and discontinuation of plasma exchange after a third kidney transplant for atypical hemolytic uremic syndrome associated with a CFH mutation. *Am J Kidney Dis* 2010;55(4):708-11.
72. Zimmerhackl LB, Hofer J, Cortina G, Mark W, Würzner R, Jungraithmayr TC, et al. Prophylactic eculizumab after renal transplantation in atypical hemolytic-uremic syndrome. *N Engl J Med* 2010;362(18):1746-8.
73. Weitz M, Amon O, Bassler D, Koenigsrainer A, Nadalin S. Prophylactic eculizumab prior to kidney transplantation for atypical hemolytic uremic syndrome. *Pediatr Nephrol* 2011;26(8):1325-9.
74. Nester C, Stewart Z, Myers D, Jetton J, Nair R, Reed A, et al. Pre-emptive eculizumab and plasmapheresis for renal transplant in atypical hemolytic uremic syndrome. *Clin J Am Soc Nephrol* 2011;6(6):1488-94.
75. Durán CE, Blasco M, Maduell F, Campistol JM. Rescue therapy with eculizumab in a transplant recipient with atypical haemolytic uremic syndrome. *Clin Kidney J* 2012;5(1):28-30.
76. Gruppo RA, Dixon BP. Long-Term Outcome in a Pediatric Patient with Atypical Hemolytic Uremic Syndrome (aHUS) with Sustained Eculizumab (ECU) Treatment. *Blood* 2011;118(21):abstr 4682.
77. Fremont OT, Gordon CA, Hand MM. Eculizumab Treatment for aHUS in a Child with Positive Family History. *J Am Soc Nephrol* 2009;20(suppl):988A abstr PUB715.
78. Mache CJ, Acham-Roschitz B, Fremeaux-Bacchi V, Kirschfink M, Zipfel PF, Roedl S, et al. Complement inhibitor eculizumab in atypical hemolytic uremic syndrome. *Clin J Am Soc Nephrol* 2009;4(8):1312-6.
79. Kose O, Zimmerhackl LB, Jungraithmayr T, Mache C, Nurnberger J. New treatment options for atypical hemolytic uremic syndrome with the complement inhibitor eculizumab. *Semin Thromb Hemost* 2010;36(6):669-72.
80. Lapeyraque AL, Fremeaux-Bacchi V, Robitaille P. Efficacy of eculizumab in a patient with factor-H-associated atypical hemolytic uremic syndrome. *Pediatr Nephrol* 2011;26(4):621-4.

81. Prescott HC, Wu HM, Cataland SR, Baiocchi RA. Eculizumab therapy in an adult with plasma exchange-refractory atypical hemolytic uremic syndrome. *Am J Hematol* 2010;85(12):976-7.
82. Ohanian M, Cable C, Halka K. Reduced dose maintenance eculizumab in atypical hemolytic uremic syndrome (aHUS): an update on a previous case report. *Clin Pharmacol* 2011;3:45-50.
83. Chatelet V, Fremeaux-Bacchi V, Lobbedez T, Ficheux M, Hurault de Ligny B. Safety and long-term efficacy of eculizumab in a renal transplant patient with recurrent atypical hemolytic-uremic syndrome. *Am J Transplant* 2009;9(11):2644-5.
84. Vilalta R, Lara E, Madrid A, Chocron S, Muñoz M, Casquero A, et al. Long-term eculizumab improves clinical outcomes in atypical hemolytic uremic syndrome. *Pediatr Nephrol* 2012;27(12):2323-6.
85. Legendre CM, Babu S, Furman R, Sheerin N, Cohen D, Gaber OÅ, et al. Safety and efficacy of eculizumab in aHUS patients resistant to plasma therapy: interim analysis from a phase II trial. *J Am Soc Nephrol* 2010;21(suppl):93A abstr SA FC406.
86. Muus P, Legendre CM, Douglas K, Hourmant M, Delmas Y, Herthelius B, et al. Safety and efficacy of eculizumab in aHUS patients on chronic plasma therapy: interim analysis of a phase II trial. *J Am Soc Nephrol* 2010;21(suppl):402A abstr FH PO1274.
87. Donne RL, Abbs I, Barany P, Elinder CG, Little M, Conlon P, et al. Recurrence of hemolytic uremic syndrome after live related renal transplantation associated with subsequent de novo disease in the donor. *Am J Kidney Dis* 2002;40(6):E22.
88. Zuber J, Quintrec ML, Krid S, Bertoye C, Guetin V, Lahoche A, et al. Eculizumab for Atypical Hemolytic Uremic Syndrome Recurrence in Renal Transplantation. *Am J Transplant* 2012 Sep 7. doi: 10.1111/j.1600-6143.2012.04252.x. [Epub ahead of print].
89. Krid S, Roumenina L, Beury D, Charbit M, Boyer O, Fremeaux-Bacchi V, et al. Renal Transplantation Under Prophylactic Eculizumab in Atypical Hemolytic Uremic Syndrome with CFH/CFHR1 Hybrid Protein. *Am J Transplant* 2012;12(7):1938-44.
90. Zuber J, Fakhouri F, Roumenina LT, Loirat C, Fremeaux-Bacchi V. Use of eculizumab for atypical haemolytic uraemic syndrome and C3 glomerulopathies. *Nat Rev Nephrol* 2012;8(11):643-57.
91. Saland JM, Ruggenenti P, Remuzzi G; Consensus Study G. Liver-kidney transplantation to cure atypical hemolytic uremic syndrome. *J Am Soc Nephrol* 2009;20(5):940-9.
92. Jalanko H, Peltonen S, Koskinen A, Puntilla J, Isoniemi H, Holmberg C, et al. Successful liver-kidney transplantation in two children with aHUS caused by a mutation in complement factor H. *Am J Transplant* 2008;8(1):216-21.
93. Saland JM, Shneider BL, Bromberg JS, Shi PA, Ward SC, Magid MS, et al. Successful split liver-kidney transplant for factor H associated hemolytic uremic syndrome. *Clin J Am Soc Nephrol* 2009;4(1):201-6.
94. Haller W, Milford DV, Goodship TH, Sharif K, Mirza DF, McKiernan PJ. Successful isolated liver transplantation in a child with atypical hemolytic uremic syndrome and a mutation in complement factor H. *Am J Transplant* 2010;10(9):2142-7.
95. Wilson C, Torpey N, Jaques B, Strain L, Talbot D, Manas D, et al. Successful simultaneous liver-kidney transplant in an adult with atypical hemolytic uremic syndrome associated with a mutation in complement factor H. *Am J Kidney Dis* 2011;58(1):109-12.
96. Murphy T, Maw D, Besser M, Sureda S. The successful treatment of transplant-associated thrombotic microangiopathy with eculizumab [P632]. *Bone Marrow Transplant* 2012;47(Suppl 1):S1-527.
97. Wilson CH, Brown AL, White SA, Goodship TH, Sheerin NS, Manas DM. Successful treatment of de novo posttransplant thrombotic microangiopathy with eculizumab. *Transplantation* 2011;92(8):e42-3.
98. Chandran S, Baxter-Lowe L, Olson JL, Tomlanovich SJ, Webber A. Eculizumab for the treatment of de novo thrombotic microangiopathy post simultaneous pancreas-kidney transplantation—a case report. *Transplant Proc* 2011;43(5):2097-101.
99. Dorrestijn EM, van de Kar NC, Cransberg K. Eculizumab as rescue therapy for atypical hemolytic uremic syndrome with normal platelet count. *Pediatr Nephrol* 2012;27(7):1193-5.
100. Kim JJ, Waller SC, Reid CJ. Eculizumab in atypical haemolytic-uraemic syndrome allows cessation of plasma exchange and dialysis. *Clin Kidney J* 2012;5(1):34-6.
101. Garjau M, Azancot M, Ramos R, Sánchez-Corral P, Montero MA, Serón D. Early treatment with eculizumab in atypical haemolytic uraemic syndrome. *Clin Kidney J* 2012;5(1):31-3.
102. Ariceta G, Arrizabalaga B, Aguirre M, Morteruel E, Lopez-Trascasa M. Eculizumab in the treatment of atypical hemolytic uremic syndrome in infants. *Am J Kidney Dis* 2012;59(5):707-10.
103. Larrea CF, Cofan F, Oppenheimer F, Campistol JM, Escolar G, Lozano M. Efficacy of eculizumab in the treatment of recurrent atypical hemolytic-uremic syndrome after renal transplantation. *Transplantation* 2010;89(7):903-4.
104. Alachkar N, Bagnasco SM, Montgomery RA. Eculizumab for the treatment of two recurrences of atypical hemolytic uremic syndrome in a kidney allograft. *Transpl Int* 2012;25(8):e93-5.