# letters to the editor

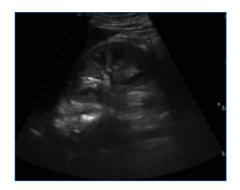

**Figure 2. Right kidney.** Renal ultrasound on admission.

despite it having a strongly positive dipstick test for blood, since the dipstick used tested haem pigment concentration, which is found in erythrocytes, myoglobin and haemoglobin due to its pseudoperoxidase activity in catalysing a reaction between hydrogen peroxide and the chromogen tetramethylbenzidine, which produces an oxidised dark blue product.9 The combination of prolonged transit through the nephron and an acidic urine pH leads to methemoglobin formation of a red-chocolate or "Coke-colour".<sup>10</sup> In acute renal failure due to myoglobin and rhabdomyolysis, CPK values of around 1500-100,000IU/l<sup>11</sup> are required; our patient had a value of 255IU/l.

The presence of haematuric urine does not always imply a direct relationship with erythrocytes; sediment without erythrocytes with a positive blood dipstick test provides us with another diagnostic possibility related to haem pigments. In daily clinical practice, we should not overlook the possible diagnosis of acute renal failure due to haem pigment toxicity and urine of haematuric appearance after exercise in upper limbs.

### **Conflicts of interest**

The authors declare that they have no conflicts of interest related to the contents of this article.

 Davidson RJ. Exertional haemoglobinuria: a report on three cases with studies on the haemolytic mechanism. J Clin Pathol 1964;17:536-40.

- Telford RD, Sly GJ, Hahn AG, Cunningham RB, Bryant C, Smith JA. Footstrike is the major cause of hemolysis during running. J Appl Physiol 2003;94:38-42.
- Dang CV. Runner's Anemia. JAMA 2001;286(6):714-6.
- Marchand A, Galen RS, Van Lente F. The predictive value of serum haptoglobin in hemolytic disease. JAMA 1980;243:1909-11.
- Holt S, Moore K. Pathogenesis of renal failure in rhabdomyolysis: the role of myoglobin. Exp Nephrol 2000;8(2):72-6.
- Garcia MJ, Vandervoort P, Stewart WJ, Lytle BW, Cosgrove DM 3rd, Thomas JD, et al. Mechanisms of hemolysis with mitral prosthetic regurgitation. Study using transesophageal echocardiography and fluid dynamic simulation. J Am Coll Cardiol 1996;27:399-406.
- Tobal D; Olascoaga A; Sans A; Fernández C; Larre Borges P; Moreira G; González F; Noboa O. Pigmenturia e injuria renal aguda luego de percusión intensa de tambor. Rev Med Urug 2006; 22: 299-304.
- Vasudev M, Bresnahan BA, Cohen EP, Hari PN, Hariharan S, Vasudev BS. Percussion hemoglobinuria - a novel term for hand trauma-induced mechanical hemolysis: a case report. J Med Case Rep 2011;5:508.
- Wein AJ, Kavoussi LR, Novick AC, Partin AW, Peters CA. Campbell-Walsh Urología.
  9.<sup>a</sup> edición. Editorial Médica Panamericana; 2007. p. 97-8.
- Pimstone NR. Renal degradation of hemoglobin. Semin Hematol 1972;9(1):31-42.
- Melli G, Chaudhry V, Cornblath DR. Rhabdomyolysis: an evaluation of 475 hospitalized patients. Medicine (Baltimore) 2005;84(6):377-85.

### Pierre P. Neyra-Bohorquez

Servicio de Nefrología. Hospital de Galdakao. Galdakao, Vizcaya. (Spain).

#### \*Group members:

Dra. Ainhoa Hernando Rubio; Dr. Alexander Manuel Torres Perez; Dra. Saioa Bilbao Ortega; Dr. Andoni Vargas Axpe; Dra. Rosa Ines Muñoz Gonzalez; Dr. Jose Ignacio Cornago Delgado; Dra. Maria Isabel Gallardo Ruiz; Dra. Paula

### Garcia Ledezma; Dra. Isabel Martinez Fernandez; Dr. Jesus Montenegro Martinez (Jefe de servicio).

Servicio de Nefrología. Hospital de Galdakao. Galdakao, Vizcaya. (Spain).

**Correspondence:** Pierre P. Neyra Bohorquez Servicio de Nefrología.

Hospital de Galdakao. Barrio Labeaga, s/n.

48960 Galdakao. Vizcaya. (Spain). pineybohorquez@hotmail.com

pierrephillippe.nevrabohorguez@osakidetza.net

## Severe dysfunction of pacemaker due to hyperkalaemia

Nefrologia 2013;33(4):612-3

doi:10.3265/Nefrología.pre2013.Feb.11847

### To the Editor:

Hyperkalaemia is one of the most severe electrolyte disorders, especially in patients with chronic kidney disease (CKD) who are incapable of efficient renal potassium excretion.<sup>1-4</sup>

High potassium levels lead to changes in transmembrane potential of the cells of skeletal and cardiac muscles, the organs which are most clinically affected.<sup>1-4</sup>

In patients with pacemakers, hyperkalaemia can cause dysfunction of the device and therefore the patient's life may be at risk.<sup>4,5</sup>

We report the case of a pacemaker malfunction due to hyperkalaemia in a patient with multiple risk factors for developing the aforementioned electrolyte disorder.

### **CASE REPORT**

A 72-year-old female who came to the haemodialysis centre, after the long weekend interdialytic period, complaining of generalised muscle weakness, to the point that it prevented her from walking.

# letters to the editor

She had stage V CKD and had been on periodic haemodialysis for four years. She had a single chamber pacemaker due to chronic atrial fibrillation with symptomatic bradycardia (repeated syncope). Other history findings included type 2 diabetes mellitus treated with oral anti-diabetic medication, and high blood pressure. Her regular medication included omeprazole, amiodarone and aspirin (none of which affected on potassium homeostasis). Her adherence to medical treatment was poor and she often consumed unsuitable foods. Physical examination was unremarkable except for the aforementioned muscle weakness. The constants were correct and the patient was normoglycaemic. The electrocardiogram (ECG) showed a pacemaker rate, without any other abnormalities. The urgent analysis revealed potassium levels of 8.2mEq/l. While waiting for the haemodialysis session, she began conventional treatment for hyperkalaemia, with calcium gluconate, intravenous salbutamol and an infusion of insulin and glucose being administered.

Minutes after beginning this treatment, the patient experienced a sudden decrease in her level of consciousness, with undetectable blood pressure and signs of peripheral hypoperfusion. At that moment, the ECG showed failure of ventricular capture (Figure 1). Urgent haemodialysis was performed, with both symptoms and electrocardiographic abnormalities being quickly and completely reversed.

### DISCUSSION

Severe hyperkalaemia is a common problem in patients with advanced CKD.1 It may affect 5%-10% of patients on chronic haemodialysis monthly. It may also require urgent haemodialysis in up to 24% of patients with end-stage CKD and it has a significant mortality rate.1

Potential causes of hyperkalaemia in patients such as ours are multifactorial and may include, in addition to CKD, metabolic acidosis, hyporenine-

mic hypoaldosteronism (common in diabetics), defects of cell Na<sup>+</sup>/K<sup>+</sup>-AT-Pase and poor diet<sup>1-3</sup> (recognised by our patient).

In patients with cardiac pacemakers, hyperkalaemia can cause various types of dysfunction of the device, with very serious consequences.<sup>4,5</sup> In our case, there was a failure of ventricular capture. In this situation, excess of extracellular potassium increases the resting potential of the myocardial cell membrane.<sup>4</sup> If this potential exceeds the energy emitted by the pacemaker according to its programming, cardiac muscle cell depolarisation is inhibited. This situation is recognised in the ECG by the absence of depolarisation after the spicules. The clinical manifestation, which is clearly serious, is asystole.4,5

In conclusion, the presence of a cardiac pacemaker does not always protect the myocardium from the deleterious effects of hyperkalaemia. Moreover, the device requires a normal electrolyte balance for proper operation. Therefore, heart rate monitoring, which is essential for all symptomatic hyperkalaemia, should not be overlooked in patients with pacemakers. Likewise, the presence of a pacemaker must not be a decisive factor when urgent haemodialysis is indicated for severe hyperkalaemia.

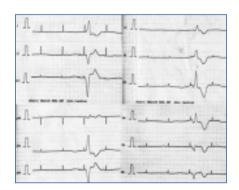

Figure 1. 12-lead electrocardiogram showing the failure of capture (absence of QRS complexes after the first, second and fourth spicules).

### Conflicts of interest

The authors declare that they have no conflicts of interest related to the contents of this article.

- 1. Putcha N, Allon M. Management of hyperkalemia in dialysis patients. Semin Dial 2007;20:431-9.
- 2. Shingarev R, Allon M. A physiologic-based approach to the treatment of acute hyperkalemia. Am J Kidney Dis 2010;56:578-84.
- 3. Palmer BF. A physiologic-based approach to the evaluation of a patient with hyperkalemia. Am J Kidney Dis 2010;56:387-93.
- 4. Kahloon MU, Aslam AK, Aslam AF, Wilbur SL, Vasavada BC, Khan IA. Hyperkalemia induced failure of atrial and ventricular pacemaker capture. Int J Cardiol 2005;105:224-6.
- 5. Hayes DL, Vlietstra RE. Pacemaker malfunction. Ann Intern Med 1993:119:828-35.

### Diana Faur, Pere Torguet-Escuder, Martí Vallès-Prats

Servicio de Nefrología. Hospital Universitari Doctor Josep Trueta. Girona. (Spain). Correspondence: Diana Faur

Servicio de Nefrología. Hospital Universitari Doctor Josep Trueta, Avinguda França. s/n. 17007 Girona. (Spain). diana\_faur@yahoo.com

### Pregnancy in patient with cirrhosis and cryoglobulinemic vasculitis

Nefrologia 2013;33(4):613-4 doi:10.3265/Nefrologia.pre2013.Apr.11914

### To the Editor:

Pregnancy is a rare event in patients with cirrhosis1 and women with hepatitis have an increased risk of complications during pregnancy.<sup>2,3</sup> There are few reports on this topic. The cryoglobulinemic vasculitis associated with HCV infection is a severe systemic