Primary hyperoxaluria

Víctor Lorenzo¹, Armando Torres¹, Eduardo Salido²

¹ Servicio de Nefrología. Hospital Universitario de Canarias. San Cristóbal de La Laguna, Santa Cruz de Tenerife (Spain) ² Servicio de Anatomía Patológica. Facultad de Medicina. San Cristóbal de La Laguna, Santa Cruz de Tenerife (Spain)

Nefrologia 2014;34(3):398-412

doi:10.3265/Nefrologia.pre2014.Jan.12335

ABSTRACT

Primary hyperoxaluria (PH) occurs due to an autosomal recessive hereditary disorder of the metabolism of glyoxylate, which causes excessive oxalate production. The most frequent and serious disorder is due to enzyme deficit of alanine-glyoxylate aminotransferase (PH type I) specific to hepatic peroxisome. As oxalate is not metabolised in humans and is excreted through the kidneys, the kidney is the first organ affected, causing recurrent lithiasis, nephrocalcinosis and early renal failure. With advance of renal failure, particularly in patients on haemodialysis (HD), calcium oxalate is massively deposited in tissues, which is known as oxalosis. Diagnosis is based on family history, the presence of urolithiasis and/or nephrocalcinosis, hyperoxaluria, oxalate deposits in tissue forming granulomas, molecular analysis of DNA and enzyme analysis if applicable. High diagnostic suspicion is required; therefore, unfortunately, in many cases it is diagnosed after its recurrence following kidney transplantation. Conservative management of this disease (high liquid intake, pyridoxine and crystallisation inhibitors) needs to be adopted early in order to delay kidney damage. Treatment by dialysis is ineffective in treating excess oxalate. After the kidney transplant, we normally observe a rapid appearance of oxalate deposits in the graft and the results of this technique are discouraging, with very few exceptions. Pre-emptive liver transplantation, or simultaneous liver and kidney transplants when there is already irreversible damage to the kidney, is the treatment of choice to treat the underlying disease and suppress oxalate overproduction. Given its condition as a rare disease and its genetic and clinical heterogeneity, it is not possible to gain evidence through randomised clinical trials. As a result, the recommendations are established by groups of experts based on publications of renowned scientific rigour. In this regard, a group of European experts (OxalEurope) has drawn up recommendations for diagnosis and treatment, which were published in 2012.

Keywords: Liver-renal transplantation. Renal lithiasis. Oxalosis. Hyperoxaluric states. Primary hyperoxaluria.

Correspondence: Víctor Lorenzo

Servicio de Nefrología.

Hospital Universitario de Canarias. Llombet 27. 38296 San Cristóbal de La Laguna. Santa Cruz de Tenerife. (Spain). vls243@gmail.com

Hiperoxaluria primaria

RESUMEN

La hiperoxaluria primaria (HOP) se debe a un desorden metabólico hereditario autosómico recesivo, del metabolismo del glioxalato, que causa una producción excesiva de oxalato. El trastorno más frecuente y grave se debe al déficit enzimático de alanin: glioxalato aminotransferasa (HOP tipo I) específico en el peroxisoma hepático. Dado que el oxalato no se metaboliza en los humanos y se elimina por vía renal, el riñón es el primer órgano afectado, dando lugar a la aparición de litiasis de repetición, nefrocalcinosis e insuficiencia renal precoz. Con la progresión de la insuficiencia renal, especialmente en pacientes sometidos a hemodiálisis (HD), el oxalato cálcico se deposita masivamente en los tejidos, denominándose a esto último oxalosis. El diagnóstico se basa en los antecedentes familiares, la presencia de urolitiasis y/o nefrocalcinosis, hiperoxaluria, depósitos tisulares de oxalato formando granulomas en formas avanzadas, análisis molecular de ADN y análisis enzimático si procede. Se requiere una alta sospecha diagnóstica, por lo que, desafortunadamente, en muchos casos se diagnostica tras su recidiva en el trasplante renal. El manejo conservador de la enfermedad (alta ingesta líquida, piridoxina e inhibidores de la cristalización) debe ser precoz, para retrasar el daño renal. El tratamiento con diálisis es inefectivo para depurar el exceso de oxalatos. Tras el trasplante renal suele observarse una rápida aparición de los depósitos de oxalato en el injerto y los resultados de esta técnica, salvo excepciones, son desalentadores. El trasplante hepático anticipado, o simultáneo con el trasplante renal cuando ya existe daño irreversible de este órgano, es la opción terapéutica de elección para corregir la enfermedad de base y suprimir la sobreproducción de oxalatos. Dada la condición de enfermedad rara y su heterogeneidad genética y clínica, no es posible obtener evidencias a través de ensayos clínicos aleatorizados. Por lo tanto, las recomendaciones las establecen grupos de expertos apoyados en publicaciones de acreditado rigor científico. En este sentido, un grupo de expertos europeos (OxalEurope) ha elaborado unas recomendaciones diagnósticas y terapéuticas publicadas en 2012.

Palabras clave: Hiperoxaluria primaria. Estados hiperoxalúricos. Oxalosis. Litiasis renal. Trasplante hepato-renal.

INTRODUCTION

Primary hyperoxaluria (PH) is an autosomal recessive hereditary glyoxylate metabolism disorder in which there is an

excessive production of oxalate. The most common disorder is due to a deficiency of the enzyme alanine: glyoxylate aminotransferase (PH type I), which is specific to hepatic peroxisome^{1.4}. The incidence of PH is difficult to estimate, given that many cases are identified late or are never identified. It has an estimated prevalence of 1-3 per million population and an incidence rate of approximately 1:100,000 births^{5.6}. Higher rates have been reported in historically isolated populations, such as in the Canary Islands, due to a founder effect⁷. It affects at least 1% of the paediatric populations where consanguinity is higher⁸.

OXALIC ACID METABOLISM

Oxalate is a dicarboxylic acid $(C_2O_4H_2)$, molecular weight 90Da) that mainly comes from endogenous metabolism and only a small part comes from the diet. It is produced in the liver from glyoxylate. It is a molecule generated in the intermediate metabolism of glycine, hydroxyproline and glycolate. The detoxification of glyoxylate is mostly carried out by alanine-glyoxylate aminotransferase (AGT) in the human hepatocyte peroxisome, which converts glyoxylate into glycine. Vitamin B6 acts as a cofactor. In normal conditions, only part of the glyoxylate is transformed into oxalate by lactate dehydrogenase (LDH)⁹ (Figure 1). Oxalate cannot be metabolised by mammals, it does not bind to proteins and it is not metabolised. It is filtered by the glomerulus and is also secreted by the tubule, being eliminated unchanged via

the kidneys. Urinary elimination is normally less than 45 mg/ day or $0.45 \text{ mmoles/l}/1.73 \text{ m}^2$ per day (mg are converted to mmoles by multiplying by $0.01136)^{4,10,11}$.

The genetic defects of enzymes that metabolise glyoxylate lead to overproduction of oxalate in the liver; that is, this disease is due to excess production. This is called PH and the term oxalosis applies to tissue deposits.

CLASSIFICATION OF HYPEROXALURIC STATES

The main and most serious cause of hyperoxaluria are hereditary enzyme defects known as PH. In these cases, urinary excretion of oxalate is $>45 \text{mg/day}/1.73 \text{m}^2$ with a frequency $>80^{1.12}$. Furthermore, there are other situations called secondary hyperoxalurias (SHO)¹³. The causes of SHO are the abusive intake of oxalate precursors and an increase in intestinal absorption (enteric hyperoxaluria). In general, these are less severe forms (<70 mg/dl) and do not usually result in systemic oxalosis. Table 1 displays the classification of hyperoxaluric states.

Primary hyperoxaluria

This is an autosomal recessive hereditary glyoxylate metabolism disorder, which is the result of a high production of oxalate in the liver^{2,14,15}. Three types of molecular disorders have been reported. The genes involved are alanine-glyoxylate aminotransferase (*AGXT*) for type 1 PH, (PH-

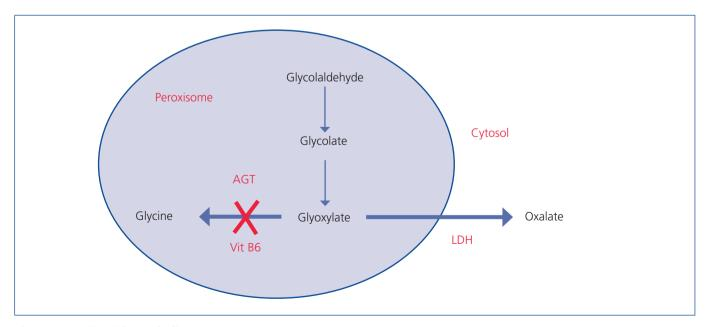

Figure 1. Oxalic acid metabolism.

AGT: alanine-glyoxylate aminotransferase, LDH: lactate dehydrogenase, Vit: vitamin. Disease due to excessive oxalate production.

I), representing 80% of patients who have PH, glyoxylate reductase/hydroxypyruvate reductase (*GRHPR*), located on chromosome 10, for PH-II, and 4-OH-2-oxoglutarate aldolase (*HOGA1*, also known as *DHDPSL*), located on chromosome 9, for PH-III¹⁶.

Primary hyperoxaluria type I

PH-I is caused by a deficiency of AGT, an enzyme that catalyses the transamination of L-alanine and glyoxylate to pyruvate and glycine. It is specifically expressed in the liver of humans and is located in the peroxisome^{4,17-20}. Its deficiency causes an increase in glycolate and oxalate²¹. Cloning of *AGXT* cDNA and knowledge of its three-dimensional structure have provided important information about the protein's functions and the effect of changes in the amino acid sequence in most of the more than 150 mutations reported in PHO²²⁻²⁴.

These mutations result in different phenotypic expressions of the disease due to various molecular mechanisms⁴. Four basic mechanisms have been reported:

- **1.** *Mitochondrial mistargeting:* we can explain this term as "incorrect intracellular protein trafficking", which has no precedents in any other human genetic disease. Protein is located in the mitochondria, where it is inactive, instead of the peroxisome²⁵⁻²⁷. One of the most common forms is Gly170Arg²⁷, described as *missense mutation* (changing a single nucleotide in a codon that encodes a different amino acid). Another missense mutation, F152I, also causes this incorrect intracellular trafficking and peroxisomal AGT deficiency.
- 2. Protein aggregation: this is a common result of missense mutations in conformational diseases. The most common are the $G41R^{28}$ and the *Ile244Thr mutations*²⁰. The latter variant is associated with aggregation and accelerated degradation of AGT due to interaction with molecular "chaperones" (in short, they are proteins that contribute to the folding and three-dimensional conformation of other proteins). In this mutation, for the phenotypic expression to occur, the presence of a Pro11Leu polymorphism is also required on the same allele. This is the disorder reported in the community of the Canary Islands²³, with most families affected coming from the island of La Gomera.
- 3. Abolition of catalytic activity²²: a mechanism that is common to many metabolism errors that affect genes that encode enzymes. Various *missense mutations* (*G82E*, *G41R*, *F152I*) alter the catalytic activity of AGT.
- 4. **Synthesis defect²⁹:** the most common in this group is *c.33Cdup*, and it is defined as *nonsense mutation*, that is, a mutation that results in a stop codon, leading to a truncated protein, which is usually non-functioning.

Table 1. Classification of hyperoxaluric states.

Primary hyperoxaluria: metabolic overproduction

-Type I: alanine: glyoxylate aminotransferase deficiency

- Type II: D-glycerate dehydrogenase deficiency
- Type III: 4-hydroxy-2-oxoglutarate aldolase

Secondary hyperoxaluria

Enteric hyperoxaluria

Extensive intestinal resections with colon intact

- Jejunoileal bypass
- Partial gastrectomy
- Bariatric surgery

Inflammatory bowel disease

- Crohn's disease
- Biliopancreatic disorders (including cystic fibrosis)

Increase of precursors Ethylene glycol intake

Abuse of vitamin C

Colon decolonisation of oxalate metabolising bacteria

Molecular mechanism research will probably lead to a better knowledge of genotype-phenotypic correlations and to research of new therapeutic options.

Primary hyperoxaluria type II

PH-II or L-glyceric aciduria represents around 10% of PH. Deficiency of the enzyme glyoxylate reductase/ hydroxypyruvate reductase (*GRHPR*) induces increased urinary excretion of oxalate and L-glycerate. These patients have a less severe urinary oxalate increase than in PH-I and few develop end-stage renal disease³⁰.

Primary hyperoxaluria type III

It occurs in 10% of PH cases; mutation of the *HOGA1* gene causes deficiency of the mitochondrial enzyme 4-OH-2-oxoglutarate aldolase, which divides 4-OH-2-oxoglutarate into pyruvate and glyoxylate, which in turn is transformed into oxalate by LDH. It occurs with a wide range of urinary oxalate elimination values, but progression to end-stage renal disease has not been reported¹⁶.

Secondary hyperoxaluria

The causes of SHO are summarised in Table 1.

Enteric hyperoxaluria

Oxalate from the diet may be absorbed along the gastrointestinal tract, both by passive diffusion and by active transport. All situations that cause malabsorption of bile salts and fatty acids in the ileum may increase oxalate absorption³¹. This is because upon reaching the colon, they increase the permeability of the colonic mucosa to oxalate, and furthermore calcium binds to fatty acids, leaving oxalate free and soluble and therefore, easily absorbable³²⁻³⁶. Experimental studies have also demonstrated that the acidification of the colon with lactulose significantly increases urinary oxalate excretion³⁷.

As such, inflammatory bowel diseases that occur with steatorrhea^{31,35} and extensive ileal resections³⁸⁻⁴¹ may develop hyperoxaluria and lithiasis whenever the colon is intact³⁵. The increased prevalence of renal lithiasis in cases of pancreatic cystic fibrosis, as well as hypocitraturia, has been related to an increased excretion of renal oxalate. Anecdotally, cases have been reported of renal graft loss due to oxalosis in transplant patients who developed steatorrhea secondary to biliopancreatic disorders⁴³.

Hyperoxaluria and nephrolithiasis have more recently been reported as complications in patients who have undergone bariatric surgery to treat morbid obesity⁴⁴⁻⁴⁶, and even required chronic dialysis in two cases⁴⁶. Therefore, regular monitoring of oxaluria is recommended in the early postoperative stages and in the long term in these patients.

Another important factor that may influence oxalate absorption is the decolonisation of oxalate metabolising bacteria in the colon, with *Oxalobacter formigenes* being the best studied (see below)⁴⁷. The absence of these bacteria causes hyperoxaluria due to an increase in oxalate absorption. Antibiotic use has been suggested as a reason for its eradication.

Abusive intake of precursors

The intentional or accidental intake of ethylene glycol, which is most commonly used as an engine coolant, may cause a severe hyperoxaluric crisis⁴⁸. The toxicity of ethylene glycol is related to its biotransformation to glycolic acid, causing severe normochloraemic acidosis, hyperoxaluria and oxalosis^{49,50}.

Ascorbic acid (vitamin C) is a metabolic precursor of oxalate⁵¹, and it has been demonstrated that its abuse may induce calcium oxalate oversaturation and the complications resulting from its precipitation⁵²⁻⁵⁴.

CLINICAL PRESENTATION

There is considerable heterogeneity in the presentation pattern of the disease and its progression to renal failure⁵⁵. This great

clinical variability is not related to gene mutations or to the degree of residual enzyme activity. g Furthermore, there are factors that inhibit and promote oxalate crystallisation and modulate the genetic pattern, which favours wide clinical heterogeneity.

The most severe forms occur in HPO-I, with childhood forms being reported that appear in the first months of life, for which there is a high early mortality rate. The most common forms appear around the second decade of life and many patients are treated as having recurrent lithiasis, with the condition going years undiagnosed. In fact, HPO is frequently (30%-60%, according to the series) diagnosed after the recurrence of oxalate deposits in the kidney transplant^{3,7,56,57}. This is even more unfortunate whenever the donor is a living donor, as occurred in one case in our patient series⁷. There are less aggressive variants that are diagnosed in adulthood due to the presence of lithiasis and/or nephrocalcinosis, which have long-term survival, even when the patient is on dialysis. There are even elderly patients who do not develop end-stage renal disease^{2,3}.

In cases of HPO-II, the disease is usually less aggressive⁵⁸ and only a small proportion of patients (approximately 20%) develop end-stage renal disease. Cases of HPO-III are even less common (10%) and more benign, although the experience is more limited in these patients^{16,59}.

Recurrent nephrolithiasis, nephrocalcinosis, haematuria, urinary infections and rapid development of renal failure are prominent clinical manifestations. It should be highlighted that nephrocalcinosis is typical and is accompanied by nephrolithiasis or appears on its own (Figure 2).

Although this is a disease with a well-defined identity, given that it is uncommon, in patients with recurrent nephrolithiasis the doctor responsible usually studies the causes of SHO and the most common causes of nephrolithiasis. The differential diagnosis must be based on the following premises:

- Questions about and analysis of potential causes of SHO: intake of glyoxalate precursors and inflammatory bowel diseases or extensive intestinal resections, including bariatric surgery.
- Metabolic lithiases: hypercalciuria (>4mg/kg/day without hypercalcaemia or a glomerular filtration rate [GFR]
 >0.15mg/dl), hypocitraturia (<300mg/24 hours, or a GFR <0.17mg/dl) and hyperuricosuria (>750-800mg/24 hours or a GFR >0.45mg/dl). They do not occur with nephrocalcinosis or develop early renal failure.
- Hypercalcaemic states: sarcoidosis, primary hyperparathyroidism, hypervitaminosis D and milkalkali syndrome. They may occur with lithiasis and nephrocalcinosis, but their differentiating feature is obviously hypercalcaemia, which does not appear in PH.

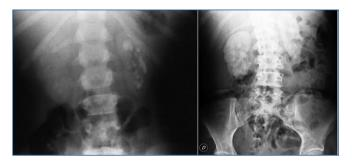

Figure 2. Multiple renal lithiases and nephrocalcinosis in patients with primary hyperoxaluria. Simple abdominal x-ray.

- Type 1 renal tubular acidosis: it may develop lithiasis and nephrocalcinosis if it occurs with hypercalciuria. However, its hallmark is hyperchloraemic metabolic acidosis and hypokalaemia and the development of renal failure is uncommon.
- Cystinuria: less radiopaque characteristic hexagonal crystals in the sediment do not develop nephrocalcinosis and the occurrence of advanced or end-stage renal disease is uncommon.

Lastly, on the basis of clinical data, Table 2 displays the clinical situations in which PH diagnosis must be studied, always in the absence of data that may suggest enteric hyperoxaluria or abnormal precursor intake.

Tissue damage in primary hyperoxaluria: oxalosis

The kidney is the first organ affected, with calcium oxalate aggregates in the urinary space (urolithiasis) and in the renal tissue (nephrocalcinosis) (Figure 3), where there is significant development of interstitial fibrosis and renal failure^{1,60,61}. Once the GFR falls below 30-40ml/min/1.73m², urinary elimination is not capable of maintaining oxalaemia within normal levels (<6µmol/l) and the calcium oxalate saturation threshold may be exceeded whenever levels are greater than 30µmol/l, causing tissue deposits in the form of monohydrates and dihydrates^{62.64}. This phenomenon is called **oxalosis** and produces a significant inflammatory response in the form of granulomas around the crystals.

Extrarenal calcium oxalate deposits have been identified in most tissues and organs, such as the retina, the cardiac muscle, blood vessels, skin, bone and the nervous system^{3,61,62,65}, although they will preferentially occur where the calcium concentration is greatest. The development of cardiomyopathy and conduction disorders, vascular disease with frequent distal necroses⁶⁶, retinopathy, synovitis or high remodelling bone disease⁶⁵ are severe late complications that lead to early mortality.

Table 2. Clinical parameters in which the diagnosis of primary hyperoxaluria must be studied

- Family history of nephrolithiasis
- Infants and children with a first episode of urolithiasis
- Adults with recurring nephrolithiasis associated with early renal failure
 - Especially in patients with a family history of nephrolithiasis
- Any individual with nephrocalcinosis and renal function deterioration
- Presence of monohydrate calcium oxalate crystals in biological fluids or tissues
- Family members of patients with PHO or suspicion of disease
- PH: primary hyperoxaluria.

Once on haemodialysis, tissue oxalate deposits progress spectacularly, and bone tissue is the most affected organ^{65,67}. Patients develop progressive bone pain, disability and skeletal deformities. X-rays show a marked increase in bone density, bones lose their normal structure and osteitis fibrosa cystica type high remodelling lesions are observed, but of an unusual severity^{65,68}.

The study and follow-up with a bone biopsy allowed us to find the starting point of the bone disease and follow its progression in haemodialysis⁶⁵. In the pre-dialysis phase, clinical or radiological manifestations of the bone disease are absent, although emerging peritrabecular oxalosis foci may appear in the histological study (Figure 4A). This appears

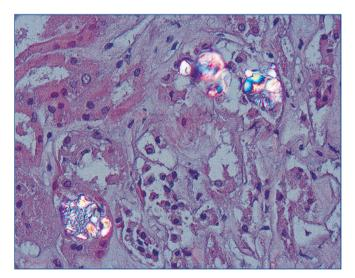

Figure 3. Calcium oxalate deposits in the urinary space and in the renal tissue (HE, polarisation microscope, 200X).

to be the initial deposit site, probably because it is the area with the highest calcium concentration. After one or two years, the lesions develop with unusual severity. There is evidence that the reaction of cells to crystal deposits is one that activates and accelerates bone remodelling, simulating hyperparathyroidism. Giant multinucleated cells that engulf the crystals belong to the macrophage-monocyte series, as well as osteoclasts. The action of this cell group on bone trabeculae adjacent to granulomas would trigger bone resorption. Due to the normal osteoclast-osteoblast coupling, the latter are activated generating a predominantly non-laminar osteoid. The dynamic studies reveal diffuse uptake of tetracyclines in non-laminar osteoid areas. The crystals mainly appear in the medullary space and invade the trabecular area. They are grouped together in the shape of a star or rosette and around them there is a granulomatous reaction to foreign bodies with giant multinucleated cells, macrophages, fibroblasts and medullar fibrosis (Figure 4B). On examination with polarised light, these crystals are highly refractive, appearing fragmented in subunits (Figure 4C)⁶⁵. Serum levels of alkaline phosphatase and parathyroid hormone usually appear to be only slightly increased, in contrast with cases of severe hyperparathyroidism.

We also documented oxalate deposits in other tissues. In one patient with PH and severe polyneuropathy, by electron microscopy, we observed oxalate deposits in Schwann cells and in the myelin sheaths of the peripheral nerve a few months after starting dialysis (Figure 5). In another patient with heart disease, the diagnosis was made due to the presence of oxalate crystals in the subendocardial biopsy (Figure 6), which was later confirmed with DNA analysis. In two other PH patients on haemodialysis, we observed a primary and absolute resistance to treatment with erythropoietin, despite the use of high doses of this hormone. Severe bone oxalosis causes extensive bone marrow occupation by granulomatous tissue and fibrosis that affects erythropoiesis by replacing haematopoietic tissue.^{69,70} However, organs such as the liver were not affected, probably because their intracellular calcium concentration was lower.

DIAGNOSTIC METHODS

Early diagnosis is crucial for preventing end-stage renal disease. As we mentioned previously, a thorough family history, along with oxaluria tests, is essential in suspected cases of PH. Sediment tests may provide additional information with the presence of monohydrate calcium oxalate crystals (whewellite, $CaCO_4$ ·H₂O) in the shape of "dumbbells", which must be distinguished from the typical dihydrate calcium oxalate diamond crystals⁷¹. If the diagnostic suspicion persists, testing glycolate in 24-hour urine and oxalaemia may provide additional information.

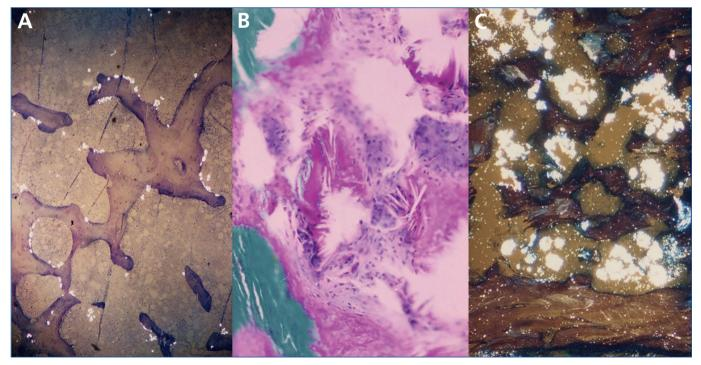

Figure 4. Bone oxalosis.

A) Peritrabecular calcium oxalate deposits (toluidine blue, polarisation microscope, 40X). B) Crystals grouped together in the shape of a star or rosette, around which there is a foreign body granulomatous reaction with giant multinucleated cells, macrophages, fibroblasts and medullary fibrosis (Goldner, 100X). C) Crystals highly refractive in the medullary space, with a surrounding granulomatous reaction (toluidine blue, polarisation microscope, 60X).

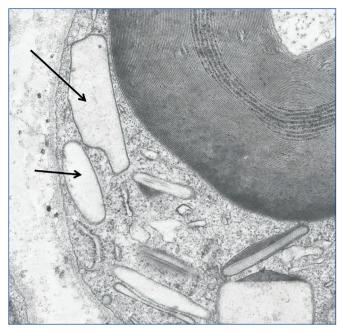

Figure 5. Oxalate deposits in Schwann cells. Schwann cells with translucent oxalate bodies (arrow), some associated with dense structures (lysosomes) (electron microscope X6000). With the permission of Lorenzo et al.: "Normal and pathological morphology".

Although oxalate deposits in tissue usually occur later, the effects on the heart (electrocardiogram and echocardiogram), the fundus of the eye and the skeleton should be studied⁵⁵. Computerised tomography may be very useful for assessing the extent of calcifications and tissue oxalate deposits.

Histological studies that demonstrate the presence of oxalate crystals, especially renal biopsies, may be very useful in uncertain cases.

Genetic analysis is necessary to confirm the diagnosis and categorise the mutational variant. Given that only DNA of peripheral blood is required, the study of common mutations has become the next diagnostic step, once hyperoxaluria has been observed. The enzyme activity of AGT in liver tissue may be useful if the genetic study is inconclusive⁷². Genetic advice and prenatal diagnosis by mutational analysis of the parents are appropriate recommendations.

A PH diagnosis algorithm was recently published by the European guidelines⁷³. Figure 7 displays a simplified diagnostic algorithm guide, which should be adjusted according to individual clinical and demographic circumstances and the tools available in the setting.

Biochemical methods

Testing oxalate in urine is the first step in diagnosing PH. Oxaluria higher than 45mg/day (>0.5mmol/1.73m²/day) in at least two 24-hour urine samples is typical of PH, once causes of SHO have been ruled out^{1,12}. Samples greater than 80-90mg/day are very suggestive of PH-I⁵⁵.

Increased levels of glycolate is typical of PH-I and, although it has a low diagnostic specificity and sensitivity, urinary glycolate values greater than 45mg/day (>0.5mmol/1.73m²/ day) are suggestive of PH-I^{12,55,74}.

Increased levels of L-glycerate is indicative of PH-II. The extreme rarity of PH-II forms means that glycerate in urine can only be tested in hospitals that are highly specialised in the analysis of organic acids⁷⁵.

In infants and young children, in whom urine collection is difficult, an isolated sample in the morning may be a good guide. These results must be interpreted in accordance with reference values for the patient's age^{1,75,76}.

Serum oxalate values remain within the normal range until renal filtration falls below approximately 45ml/min. Given the wide range of values, there is no reliable threshold for establishing the diagnosis. For values higher than 50μ Mol/l, the disease must be studied and values greater than 100μ Mol/l are very suggestive of PHO^{55,62,76,77}.

Histological diagnosis

An abundance of oxalate crystals in the renal biopsy is indicative of PH, particularly if they appear in the

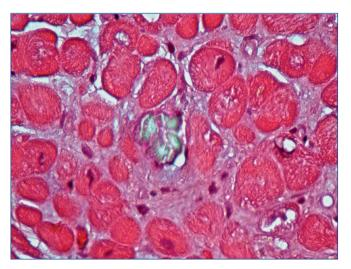

Figure 6. Oxalate deposits in subendocardial tissue (HE, polarisation microscope, 20X).

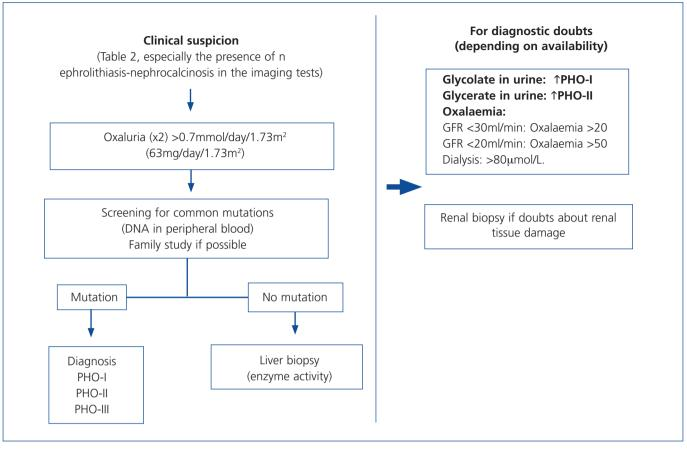

Figure 7. Primary hyperoxaluria diagnostic algorithm. GFR: glomerular filtration rate, PH: primary hyperoxaluria.

interstitium, surrounded by a strong inflammatory reaction in the form of foreign body granulomas. It is not uncommon for these deposits to appear in a transplanted kidney and for them to provide a late diagnosis of the underlying disease⁷. In advanced cases of dialysis patients with high-remodelling bone disease images, the bone biopsy has provided the definitive diagnosis, showing the typical granulomatous reactions surrounding oxalate deposits^{7,65}.

DNA analysis

The diagnosis of PH must be confirmed with a DNA analysis of the AGT gene (*AGXT*), which furthermore provides information about the type of mutation and polymorphisms affecting patients^{18,20,23,78-80}. When there are potential non-common mutations, genetic analysis of immediate family members is necessary. Given that DNA analysis is a non-invasive method, it has become a preferred diagnostic test when there is a clinical and biochemical suspicion of PH, and is also used for the prenatal test and diagnosis of other family members once the mutation is known.

Enzyme diagnosis

A liver biopsy is indicated when no mutation is found in the *AGXT*, GRHPR or HOGA1 genes, in order to completely rule out the known variants of PH. The levels of AGT enzyme activity in PH-I patients is quite variable, particularly in those affected by the *mistargeting* mutation, where AGT is present in the mitochondria. In this case, immunohistochemical analysis may provide the enzyme's subcellular location^{81,82}.

Prenatal diagnosis

Given that AGT is only expressed in the liver, enzyme tests carried out in the amniotic fluid are not useful. However, through DNA analysis in pregnant women and relatives, we can know the prenatal diagnosis of the most common mutations⁸³. This is the most useful diagnostic procedure, since it makes analysis of the *AGXT* gene possible from amniotic fluid cells or by biopsy of chorionic villi. It is likely that these molecular techniques will become the main PH diagnostic method, since it can be carried out with DNA from any body cell and provides less ambiguous information than determining enzyme activity in a liver biopsy.

TREATMENT

General measurements

Treatment must be introduced at an early stage and it is aimed at decreasing urinary saturation of calcium oxalate by increasing fluid intake and using urinary crystallisation inhibitors⁸⁴. Fluid intake must be greater than 31/m²/day⁸⁵ and urinary pH must be maintained between 6.2 and 6.8. These general measurements are applicable to all hyperoxaluric states and their effectiveness will depend on the extent of the problem. As such, in severe cases of PH, it is usually very limited⁵⁵.

The recommended crystallisation inhibitor regimens are as follows:

- Potassium citrate: it forms complexes with calcium, decreasing calcium oxalate precipitation and it increases urinary pH⁸⁶. A daily potassium citrate dose of 0.1-0.15g/ kg is recommended^{12,55,86,87}. In cases of renal failure, potassium citrate must be replaced by sodium citrate⁸⁸. Thiazides (in combination with potassium citrate) may be a useful supplement for reducing calciuria and increasing urinary volume⁸⁹.
- Orthophosphate: it can be administered in doses of 30-40mg/kg/day⁹⁰.
- Magnesium: it is a known inhibitor of mineralisation and furthermore, it reduces oxalate absorption when it is administered along with food. The recommended dose⁹¹ is 500mg/day/m².

The use of vitamin D analogues may have an adverse effect on these patients, due to an increase in calcium absorption and, as a result, they may cause an oversaturation of calcium oxalate⁹².

A gastrostomy tube may be required in infants and small children to achieve these objectives⁵⁵.

Diet

The reduction of oxalate intake is not very useful in PH, given that the endogenous oxalate source remains; however, it may be more useful in cases of enteric hyperoxaluria. The foods richest in oxalate are: nuts, plums, chocolate, tea, Coca-Cola, beetroot, strawberries, etc.

Calcium intake must not be restricted, since intestinal oxalate absorption increases as a result of it⁹³.

The excessive intake of vitamin C must be avoided, particularly in dialysis patients, since ascorbic acid may be metabolised directly to calcium oxalate⁵².

Although mammals cannot metabolise oxalate, other living beings have enzymes such as oxalate oxidase and oxalate decarboxylase, which are capable of degrading it and they may provide a new solution for preventing the accumulation of oxalate in PHO^{94,95}. In this regard, intestinal colonisation with *Oxalobacter formigenes*, a bacteria that metabolises oxalate, has shown promising results in rat models with PH and in some pilot studies on patients^{47,96}.

For patients with intestinal flora disorders, the use of probiotics (food with living microorganisms added that remain active in the intestine) may be beneficial. These bacteria use intestinal oxalate as a source of energy and prevent their absorption. A combination of lactic acid-producing lactobacilli has been used in patients with enteric hyperoxaluria, both inflammatory and secondary to intestinal resections, with a reduction in oxaluria and oxalocalcic saturation being demonstrated^{97,98}. In rat models with high oxalate diets, *Oxalobacter formigenes* supplements significantly reduced oxaluria. It has also been observed that *Oxalobacter formigenes* interacts with the colonic mucosa, favouring excretion/secretion of oxalate from the blood to the intestine.⁹⁹

Pyridoxine

Pyridoxine (vitamin B6) is perhaps the only method capable of effectively reducing oxalate production, but it is only applicable to cases of PH-I. Pyridoxal-5-phosphate is a form of vitamin B6 that acts as an AGT cofactor, increasing transamination of glyoxylate (oxalate precursor) to glycine. The recommended dose is 5mg/kg/day up to a maximum of 20mg/kg/day¹⁰⁰. However, the safety of these doses is not well-known and cases of sensory neuropathy have been reported, and as such, it is recommended not to exceed 1g/day in adults and correct this dose for children and infants. Response is considered to be a >30% decrease in oxaluria after three months of treatment at the maximum dose^{2,3}. Milliner et al.⁹⁰ reported the efficacy of longterm treatment with orthophosphate and pyridoxine, reducing urinary crystallisation of calcium oxalate in 25 patients with PH and maintained renal function. 75% of patients remained without dialysis 20 years after treatment, with renal function having decreased by an average of 1.4ml/min/1.73m² per year. From the molecular perspective, there is a patient subgroup who carry one or two copies of G170Arg and Phe152Ile, whose mutation leads to the abnormal mistargeting of AGT to the mitochondria and which has demonstrated a better response to pyridoxine¹⁰¹⁻¹⁰⁴.

Surgical management of urolithiasis

Management of lithiasis in PH involves the normal concomitant presence of nephrocalcinosis. Treatment with

lithotripsy involves the risk of applying shock waves to areas of nephrocalcinosis. As such, endoluminal endoscopic management is usually the treatment of choice, while open surgery is exceptional in this field^{105,106}.

Dialysis

Once renal failure has been established, all the general measures mentioned are usually ineffective and renal replacement therapy must be planned. Haemodialysis and, even more so, peritoneal dialysis have demonstrated that they are ineffective at clearing oxalate generated in PHO^{107,108}. Oxalate is a small molecule, easily filtered, but the quantity of oxalate produced by the liver in PH may be significantly higher (350-600 mg/dl per day) than the clearance capacity of conventional dialysis (80-180 mg/dl in adults), resulting in a daily calcium oxalate deposit of 180-360mg/ day^{63,77,107-110}. Ideally, serum levels should be maintained below 30μ Mol/l⁶². From these studies, it appears that in order to achieve oxalate balance in haemodialysis, the sessions should be extended from 13 to 15 hours, which is impractical. Therefore, dialysis must be used while the patient is waiting for a transplant, with high-efficacy and intensive dialysis protocols being applied^{7,111}.

Renal transplantation

The isolated use of renal transplantation has yielded unfortunate results. After implantation, the recurrence of nephrocalcinosis is normal, especially in cases of delayed renal function or episodes of rejection, and as such, we should consider it as a temporary or maintenance solution while liver transplantation is being planned^{1,7,8,84,112,113}. PH has frequently been diagnosed after renal transplantation, with the appearance of oxalate deposits and an early loss of graft for this reason. These situations have even been documented in unfortunate cases of living donors, where PH had not been diagnosed⁷.

Therefore, given the high risk of rapid development of nephrocalcinosis, isolated renal transplantation should be reserved for less severe forms of PH, with a reasonable good response to conservative measures and vitamin B6. In these cases, renal failure appears in older age and progresses very slowly. Early transplantation (in the "pre-dialysis" phase) is a difficult decision, given the uncertainty of renal damage progression, with a better option being to schedule it as soon as possible after dialysis has begun. The living donor option is clearly advised against given the poor prognosis of isolated renal transplantation, although it may be considered in very specific exceptional circumstances.

The occurrence of nephrocalcinosis in a functioning graft is due to the rapid liberation of systemic calcium oxalate deposits. As such, it is key to apply an aggressive pre- and immediate post-transplant protocol, maximising the immunosuppressant protocol, minimising cold ischaemia time and maintaining fluid diuresis. Likewise, early and intensive (daily) dialysis support should be provided and all the anti-lithogenic measures described should be introduced (pyridoxine, crystallisation inhibitors and thiazide diuretics)^{7,114}. During the subsequent follow-up, regular monitoring of oxaluria and potential tissue oxalate overload with diagnostic imaging techniques is essential.

Liver and renal transplantation

Once there is a firm diagnosis of PH, the priority and potentially curative treatment is liver transplantation^{7,115}. Given that the normal situation is advanced and irreversible renal deterioration, the indication is dual liver and renal transplantation.¹ The first combined liver and renal transplantation successfully carried out for treating PH was published by Watts et al. in 1987¹¹⁶. Since then, a considerable number of publications have demonstrated that simultaneous liver and renal transplantation is the treatment of choice in patients with advanced renal damage, even in infants^{7,84,117-121}. Data obtained from the European Transplant Registry on PH demonstrated a good patient survival rate: 80% after 5 years and 68% after 10 years¹¹⁹. It should be highlighted that transplantation should be scheduled early, with a GFR between 15 and 30ml/min/1.73m², in order to avoid oxalate tissue deposits.

Other transplantation alternatives have also been reported for special situations. Split living donor liver donation involves risks for the donor, and the amount of liver transplanted may be insufficient for preventing renal oxalate overload from the remaining liver. This option is currently advised against, being reserved only for exceptional circumstances.

The sequential transplantation alternative requires two donors, but it is less aggressive from the surgical perspective. If the GFR is higher than 15-20ml/min, the option is liver transplantation first and subsequent renal assessment. If the GFR is <15-20ml/min, the option is renal transplantation first. This may be considered in cases of advanced renal damage, but when progression has been very slow, normally in patients older than 50-60 years of age.

Early liver transplantation

The rapid progression of oxalosis, once renal failure has been established, indicates that liver transplantation should be performed prior to the development of the latter, thus avoiding the need for dual transplantation. Early liver transplantation, that is, before there is irreversible kidney damage, should be the option of choice in severe cases if we have an accurate and early diagnosis^{7,122-126}. This alternative would have to be applied with renal function between 20 and 50ml/min¹¹⁵. Likewise, based

on previous considerations about serum oxalate levels and their saturation threshold, patients with oxalaemias >50 μ mol/l if the GFR is <20ml/min, or >20 μ mol/l if the GFR is <30ml/min, should be considered potential candidates for liver transplantation^{62,64}.

Table 3 summarises the PH transplantation methods and potential indications are suggested.

Molecular therapy prospects

Recent advances in the molecular mechanisms of the disease have made the development of animal genetic models and *in vivo* experimentation of effective and non-invasive therapeutic approaches possible.

Genetic therapy

Hereditary diseases such as PH may be resolved by providing the normal gene sequence to defective cells. The problem would be that hepatocytes not reached would continue generating oxalate, thus overloading the kidneys. The development of viral vectors with high hepatic tropism and a low immune response may contribute to genetic therapy being a realistic option for PH in the future¹²⁸.

Chemical "chaperones" and therapy for regulating "proteostasis"

The term "proteostasis" is used to define homeostasis of intracellular proteins. Therefore, it combines concepts of folding and protein stability, degradation, intracellular traffic and expression of protein regulation systems. This complex and highly regulated network determines the intracellular destination of proteins¹²⁹. Recent studies have demonstrated that small organic components called "chaperones", may be involved in protein folding abnormalities, mitochondrial mistargeting and AGT aggregation and degradation processes^{23,78,130}, resulting in PH presentation variants.

Cell transplantation

Partial liver transplantation failed to provide a sufficient reduction in oxalate production to prevent PH-I¹¹⁹. However, liver cell transplantation is a promising alternative, which is being studied in liver metabolism genetic defects including

Isolated kidney transplant	Early: not appropriate due to the uncertainty of renal deterioration in slowly progressing cases. If there is rapid renal deterioration or the patient is on dialysis, the best option is dua transplantation. It may be considered in cases of slow renal deterioration, usually in older patients.
Simultaneous liver-kidney transplant	The best option in patients with advanced renal failure or on dialysis. It should be carried out at the earliest possible stage (GFR 15-20ml/min). The donor must obviously always be deceased.
(Split) partial liver transplant	Not recommended, due to the liver's excess residual oxalate production. Transplantation would be from a living donor and would be carried out using one of 3 methods: partial liver (when GFR >15-20ml/min), simultaneous liver-kidney or sequential liver-kidney. Consider in exceptional and critical situations.
Isolated liver transplant	Ideal when there is not yet advanced renal failure (GFR >20ml/min) in young adults or children.
Sequential liver and kidney transplant	This option requires two donors, but it is less aggressive from the surgical perspective. If GFR >15-20ml/min, the option is liver first and assessment of subsequent kidney progression. If GFR <15-20ml/min, the option is kidney first. Consider in cases of advanced kidney damage but with very slow progression.

PH-I^{131,132}. Transplantation of hepatocytes is a minimally invasive procedure, although the number of healthy hepatocytes injected in a single session is not sufficient for correcting a high oxalate production by native hepatocytes. In our experiments with mice models with PH-I, we calculated that approximately 40% of hepatocytes need to be transferred in order to reverse the hyperoxaluric phenotype¹²⁸.

Conflicts of interest

The authors declare that they have no conflicts of interest related to the contents of this article.

Acknowledgements

This study was financed by: PROYECTO FIS PI070963 (Instituto de Salud Carlos III, and Fondos FEDER), RedInRen RD12/0021/0008, and SAF2011-23933 (MINECO project). One author (A. Torres) is a member of RedInRen (Red de Investigación Renal). One author (E Salido) is a member of CIBERER (Centro de Investigación Biomedica en Red de Enfermedades Raras).

REFERENCES

- 1. Cochat P, Rumsby G. Primary Hyperoxaluria. N Engl J Med 2013;369(7):649-58.
- 2. Hoppe B, Beck BB, Milliner DS. The primary hyperoxalurias. Kidney Int 2009;75(12):1264-71.
- 3. Leumann E, Hoppe B. The primary hyperoxalurias. J Am Soc Nephrol 2001;12(9):1986-93.
- 4. Salido E, Pey AL, Rodriguez R, Lorenzo V. Primary hyperoxalurias: disorders of glyoxylate detoxification. Biochim Biophys Acta 2012;1822(9):1453-64.
- van Woerden CS, Groothoff JW, Wanders RJ, Davin JC, Wijburg FA. Primary hyperoxaluria type 1 in The Netherlands: prevalence and outcome. Nephrol Dial Transplant 2003;18(2):273-9.
- Cochat P, Deloraine A, Rotily M, Olive F, Liponski I, Deries N. Epidemiology of primary hyperoxaluria type 1. Societe de Nephrologie and the Societe de Nephrologie Pediatrique. Nephrol Dial Transplant 1995;10 Suppl 8:3-7.
- Lorenzo V, Alvarez A, Torres A, Torregrosa V, Hernandez D, Salido E. Presentation and role of transplantation in adult patients with type 1 primary hyperoxaluria and the I244T AGXT mutation: Single-center experience. Kidney Int 2006;70(6):1115-9.
- Harambat J, van Stralen KJ, Espinosa L, Groothoff JW, Hulton SA, Cerkauskiene R, et al. Characteristics and outcomes of children with primary oxalosis requiring renal replacement therapy. Clin J Am Soc Nephrol 2012;7(3):458-65.
- 9. Williams AW, Wilson DM. Dietary intake, absorption, metabolism, and excretion of oxalate. Semin Nephrol 1990;10(1):2-8.

reviews

- 11. Knight J, Jiang J, Assimos DG, Holmes RP. Hydroxyproline ingestion and urinary oxalate and glycolate excretion. Kidney Int 2006;70(11):1929-34.
- 12. Hoppe B. An update on primary hyperoxaluria. Nat Rev Nephrol 2012;8(8):467-75.
- Hoppe B, Leumann E, von UG, Laube N, Hesse A. Diagnostic and therapeutic approaches in patients with secondary hyperoxaluria. Front Biosci 2003;8:e437-43.
- 14. Danpure CJ, Rumsby G. Molecular aetiology of primary hyperoxaluria and its implications for clinical management. Expert Rev Mol Med 2004;6(1):1-16.
- 15. Harambat J, Fargue S, Bacchetta J, Acquaviva C, Cochat P. Primary hyperoxaluria. Int J Nephrol 2011;2011:864580.
- Monico CG, Rossetti S, Belostotsky R, Cogal AG, Herges RM, Seide BM, et al. Primary hyperoxaluria type III gene HOGA1 (formerly DHDPSL) as a possible risk factor for idiopathic calcium oxalate urolithiasis. Clin J Am Soc Nephrol 2011;6(9):2289-95.
- 17. Danpure CJ. Molecular aetiology of primary hyperoxaluria type 1. Nephron Exp Nephrol 2004;98(2):e39-44.
- Danpure CJ. Molecular etiology of primary hyperoxaluria type 1: new directions for treatment. Am J Nephrol 2005;25(3):303-10.
- 19. Salido E, Pey AL, Rodriguez R, Lorenzo V. Primary hyperoxalurias: disorders of glyoxylate detoxification. Biochim Biophys Acta 2012;1822(9):1453-64.
- 20. Santana A, Torres A, Salido E. [Molecular pathology of primary hyperoxaluria]. Nefrologia 2003;23 Suppl 1:90-7.
- Cellini B, Bertoldi M, Montioli R, Paiardini A, Borri VC. Human wild-type alanine:glyoxylate aminotransferase and its naturally occurring G82E variant: functional properties and physiological implications. Biochem J 2007;408(1):39-50.
- Cellini B, Montioli R, Voltattorni CB. Human liver peroxisomal alanine:glyoxylate aminotransferase: characterization of the two allelic forms and their pathogenic variants. Biochim Biophys Acta 2011;1814(11):1577-84.
- Santana A, Salido E, Torres A, Shapiro LJ. Primary hyperoxaluria type 1 in the Canary Islands: a conformational disease due to I244T mutation in the P11L-containing alanine:glyoxylate aminotransferase. Proc Natl Acad Sci U S A 2003;100(12):7277-82.
- Williams EL, Acquaviva C, Amoroso A, Chevalier F, Coulter-Mackie M, Monico CG, et al. Primary hyperoxaluria type 1: update and additional mutation analysis of the AGXT gene. Hum Mutat 2009;30(6):910-7.
- 25. Danpure CJ. Primary hyperoxaluria type 1: AGT mistargeting highlights the fundamental differences between the peroxisomal and mitochondrial protein import pathways. Biochim Biophys Acta 2006;1763(12):1776-84.
- Danpure CJ, Cooper PJ, Wise PJ, Jennings PR. An enzyme trafficking defect in two patients with primary hyperoxaluria type 1: peroxisomal alanine/glyoxylate aminotransferase rerouted to mitochondria. J Cell Biol 1989;108(4):1345-52.
- Purdue PE, Allsop J, Isaya G, Rosenberg LE, Danpure CJ. Mistargeting of peroxisomal L-alanine:glyoxylate aminotransferase to mitochondria in primary hyperoxaluria patients depends upon

activation of a cryptic mitochondrial targeting sequence by a point mutation. Proc Natl Acad Sci U S A 1991;88(23):10900-4.

- Danpure CJ, Purdue PE, Fryer P, Griffiths S, Allsop J, Lumb MJ, et al. Enzymological and mutational analysis of a complex primary hyperoxaluria type 1 phenotype involving alanine:glyoxylate aminotransferase peroxisome-to-mitochondrion mistargeting and intraperoxisomal aggregation. Am J Hum Genet 1993;53(2):417-32.
- 29. Williams EL, Kemper MJ, Rumsby G. A de novo mutation in the AGXT gene causing primary hyperoxaluria type 1. Am J Kidney Dis 2006;48(3):481-3.
- Seargeant LE, deGroot GW, Dilling LA, Mallory CJ, Haworth JC. Primary oxaluria type 2 (L-glyceric aciduria): a rare cause of nephrolithiasis in children. J Pediatr 1991;118(6):912-4.
- 31. Dobbins JW, Binder HJ. Effect of bile salts and fatty acids on the colonic absorption of oxalate. Gastroenterology 1976;70(6):1096-100.
- 32. Bobrowski AE, Langman CB. Hyperoxaluria and systemic oxalosis: current therapy and future directions. Expert Opin Pharmacother 2006;7(14):1887-96.
- 33. Caspary WF. Enteric hyperoxaluria. N Engl J Med 1977;296(23):1357.
- 34. Caspary WF. Intestinal oxalate absorption. I. Absorption in vitro. Res Exp Med (Berl) 1977;171(1):13-24.
- 35. Dobbins JW, Binder HJ. Importance of the colon in enteric hyperoxaluria. N Engl J Med 1977;296(6):298-301.
- 36. Earnest DL. Enteric hyperoxaluria. Adv Intern Med 1979;24:407-27.
- 37. Diamond KL, Fox CC, Barch DH. Role of cecal pH in intestinal oxalate absorption in the rat. J Lab Clin Med 1988;112(3):352-6.
- Canos HJ, Hogg GA, Jeffery JR. Oxalate nephropathy due to gastrointestinal disorders. Can Med Assoc J 1981;124(6):729-33.
- 39. Hofmann AF, Schmuck G, Scopinaro N, Laker MF, Sherr HP, Lorenzo D, et al. Hyperoxaluria associated with intestinal bypass surgery for morbid obesity: occurrence, pathogenesis and approaches to treatment. Int J Obes 1981;5(5):513-8.
- Hofmann AF, Laker MF, Dharmsathaphorn K, Sherr HP, Lorenzo D. Complex pathogenesis of hyperoxaluria after jejunoileal bypass surgery. Oxalogenic substances in diet contribute to urinary oxalate. Gastroenterology 1983;84(2):293-300.
- 41. Lindsjo M, Danielson BG, Fellstrom B, Lithell H, Ljunghall S. Intestinal absorption of oxalate and calcium in patients with jejunoileal bypass. Scand J Urol Nephrol 1989;23(4):283-9.
- 42. Terribile M, Capuano M, Cangiano G, Carnovale V, Ferrara P, Petrarulo M, et al. Factors increasing the risk for stone formation in adult patients with cystic fibrosis. Nephrol Dial Transplant 2006;21(7):1870-5.
- 43. Cuvelier C, Goffin E, Cosyns JP, Wauthier M, de Strihou CY. Enteric hyperoxaluria: a hidden cause of early renal graft failure in two successive transplants: spontaneous late graft recovery. Am J Kidney Dis 2002;40(1):E3.
- 44. Mole DR, Tomson CR, Mortensen N, Winearls CG. Renal complications of jejuno-ileal bypass for obesity. QJM 2001;94(2):69-77.
- 45. Moller T, Muller G, Schutte W, Rogos R, Schneider W. [Oxalic acid resorption in patients with resection of the small intestine, jejunoileal bypass, Crohn disease and chronic pancreatitis]. Dtsch Z Verdau Stoffwechselkr 1987;47(3):113-8.

- Nelson WK, Houghton SG, Milliner DS, Lieske JC, Sarr MG. Enteric hyperoxaluria, nephrolithiasis, and oxalate nephropathy: potentially serious and unappreciated complications of Roux-en-Y gastric bypass. Surg Obes Relat Dis 2005;1(5):481-5.
- Hoppe B, Beck B, Gatter N, von Unruh G, Tischer A, Hesse A, et al. Oxalobacter formigenes: a potential tool for the treatment of primary hyperoxaluria type 1. Kidney Int 2006;70(7):1305-11.
- 48. Kruse JA. Methanol and ethylene glycol intoxication. Crit Care Clin 2012;28(4):661-711.
- Pomara C, Fiore C, D'Errico S, Riezzo I, Fineschi V. Calcium oxalate crystals in acute ethylene glycol poisoning: a confocal laser scanning microscope study in a fatal case. Clin Toxicol (Phila) 2008;46(4):322-4.
- Samarneh MM, Shtaynberg N, Goldman M, Epstein E, Kleiner M, El-Sayegh S. Severe oxalosis with systemic manifestations. J Clin Med Res 2012;4(1):56-60.
- 51. Simpson GL, Ortwerth BJ. The non-oxidative degradation of ascorbic acid at physiological conditions. Biochim Biophys Acta 2000;1501(1):12-24.
- Canavese C, Petrarulo M, Massarenti P, Berutti S, Fenoglio R, Pauletto D, et al. Long-term, low-dose, intravenous vitamin C leads to plasma calcium oxalate supersaturation in hemodialysis patients. Am J Kidney Dis 2005;45(3):540-9.
- 53. Wong K, Thomson C, Bailey RR, McDiarmid S, Gardner J. Acute oxalate nephropathy after a massive intravenous dose of vitamin C. Aust N Z J Med 1994;24(4):410-1.
- 54. Nasr SH, Kashtanova Y, Levchuk V, Markowitz GS. Secondary oxalosis due to excess vitamin C intake. Kidney Int 2006;70(10):1672.
- Cochat P, Hulton SA, Acquaviva C, Danpure CJ, Daudon M, De Marchi M, et al. Primary hyperoxaluria type 1: indications for screening and guidance for diagnosis and treatment. Nephrol Dial Transplant 2012;27(5):1729-36.
- 56. Skinner R, Tomson CR, Tapson JS. Long term survival on haemodialysis in primary hyperoxaluria. Int J Artif Organs 1990;13(7):412-5.
- 57. van Woerden CS, Groothoff JW, Wijburg FA, Waterham HR, Wanders RJ, Janssen MJ, et al. Primary hyperoxaluria remains undiagnosed in patients with hyperoxaluria and recurrent urolithiasis. Clin Chem 2007;53(8):1553-5.
- Milliner DS, Wilson DM, Smith LH. Phenotypic expression of primary hyperoxaluria: comparative features of types I and II. Kidney Int 2001;59(1):31-6.
- Belostotsky R, Seboun E, Idelson GH, Milliner DS, Becker-Cohen R, Rinat C, et al. Mutations in DHDPSL are responsible for primary hyperoxaluria type III. Am J Hum Genet 2010;87(3):392-9.
- 60. Cochat P, Fargue S, Bacchetta J, Bertholet-Thomas A, Sabot JF, Harambat J. [Primary hyperoxaluria]. Nephrol Ther 2011;7(4):249-59.
- 61. Lorenz EC, Michet CJ, Milliner DS, Lieske JC. Update on oxalate crystal disease. Curr Rheumatol Rep 2013;15(7):340.
- 62. Hoppe B, Kemper MJ, Bokenkamp A, Portale AA, Cohn RA, Langman CB. Plasma calcium oxalate supersaturation in children with primary hyperoxaluria and end-stage renal failure. Kidney Int 1999;56(1):268-74.
- 63. Marangella M, Petrarulo M, Vitale C, Daniele PG, Sammartano S, Cosseddu D, et al. Serum calcium oxalate saturation in patients on maintenance haemodialysis for primary hyperoxaluria or oxalosisunrelated renal diseases. Clin Sci (Lond) 1991;81(4):483-90.

- Marangella M, Cosseddu D, Petrarulo M, Vitale C, Linari F. Thresholds of serum calcium oxalate supersaturation in relation to renal function in patients with or without primary hyperoxaluria. Nephrol Dial Transplant 1993;8(12):1333-7.
- 65. Lorenzo V, Torres A, Hernandez D. Evolución de la enfermedad ósea en pacientes con hiperoxaluria primaria. Nefrologia 1990;1:53-60.
- Baethge BA, Sanusi ID, Landreneau MD, Rohr MS, McDonald JC. Livedo reticularis and peripheral gangrene associated with primary hyperoxaluria. Arthritis Rheum 1988;31(9):1199-203.
- 67. Gherardi G, Poggi A, Sisca S, Calderaro V, Bonucci E. Bone oxalosis and renal osteodystrophy. Arch Pathol Lab Med 1980;104(2):105-11.
- Julian BA, Faugere MC, Malluche HH. Oxalosis in bone causing a radiographical mimicry of renal osteodystrophy. Am J Kidney Dis 1987;9(5):436-40.
- Lorenzo V, Hernandez D, Dominguez M, Rodriguez A, Torres A. Oxalosis as a cause of absolute resistance to rHuEpo in chronic haemodialysis patients. Nephrol Dial Transplant 1992;7(11):1163-4.
- 70. Sahin G, Acikalin MF, Yalcin AU. Erythropoietin resistance as a result of oxalosis in bone marrow. Clin Nephrol 2005;63(5):402-4.
- 71. Daudon M, Jungers P, Bazin D. Peculiar morphology of stones in primary hyperoxaluria. N Engl J Med 2008;359(1):100-2.
- 72. Rumsby G. An overview of the role of genotyping in the diagnosis of the primary hyperoxalurias. Urol Res 2005;33(5):318-20.
- 73. Milliner DS. The primary hyperoxalurias: an algorithm for diagnosis. Am J Nephrol 2005;25(2):154-60.
- Marangella M, Petrarulo M, Bianco O, Vitale C, Finocchiaro P, Linari F. Glycolate determination detects type I primary hyperoxaluria in dialysis patients. Kidney Int 1991;39(1):149-54.
- Dietzen DJ, Wilhite TR, Kenagy DN, Milliner DS, Smith CH, Landt M. Extraction of glyceric and glycolic acids from urine with tetrahydrofuran: utility in detection of primary hyperoxaluria. Clin Chem 1997;43(8 Pt 1):1315-20.
- Barratt TM, Kasidas GP, Murdoch I, Rose GA. Urinary oxalate and glycolate excretion and plasma oxalate concentration. Arch Dis Child 1991;66(4):501-3.
- 77. Marangella M, Petrarulo M, Cosseddu D, Vitale C, Linari F. Oxalate balance studies in patients on hemodialysis for type I primary hyperoxaluria. Am J Kidney Dis 1992;19(6):546-53.
- 78. Pey AL, Salido E, Sanchez-Ruiz JM. Role of low native state kinetic stability and interaction of partially unfolded states with molecular chaperones in the mitochondrial protein mistargeting associated with primary hyperoxaluria. Amino Acids 2011;41(5):1233-45.
- Purdue PE, Lumb MJ, Fox M, Griffo G, Hamon-Benais C, Povey S, et al. Characterization and chromosomal mapping of a genomic clone encoding human alanine:glyoxylate aminotransferase. Genomics 1991;10(1):34-42.
- Takada Y, Kaneko N, Esumi H, Purdue PE, Danpure CJ. Human peroxisomal L-alanine: glyoxylate aminotransferase. Evolutionary loss of a mitochondrial targeting signal by point mutation of the initiation codon. Biochem J 1990;268(2):517-20.
- 81. Rumsby G, Weir T, Samuell CT. A semiautomated alanine:glyoxylate aminotransferase assay for the tissue diagnosis of primary hyperoxaluria type 1. Ann Clin Biochem 1997;34(Pt 4):400-4.
- Danpure CJ, Jennings PR, Fryer P, Purdue PE, Allsop J. Primary hyperoxaluria type 1: genotypic and phenotypic heterogeneity. J Inherit Metab Dis 1994;17(4):487-99.

- 83. Rumsby G. Experience in prenatal diagnosis of primary hyperoxaluria type 1. J Nephrol 1998;11 Suppl 1:13-4.
- 84. Scheinman JI. Primary hyperoxaluria: therapeutic strategies for the 90's. Kidney Int 1991;40(3):389-99.
- Borghi L, Meschi T, Amato F, Briganti A, Novarini A, Giannini A. Urinary volume, water and recurrences in idiopathic calcium nephrolithiasis: a 5-year randomized prospective study. J Urol 1996;155(3):839-43.
- Leumann E, Hoppe B, Neuhaus T. Management of primary hyperoxaluria: efficacy of oral citrate administration. Pediatr Nephrol 1993;7(2):207-11.
- Rodgers A, Allie-Hamdulay S, Jackson G. Therapeutic action of citrate in urolithiasis explained by chemical speciation: increase in pH is the determinant factor. Nephrol Dial Transplant 2006;21(2):361-9.
- Marangella M, Bagnis C, Bruno M, Vitale C, Petrarulo M, Ramello A. Crystallization inhibitors in the pathophysiology and treatment of nephrolithiasis. Urol Int 2004;72 Suppl 1:6-10.
- Pak CY, Heller HJ, Pearle MS, Odvina CV, Poindexter JR, Peterson RD. Prevention of stone formation and bone loss in absorptive hypercalciuria by combined dietary and pharmacological interventions. J Urol 2003;169(2):465-9.
- Milliner DS, Eickholt JT, Bergstralh EJ, Wilson DM, Smith LH. Results of long-term treatment with orthophosphate and pyridoxine in patients with primary hyperoxaluria. N Engl J Med 1994;331(23):1553-8.
- 91. Zimmermann DJ, Voss S, von Unruh GE, Hesse A. Importance of magnesium in absorption and excretion of oxalate. Urol Int 2005;74(3):262-7.
- Marangella M, Vitale C, Cosseddu D, Petrarulo M, Linari F. Effects of oral and intravenous calcitriol on serum calcium oxalate saturation in dialysis patients. Clin Sci (Lond) 1993;85(3):309-14.
- von Unruh GE, Voss S, Sauerbruch T, Hesse A. Dependence of oxalate absorption on the daily calcium intake. J Am Soc Nephrol 2004;15(6):1567-73.
- 94. Hatch M, Freel RW. The roles and mechanisms of intestinal oxalate transport in oxalate homeostasis. Semin Nephrol 2008;28(2):143-51.
- 95. Grujic D, Salido EC, Shenoy BC, Langman CB, McGrath ME, Patel RJ, et al. Hyperoxaluria is reduced and nephrocalcinosis prevented with an oxalate-degrading enzyme in mice with hyperoxaluria. Am J Nephrol 2009;29(2):86-93.
- Hoppe B, Groothoff JW, Hulton SA, Cochat P, Niaudet P, Kemper MJ, et al. Efficacy and safety of Oxalobacter formigenes to reduce urinary oxalate in primary hyperoxaluria. Nephrol Dial Transplant 2011;26(11):3609-15.
- 97. Lieske JC, Goldfarb DS, De Simone C, Regnier C. Use of a probiotic to decrease enteric hyperoxaluria. Kidney Int 2005;68(3):1244-9.
- Campieri C, Campieri M, Bertuzzi V, Swennen E, Matteuzzi D, Stefoni S, et al. Reduction of oxaluria after an oral course of lactic acid bacteria at high concentration. Kidney Int 2001;60(3):1097-105.
- Hatch M, Cornelius J, Allison M, Sidhu H, Peck A, Freel RW. Oxalobacter sp. reduces urinary oxalate excretion by promoting enteric oxalate secretion. Kidney Int 2006;69(4):691-8.
- 100. Hoppe B, Latta K, von Schnakenburg, Kemper MJ. Primary hyperoxaluria--the German experience. Am J Nephrol 2005;25(3):276-81.

- 101. Harambat J, Fargue S, Acquaviva C, Gagnadoux MF, Janssen F, Liutkus A, et al. Genotype-phenotype correlation in primary hyperoxaluria type 1: the p.Gly170Arg AGXT mutation is associated with a better outcome. Kidney Int 2010;77(5):443-9.
- 102. Monico CG, Rossetti S, Olson JB, Milliner DS. Pyridoxine effect in type I primary hyperoxaluria is associated with the most common mutant allele. Kidney Int 2005;67(5):1704-9.
- 103. Monico CG, Olson JB, Milliner DS. Implications of genotype and enzyme phenotype in pyridoxine response of patients with type I primary hyperoxaluria. Am J Nephrol 2005;25(2):183-8.
- 104. van Woerden CS, Groothoff JW, Wijburg FA, Annink C, Wanders RJ, Waterham HR. Clinical implications of mutation analysis in primary hyperoxaluria type 1. Kidney Int 2004;66(2):746-52.
- 105. Straub M, Gschwend J, Zorn C. Pediatric urolithiasis: the current surgical management. Pediatr Nephrol 2010;25(7):1239-44.
- 106. Kerbl K, Clayman RV. Endourologic treatment of nephrocalcinosis. Urology 2000;56(3):508.
- 107. Illies F, Bonzel KE, Wingen AM, Latta K, Hoyer PF. Clearance and removal of oxalate in children on intensified dialysis for primary hyperoxaluria type 1. Kidney Int 2006;70(9):1642-8.
- 108. Watts RW, Veall N, Purkiss P. Oxalate dynamics and removal rates during haemodialysis and peritoneal dialysis in patients with primary hyperoxaluria and severe renal failure. Clin Sci (Lond) 1984;66(5):591-7.
- 109. Marangella M, Bagnis C, Bruno M, Petrarulo M, Gabella P, Linari F. Determinants of oxalate balance in patients on chronic peritoneal dialysis. Am J Kidney Dis 1993;21(4):419-26.
- 110. Yamauchi T, Quillard M, Takahashi S, Nguyen-Khoa M. Oxalate removal by daily dialysis in a patient with primary hyperoxaluria type 1. Nephrol Dial Transplant 2001;16(12):2407-11.
- 111. Cochat P, Liutkus A, Fargue S, Basmaison O, Ranchin B, Rolland MO. Primary hyperoxaluria type 1: still challenging! Pediatr Nephrol 2006;21(8):1075-81.
- 112. Cibrik DM, Kaplan B, Arndorfer JA, Meier-Kriesche HU. Renal allograft survival in patients with oxalosis. Transplantation 2002;74(5):707-10.
- 113. Bergstralh EJ, Monico CG, Lieske JC, Herges RM, Langman CB, Hoppe B, et al. Transplantation outcomes in primary hyperoxaluria. Am J Transplant 2010;10(11):2493-501.
- 114. Scheinman JI, Najarian JS, Mauer SM. Successful strategies for renal transplantation in primary oxalosis. Kidney Int 1984;25(5):804-11.
- 115. Cochat P, Fargue S, Harambat J. Primary hyperoxaluria type 1: strategy for organ transplantation. Curr Opin Organ Transplant 2010;15(5):590-3.
- 116. Watts RW, Morgan SH, Danpure CJ, Purkiss P, Calne RY, Rolles K, et al. Combined hepatic and renal transplantation in primary hyperoxaluria type I: clinical report of nine cases. Am J Med 1991;90(2):179-88.
- 117. Cibrik DM, Kaplan B, Arndorfer JA, Meier-Kriesche HU. Renal allograft survival in patients with oxalosis. Transplantation 2002;74(5):707-10.
- 118. Harps E, Brinkert F, Ganschow R, Briem-Richter A, van Husen M, Schmidtke S, et al. Immediate postoperative intensive care treatment

of pediatric combined liver-kidney transplantation: outcome and prognostic factors. Transplantation 2011;91(10):1127-31.

- 119. Jamieson NV. A 20-year experience of combined liver/kidney transplantation for primary hyperoxaluria (PH1): the European PH1 transplant registry experience 1984-2004. Am J Nephrol 2005;25(3):282-9.
- 120. Mehrabi A, Fonouni H, Ayoub E, Rahbari NN, Müller SA, Morath Ch, et al. A single center experience of combined liver kidney transplantation. Clin Transplant 2009;23 Suppl 21:102-14.
- 121. Monico CG, Milliner DS. Combined liver-kidney and kidneyalone transplantation in primary hyperoxaluria. Liver Transpl 2001;7(11):954-63.
- 122. Kemper MJ, Nolkemper D, Rogiers X, Timmermann K, Sturm E, Malago M, et al. Preemptive liver transplantation in primary hyperoxaluria type 1: timing and preliminary results. J Nephrol 1998;11 Suppl 1:46-8.
- 123. Cochat P, Faure JL, Divry P, Danpure CJ, Descos B, Wright C, et al. Liver transplantation in primary hyperoxaluria type 1. Lancet 1989;1(8647):1142-3.
- 124. Perera MT, Sharif K, Lloyd C, Foster K, Hulton SA, Mirza DF, et al. Pre-emptive liver transplantation for primary hyperoxaluria (PH-I) arrests long-term renal function deterioration. Nephrol Dial Transplant 2011;26(1):354-9.
- 125. Brinkert F, Ganschow R, Helmke K, Harps E, Fischer L, Nashan B, et al. Transplantation procedures in children with primary hyperoxaluria type 1: outcome and longitudinal growth. Transplantation 2009;87(9):1415-21.
- 126. Cochat P, Groothoff J. Primary hyperoxaluria type 1: practical and ethical issues. Pediatr Nephrol 2013;28(12):2273-81.
- 127. Salido EC, Li XM, Lu Y, Wang X, Santana A, Roy-Chowdhury N, et al. Alanine-glyoxylate aminotransferase-deficient mice, a model for primary hyperoxaluria that responds to adenoviral gene transfer. Proc Natl Acad Sci U S A 2006;103(48):18249-54.
- 128. Salido E, Rodriguez-Pena M, Santana A, Beattie SG, Petry H, Torres A. Phenotypic correction of a mouse model for primary hyperoxaluria with adeno-associated virus gene transfer. Mol Ther 2011;19(5):870-5.
- 129. Powers ET, Morimoto RI, Dillin A, Kelly JW, Balch WE. Biological and chemical approaches to diseases of proteostasis deficiency. Annu Rev Biochem 2009;78:959-91.
- 130. Albert A, Yunta C, Arranz R, Peña A, Salido E, Valpuesta JM, et al. Structure of GroEL in complex with an early folding intermediate of alanine glyoxylate aminotransferase. J Biol Chem 2010;285(9):6371-6.
- 131. Guha C, Yamanouchi K, Jiang J, Wang X, Roy Chowdhury N, Santana A, et al. Feasibility of hepatocyte transplantationbased therapies for primary hyperoxalurias. Am J Nephrol 2005;25(2):161-70.
- 132. Jiang J, Salido EC, Guha C, Wang X, Moitra R, Liu L, et al. Correction of hyperoxaluria by liver repopulation with hepatocytes in a mouse model of primary hyperoxaluria type-1. Transplantation 2008;85(9):1253-60.

Sent to review: 8 Nov. 2013 | Accepted: 20 Jan. 2014